

# Journal of Medical Genetics

## A novel mutation in the GFAP gene expands the phenotype of Alexander Disease

Journal:	<i>Journal of Medical Genetics</i>
Manuscript ID	jmedgenet-2018-105959.R1
Article Type:	Short Report
Date Submitted by the Author:	n/a
Complete List of Authors:	Casasnovas, Carlos; Hospital Universitari de Bellvitge, Neurology; Institut d'Investigacio Biomedica de Bellvitge, Neurometabolic Disease Lab Verdura, Edgard; Institut d'Investigacio Biomedica de Bellvitge, Neurometabolic Disease Lab Vélez, Valentina; Hospital Universitari de Bellvitge, Neurology; Institut d'Investigacio Biomedica de Bellvitge, Neurometabolic Disease Lab Schlüter, Agatha; Institut d'Investigacio Biomedica de Bellvitge, Neurometabolic Disease Lab Pons-Escoda, Albert; Hospital Universitari de Bellvitge, Neuroradiology Homedes, Christian; Hospital Universitari de Bellvitge, Neurology Ruiz, Montserrat; Institut d'Investigacio Biomedica de Bellvitge, Neurometabolic Disease Lab Fourcade, Stéphane; Institut d'Investigacio Biomedica de Bellvitge, Neurometabolic Disease Lab Launay, Nathalie; Institut d'Investigacio Biomedica de Bellvitge, Neurometabolic Disease Lab Pujol, Aurora; Institut d'Investigacio Biomedica de Bellvitge, Neurometabolic Disease Lab
Keywords:	GFAP, Alexander disease, WES, astrocyte hypertrophy
Note: The following files were submitted by the author for peer review, but cannot be converted to PDF. You must view these files (e.g. movies) online.	
Supplementary File – Video. Presence of mild abnormalities in ocular movements (nistagmus) in patient III.5 (paucisintomatic).mp4	

SCHOLARONE™  
Manuscripts

1           **A novel mutation in the *GFAP* gene expands the phenotype of Alexander Disease**

2           Carlos Casasnovas,<sup>1,2,3</sup> Edgard Verdura,<sup>1,3</sup> Valentina Vélez-Santamaria,<sup>1,2</sup> Agatha Schlüter,<sup>1,3</sup>  
3           Albert Pons-Escoda,<sup>4</sup> Christian Homedes,<sup>2</sup> Montserrat Ruiz,<sup>1,3</sup> Stéphane Fourcade,<sup>1,3</sup> Nathalie  
4           Launay,<sup>1,3</sup> Aurora Pujol,<sup>1,3,5</sup>

5           1- Neurometabolic Diseases Laboratory, Bellvitge Biomedical Research Institute (IDIBELL),  
6           L'Hospitalet de Llobregat, Barcelona, Spain

7           2- Neuromuscular Unit, Neurology Department, Hospital Universitari de Bellvitge,  
8           L'Hospitalet de Llobregat, Barcelona, Spain

9           3- Centre for Biomedical Research on Rare Diseases (CIBERER), Instituto de Salud Carlos  
10           III, Spain.

11           4- Neuroradiology Unit, Institut de Diagnòstic per la Imatge-IDI, Hospital Universitari de  
12           Bellvitge, L'Hospitalet de Llobregat, Spain

13           5- Catalan Institution of Research and Advanced Studies (ICREA), Barcelona, Catalonia,  
14           Spain

15           CC and EV contributed equally to this manuscript.

16  
17           Correspondence should be addressed to: Professor Aurora Pujol, Neurometabolic Diseases  
18           Laboratory, IDIBELL, Hospital Duran i Reynals, Gran Via 199, 08908 L'Hospitalet de  
19           Llobregat, Barcelona, Spain. Tel: +34 932607137; Fax: +34 932607414; Email:  
20           apujol@idibell.cat

21           **Manuscript word count (excluding title page, abstract, references, figures and tables):**  
22           1978 words

## ABSTRACT

**Background:** Alexander disease, an autosomal dominant leukodystrophy, is caused by missense mutations in *GFAP*. Although mostly diagnosed in children, associated with severe leukoencephalopathy, milder adult forms also exist.

**Methods:** A family affected by adult-onset spastic paraplegia underwent neurological examination and cerebral MRI. Two patients were sequenced by WES. A candidate variant was functionally tested in an astrocytoma cell line.

**Results:** The novel variant in GFAP N-terminal head domain (p.Gly18Val) cosegregated in multiple relatives (LOD score: 2.7). All patients, even those with the mildest forms, showed characteristic signal changes or atrophy in the brainstem and spinal cord MRIs, and abnormal MRS. *In vitro*, this variant did not cause significant protein aggregation, in contrast to most Alexander disease mutations characterized so far. However, cell area analysis showed larger size, a feature previously described in patients and mouse models.

**Conclusion:** We suggest that this variant causes variable expressivity and an attenuated phenotype of Alexander Disease type II, probably associated with alternative pathogenic mechanisms, i.e. astrocyte enlargement. *GFAP* analysis should be considered in adult-onset neurologic presentations with pyramidal and bulbar symptoms, in particular when characteristic findings, such as the tadpole sign, are present in MRI. WES is a powerful tool to diagnose atypical cases.

**Keywords:** “Alexander disease”, “GFAP”, “WES”, “astrocyte hypertrophy”

**INTRODUCTION**

Missense gain-of-function mutations in *GFAP* are the only known cause of Alexander disease, a rare neurodegenerative disorder pathologically defined by white matter degeneration and the presence of characteristic Rosenthal fibres (intracytoplasmic inclusions in astrocytes).<sup>1, 2</sup> In infantile cases (Alexander Disease type I), patients present developmental delay, macrocephaly, seizures and progressive encephalopathy, leading to death within the first decade. MRI shows leukoencephalopathy without brainstem abnormalities.<sup>3</sup> Later-onset cases (Alexander Disease type II) present wide phenotypic variability, with symptoms such as ataxia, spastic paraparesis, palatal tremor, abnormal ocular movements, and bulbar or pseudobulbar symptoms.<sup>4</sup> Additional neurologic signs such as dysautonomia, urinary disturbances and sleep disorders are often described.<sup>5</sup> Atypical features, including scoliosis, mild cognitive deficit, parkinsonism, seizures, peripheral neuropathy or microcoria, have been reported.<sup>6-8</sup> MRI shows little cerebral white matter involvement and is characterized by atrophy and signal intensity changes in the brainstem.<sup>9</sup>

Although most *GFAP* mutations occur *de novo*, adult-onset Alexander disease has also been described in familial cases with autosomal dominant transmission.<sup>7</sup> In this work, we report a family affected by ocular movement abnormalities and mild signs of pyramidal involvement, in which a rare variant of the *GFAP* gene was found by whole exome sequencing (WES). Based on clinical data and functional studies, we suggest that this variant is less deleterious than the vast majority of Alexander disease mutations, giving rise to an attenuated clinical phenotype.

**RESULTS**

A 46-year-old Caucasian woman (Figure 1, patient II:3) presented with a 2-year history of spasticity and lower limb weakness. Cranial and cervical MRI was initially reported as normal. She denied a history of neurological disease in her family, except for a maternal cousin (patient II:5), who had "gait problems". She also mentioned that her 16-year-old son (patient III:4) had

1  
2  
3 70 frequent falls and mild difficulties in running starting at 9 years old, similar to her cousin's son  
4  
5 71 (patient III:5). After ruling out acquired causes we tested spastic paraparesis genes (SPG3,  
6  
7 72 SPG4, SPG10 and SPG11) and *ABCD1* gene (X-linked adrenomyeloneuropathy), with negative  
8  
9 73 results. Genetic tests for hereditary ataxias were also negative. In a final attempt to elucidate this  
10  
11 74 disease, we included the family in a research protocol and carried out WES on patients II:5 and  
12  
13 75 III:4. WES analysis revealed 5 rare variants shared by both patients. Only one variant  
14  
15 76 cosegregated in all 4 affected relatives (II:3, II:5, III:4 and III:5); an heterozygous missense  
16  
17 77 variant in the *GFAP* gene, p.Gly18Val. Mutations in this gene cause Alexander disease (OMIM  
18  
19 78 #203450), an autosomal dominant leukodystrophy with described adult presentations.<sup>1, 4</sup> This  
20  
21 79 variant was not previously associated with Alexander disease, nor was it present in databases of  
22  
23 80 control individuals (1000 Genomes, ExAC, and gnomAD). Segregation analysis indicated that  
24  
25 81 this variant was also carried by two asymptomatic family members (I:2 and II:2). We therefore  
26  
27 82 decided to clinically re-evaluate all family members and found abnormalities in ocular  
28  
29 83 movements and pyramidal involvement in both two patients. In conclusion, this family showed  
30  
31 84 variable disease expressivity among 4 patients exhibiting clear signs of disease and 2  
32  
33 85 paucisymptomatic individuals who presented alterations in neurological examination but had no  
34  
35 86 complaints nor symptoms (patients I:2 and II:2). The age of clinical onset ranged from 9 to 46  
36  
37 87 years, and age at diagnosis ranged from 16 to 73 years. Clinical findings are summarized in  
38  
39 88 Supplemental Table 1, and Supplemental Video 1 shows movement abnormalities in patient  
40  
41 89 III:5.  
42  
43  
44  
45

46 90 In patients II:3, II:5, III:4 and III:5, symptoms at disease onset included asymmetric proximal  
47  
48 91 lower limb weakness due to pyramidal involvement, which was associated with proximal upper  
49  
50 92 limb weakness in patient II:5. All four subjects had gait difficulties due to spastic paraparesis.  
51  
52 93 Patients II:3 and II:5, aged 49 and 48 years old at first examination, needed unilateral support to  
53  
54 94 walk. Patients II:3 and II:5 referred urinary disturbances; urodynamic study of patient II:3  
55  
56 95 confirmed detrusor overactivity. All patients showed abnormalities in ocular movement, with  
57  
58 96 gaze-evoked nystagmus without ptosis, diplopia or alterations in saccadic pursuit; brisk tendon  
59  
60

97 reflexes/hyperreflexia; extensor plantar responses; and Hoffman sign. Patients II:2, II:3, III:4  
98 and III:5 presented mild scoliosis.

99 An exhaustive MRI re-evaluation of patient II:3 revealed signal changes and medullar atrophy.  
100 Brain and spinal cord MRI study were then extended to patients II:2, II:5, III:4 and III:5. All  
101 patients showed a mild signal change in T2/FLAIR sequences in the brainstem, specifically in  
102 the medulla and cervical spinal cord. This is illustrated by MRI images of patient II:3, in which  
103 signal change is visible in midbrain (Figure 1B), medulla (Figure 1C) and the spinal cord  
104 (Figure 1D). Furthermore, patients II:3, II:5, III:4 and III:5 showed the characteristic “tadpole  
105 sign”: some degree of atrophy of the cerebellum, medulla and spinal cord with a well-preserved  
106 pontine base, markedly characteristic of Alexander disease (illustrated in Figure 1E).<sup>10</sup> The  
107 paucisymptomatic Patient II:2, had no atrophy, nor tadpole sign, but showed signal change in  
108 the medulla and spinal cord (Figure 1F, 1G). MR Spectroscopy was carried out in patients II:2,  
109 II:3, II:5, and III:4, with voxels centered in the area of signal and morphologic abnormality. All  
110 patients showed highly elevated levels of myo-inositol and choline with a decreased total *N*-  
111 acetyl-aspartate in the ponto-medullary junction (Figure 1H, 1I, Supplemental Figure 1), a  
112 feature described in Alexander Disease.<sup>11,12</sup> Radiological findings are summarized in  
113 Supplemental Table 2 and illustrated in Figure 1 and Supplemental Figure 1.

114 This *GFAP* gene variant (chr17:42992802C>A GRCh37; NM\_001131019: c.53G>T;  
115 p.Gly18Val), found in all affected family members, was located in GFAP’s N-terminal head  
116 domain, which plays an important role in self-assembly process.<sup>13</sup> This is the most N-terminal  
117 variant ever described. However, this residue is not strongly conserved in evolution, missense  
118 predictors were not conclusive, and no other pathogenic variants are known in the vicinity.  
119 When considering all genotyped individuals, this variant reached a maximum LOD score of 2.7  
120 (odds of ~500 to 1 supporting linkage of this locus to the disease). By applying the American  
121 College of Medical Genetics (ACMG) criteria for variant interpretation to assess this nucleotide  
122 change<sup>14</sup>, we reached a classification of VUS (Variant of Unknown Significance), and thus  
123 decided to functionally validate this variant using a transfection assay to test the capacity of the

GFAP protein carrying p.Gly18Val to induce protein aggregation in the astrocytoma cell line U251-MG (Supplemental methods).<sup>15, 16</sup> We utilized two GFAP-EGFP control constructs, one containing the wild-type GFAP sequence, and the second incorporating the p.Arg239Cys mutation, a widely used positive control for GFAP protein aggregation. As described elsewhere, transfection of the WT construct showed large inclusions in ~20% of transfected cells<sup>17, 18</sup>, both after 24h or 48h of transfection. Cells transfected with the p.Arg239Cys-mutated construct showed the same large inclusions, but also dot-like clumps or aggregates, as reported<sup>15, 16</sup>, which in some cases were distributed around the cell and in other cases converged and formed large aggregates near the cell nucleus, in particular at 48h after transfection (Figure 2A). In contrast, after transfecting the p.Gly18Val-mutant construct we did not observe aggregates similar to the p.Arg239Cys construct, but rather, cells showed an aspect comparable to WT cells, but with lesser inclusions (Supplemental Figure 2A, 2B). This effect was more clear at shorter transfection times (24h) or lower amounts of construct (1µg) (Figure 2A). Interestingly, in the p.Gly18Val condition we observed abnormally large cell sizes, with long astrocytic processes, a phenotype which was confirmed by quantitative image analysis (Figure 2B).

## DISCUSSION

We present a family affected by a dominantly inherited neurological disease, characterized by mild to moderate late-onset cerebellar and pyramidal signs, showing signal abnormalities or atrophy in the brainstem and spinal cord, in whom we identified a candidate variant in *GFAP* using WES, segregating even in asymptomatic individuals. Clinical re-evaluation of all family members combined with functional validation of the novel variant ultimately led to a definitive diagnosis of familial Alexander disease type II.

Clinically, Alexander disease type II presents with cerebellar ataxia, pyramidal involvement, bulbar symptoms and palatal tremor. It is accompanied by variable MRI findings, although most cases present the “tadpole sign”.<sup>10</sup> In this family, four patients showed clear signs of cerebellar dysfunction, with mild ataxia, alteration of ocular movements and spastic paraparesis with



1  
2  
3 150 hyperreflexia and extensor plantar responses, and two patients were paucisymptomatic,  
4  
5 151 presenting mild alterations in neurological examination, namely, scoliosis, nystagmus, diplopia,  
6  
7 152 hyperreflexia and the Babinski sign. MRI images of all symptomatic patients showed notable  
8  
9 153 atrophy of the spinal cord and medulla, in contrast to what was observed in the less affected  
10  
11 154 patients, who presented mild signal changes in the trunk and less atrophy. We nonetheless wish  
12  
13 155 to emphasize that all patients except one (patient II:2) presented the previously mentioned  
14  
15 156 tadpole sign. Moreover, MRS on patients II.2, II.3, II.5, and III.4 showed a metabolite profile  
16  
17 157 suggesting hypertrophy of astrocytes as previously discussed <sup>11</sup>, consistent with neuroaxonal  
18  
19 158 degeneration.<sup>12</sup> This underscores our *in vitro* findings showing size enlargement of astrocytes.  
20  
21  
22  
23 159 Indeed, no dot-like clumps or protein aggregates were found for the p.Gly18Val GFAP  
24  
25 160 construct in our functional study, in contrast to most other pathogenic variants described in the  
26  
27 161 literature.<sup>7,15</sup> We also detected lesser inclusions than the WT construct, in particular when  
28  
29 162 transfected with lesser amounts of plasmid. However, we detected an increased size in  
30  
31 163 p.Gly18Val-transfected cells when compared to the WT and p.Arg239Cys constructs. Astrocyte  
32  
33 164 hypertrophy is a known consequence of *GFAP* mutations in Alexander disease, as observed in  
34  
35 165 mouse models and patient's necropsies.<sup>19, 20</sup> It is possible that astrocyte hypertrophy has been  
36  
37 166 historically overlooked for other mutations *in vitro* due to the strong specificity of GFAP  
38  
39 167 aggregates. We thus propose considering astrocyte hypertrophy as an additional criterion of  
40  
41 168 pathogenicity in the functional evaluation of unreported variants.  
42  
43  
44  
45 169 Although we did not have access to brain biopsies from these patients, the absence of strong  
46  
47 170 pathological signs in MRI and milder clinical manifestations in this family are compatible with  
48  
49 171 the results of the aggregation assay for p.Gly18Val. This expansion of the clinical spectrum of  
50  
51 172 Alexander disease suggests that other adult-onset neurologic cases with overlapping ataxia and  
52  
53 173 pyramidal involvement may be caused by pathogenic *GFAP* variants. Therefore, screening of  
54  
55 174 this gene would be recommended in presence of those symptoms and abnormal findings in  
56  
57 175 MRI, even when these are subtle. An exhaustive and systematic clinical exploration of family  
58  
59 176 members with milder forms or an absence of overt symptoms is recommended, since it may



lead to the identification of clinically unnoticed cases. This work underscores the usefulness of WES to identify paucisymptomatic or atypical cases, and proposes its implementation as first-tier test for neurogenetic conditions with adult presentations, with the goal of improving disease management and genetic counselling.

## Acknowledgements

We thank CERCA Program/ Generalitat de Catalunya for institutional support. We also thank Juanjo Martínez, Cristina Guilera and Laia Grau for excellent technical assistance and Asociación Española contra las Leucodistrofias (ALE-ELA España).

## Contributors

CC, EV, SF and AP designed and conceptualized the study. CC, EV, VV, AS, APE, CH, MR, and NL analysed and interpreted the data. CC, EV, VV and AP drafted the manuscript. All authors critically revised the manuscript.

## Funding

This study was supported by the Centre for Biomedical Research on Rare Diseases (CIBERER) [ACCI14-759], Hesperia Foundation and the Secretariat for Universities and Research of the Ministry of Business and Knowledge of the Government of Catalonia [2017SGR1206] to AP, and Instituto de Salud Carlos III [PI14/00581] (Co-funded by European Regional Development Fund. ERDF, a way to build Europe) and la Marató de TV3 [345/C/2014] to CC. EV was funded by a grant of Ministerio de Economía, Industria y Competitividad (Juan de la Cierva programme FJCI-2016-28811); SF was funded by Instituto de Salud Carlos III [Miguel Servet programme CPII16/00016] and MR and NL were funded by CIBERER.

## Competing interests

The authors report no disclosures or conflicts of interest relevant to the manuscript.

1  
2  
3  
4  
5  
6  
7  
8  
9  
10  
11  
12  
13  
14  
15  
16  
17  
18  
19  
20  
21  
22  
23  
24  
25  
26  
27  
28  
29  
30  
31  
32  
33  
34  
35  
36  
37  
38  
39  
40  
41  
42  
43  
44  
45  
46  
47  
48  
49  
50  
51  
52  
53  
54  
55  
56  
57  
58  
59  
60

200     **Patient consent**

201     Informed consent was obtained from all participants in this study.

202     **Ethics approval**

203     The research project was approved by the Clinical Research Ethics Committee for Research

204     Ethics Committee of the Bellvitge University Hospital (PR076/14).

205     **Provenance and peer review**

206     Not commissioned; externally peer reviewed.

207     **Data sharing statement**

208     All data are in the submitted paper.

210 **References**

- 211 1. Brenner M, Johnson AB, Boespflug-Tanguy O, *et al.* Mutations in GFAP, encoding  
212 glial fibrillary acidic protein, are associated with Alexander disease. *Nat Genet*  
213 2001;**27**(1):117-20.
- 214 2. Messing A, Brenner M, Feany MB, *et al.* Alexander disease. *J Neurosci*  
215 2012;**32**(15):5017-23.
- 216 3. van der Knaap MS, Naidu S, Breiter SN, *et al.* Alexander disease: diagnosis with MR  
217 imaging. *AJNR Am J Neuroradiol* 2001;**22**(3):541-52.
- 218 4. Pareyson D, Fancellu R, Mariotti C, *et al.* Adult-onset Alexander disease: a series of  
219 eleven unrelated cases with review of the literature. *Brain* 2008;**131**(Pt 9):2321-31.
- 220 5. Balbi P, Salvini S, Fundaro C, *et al.* The clinical spectrum of late-onset Alexander  
221 disease: a systematic literature review. *J Neurol* 2010;**257**(12):1955-62.
- 222 6. Brockmann K, Meins M, Taubert A, *et al.* A novel GFAP mutation and disseminated  
223 white matter lesions: adult Alexander disease? *Eur Neurol* 2003;**50**(2):100-5.
- 224 7. Li R, Johnson AB, Salomons G, *et al.* Glial fibrillary acidic protein mutations in  
225 infantile, juvenile, and adult forms of Alexander disease. *Ann Neurol* 2005;**57**(3):310-  
226 26.
- 227 8. Sreedharan J, Shaw CE, Jarosz J, *et al.* Alexander disease with hypothermia,  
228 microcoria, and psychiatric and endocrine disturbances. *Neurology* 2007;**68**(16):1322-3.
- 229 9. Graff-Radford J, Schwartz K, Gavriloa RH, *et al.* Neuroimaging and clinical features  
230 in type II (late-onset) Alexander disease. *Neurology* 2014;**82**(1):49-56.
- 231 10. Namekawa M, Takiyama Y, Honda J, *et al.* Adult-onset Alexander disease with typical  
232 "tadpole" brainstem atrophy and unusual bilateral basal ganglia involvement: a case  
233 report and review of the literature. *BMC Neurol* 2010;**10**:21.
- 234 11. van der Voorn JP, Pouwels PJ, Salomons GS, *et al.* Unraveling pathology in juvenile  
235 Alexander disease: serial quantitative MR imaging and spectroscopy of white matter.  
236 *Neuroradiology* 2009;**51**(10):669-75.
- 237 12. Brockmann K, Dechent P, Meins M, *et al.* Cerebral proton magnetic resonance  
238 spectroscopy in infantile Alexander disease. *J Neurol* 2003;**250**(3):300-6.
- 239 13. Inagaki M, Nakamura Y, Takeda M, *et al.* Glial fibrillary acidic protein: dynamic  
240 property and regulation by phosphorylation. *Brain Pathol* 1994;**4**(3):239-43.
- 241 14. Richards S, Aziz N, Bale S, *et al.* Standards and guidelines for the interpretation of  
242 sequence variants: a joint consensus recommendation of the American College of  
243 Medical Genetics and Genomics and the Association for Molecular Pathology. *Genet*  
244 *Med* 2015;**17**(5):405-24.
- 245 15. Bachetti T, Caroli F, Bocca P, *et al.* Mild functional effects of a novel GFAP mutant  
246 allele identified in a familial case of adult-onset Alexander disease. *Eur J Hum Genet*  
247 2008;**16**(4):462-70.
- 248 16. Yoshida T, Sasayama H, Nakagawa M. The process of inducing GFAP aggregates in  
249 astrocytoma-derived cells is different between R239C and R416W mutant GFAP. A  
250 time-lapse recording study. *Neurosci Lett* 2009;**458**(1):11-4.
- 251 17. Koyama Y, Goldman JE. Formation of GFAP cytoplasmic inclusions in astrocytes and  
252 their disaggregation by alphaB-crystallin. *Am J Pathol* 1999;**154**(5):1563-72.
- 253 18. Moeton M, Stassen OM, Sluijs JA, *et al.* GFAP isoforms control intermediate filament  
254 network dynamics, cell morphology, and focal adhesions. *Cell Mol Life Sci*  
255 2015;**73**(21):4101-20.
- 256 19. Sosunov A, Olabarria M, Goldman JE. Alexander disease: an astrocytopathy that  
257 produces a leukodystrophy. *Brain Pathol* 2018;**28**(3):388-398.
- 258 20. Sosunov AA, Guilfoyle E, Wu X, *et al.* Phenotypic conversions of "protoplasmic" to  
259 "reactive" astrocytes in Alexander disease. *J Neurosci* 2013;**33**(17):7439-50.

LEGENDS

**Figure 1: Family tree and genotype data for the p.Gly18Val variant and brain and cervical MRI and MRS of patients II:3 and II:2.**

(A) Family tree and genotype data for the p.Gly18Val variant. Square: male; circle: female; diagonal black line: deceased; black-filled symbol: affected individual; white-filled symbol: clinically healthy; question mark: unknown status; syringe symbol: blood sampled individual; asterisk: individual sequenced by Whole Exome Sequencing (WES). p.Gly18Val/+ stands for the presence of the p.Gly18Val variant in the heterozygous state, +/+ stands for the absence of this variant in the studied individual. (B-E): Brain MRI images of patient II:3, symptomatic. (B-C): Axial fluid-attenuated inversion recovery (FLAIR) shows signal change in midbrain (B, arrow) and Subpial enhancement in medulla (C, arrow). (D): Sagittal fluid-attenuated inversion recovery (FLAIR) sequence shows spinal cord signal change and atrophy. (E): T1-weighted sagittal section shows the typical tadpole sign, with mild atrophy of medulla and cervical spinal cord and sparing the pons. (F-G): Brain MRI of patient II:2, paucisymptomatic, who presents with subtle signs of pyramidal and bulbar involvement but no complaints. (F): Sagittal fluid-attenuated inversion recovery (FLAIR) sequence and (G): Sagittal T2-weighted sequence show absence of atrophy of the brainstem, but demonstrates spinal cord signal change. (H-I): Mean spectra of Proton MRS of Patients II:2, II:3, II:5, III:4 in the medulla-cord junction, at short (30ms, Image H) and long (136ms, Image I) TE. Images show high myoinositol (MYO) and choline (CHO) in contrast to low N-acetylaspartate (NAA).

**Figure 2: Absence of aggregates and cell area enlargement in GFAP-EGFP<sup>Gly18Val</sup>-transfected U251-MG cells.**

A) Images showing transfected U251-MG cells. Green: EGFP fluorescence; red: GFAP; yellow: merged images showing colocalization with EGFP and GFAP in transfected cells. Blue indicates DAPI staining. In the second column, magnifications are shown in the lower right corner. B) Representative confocal microscopy images (63x) show U251-MG astrocytoma cells

transfected with vectors expressing GFAP-EGFP<sup>WT</sup>, GFAP-EGFP<sup>Arg239Cys</sup>, or GFAP-EGFP<sup>Gly18Val</sup>. In the p.Gly18Val image, two representative enlarged transfected cells are shown. The cell area of the transfected cells is shown as a box plot. Error bars indicate the standard deviations of two independent experiments. \*\*\*,  $p < 0.001$ . Green: GFAP-EGFP; blue: DAPI; yellow outlining: area considered for cell area measurement.

**Supplemental Material Video 1:** Presence of mild abnormalities in ocular movements (nystagmus) in patient III:5 (paucisymptomatic).

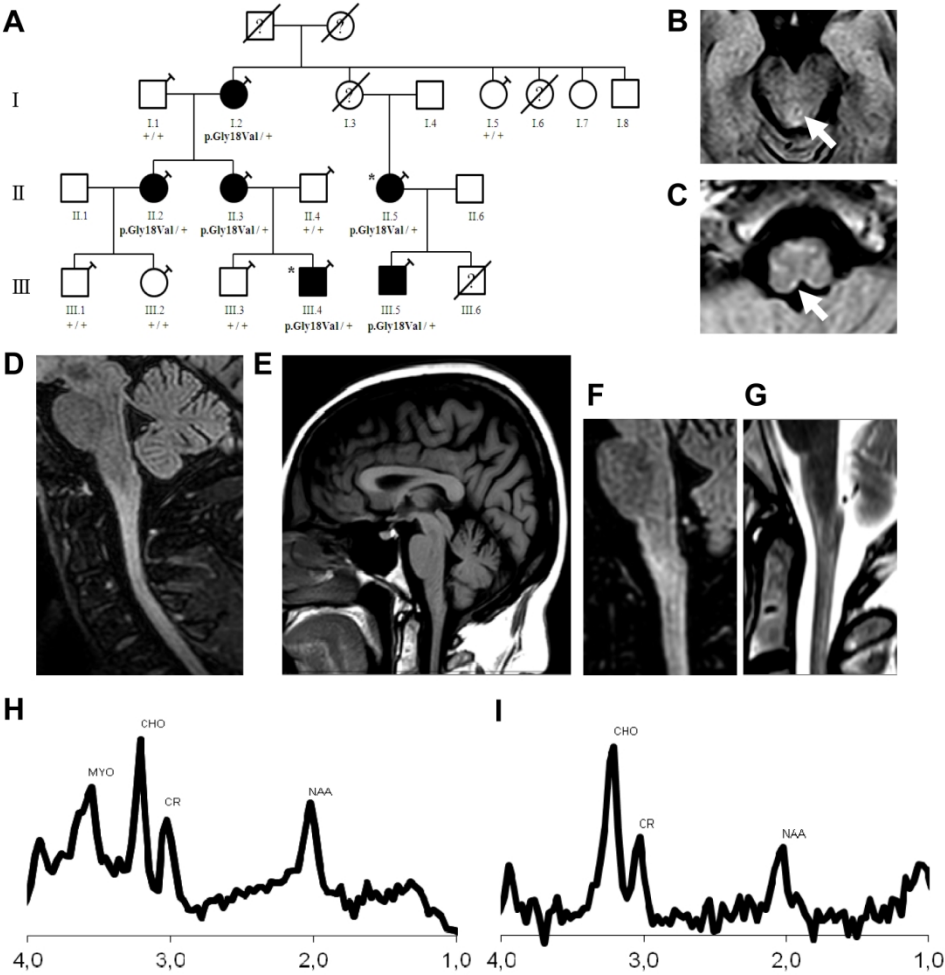

Figure 1: Family tree and genotype data for the p.Gly18Val variant and brain and cervical MRI and MRS of patients II.3 and II.2.

162x162mm (300 x 300 DPI)

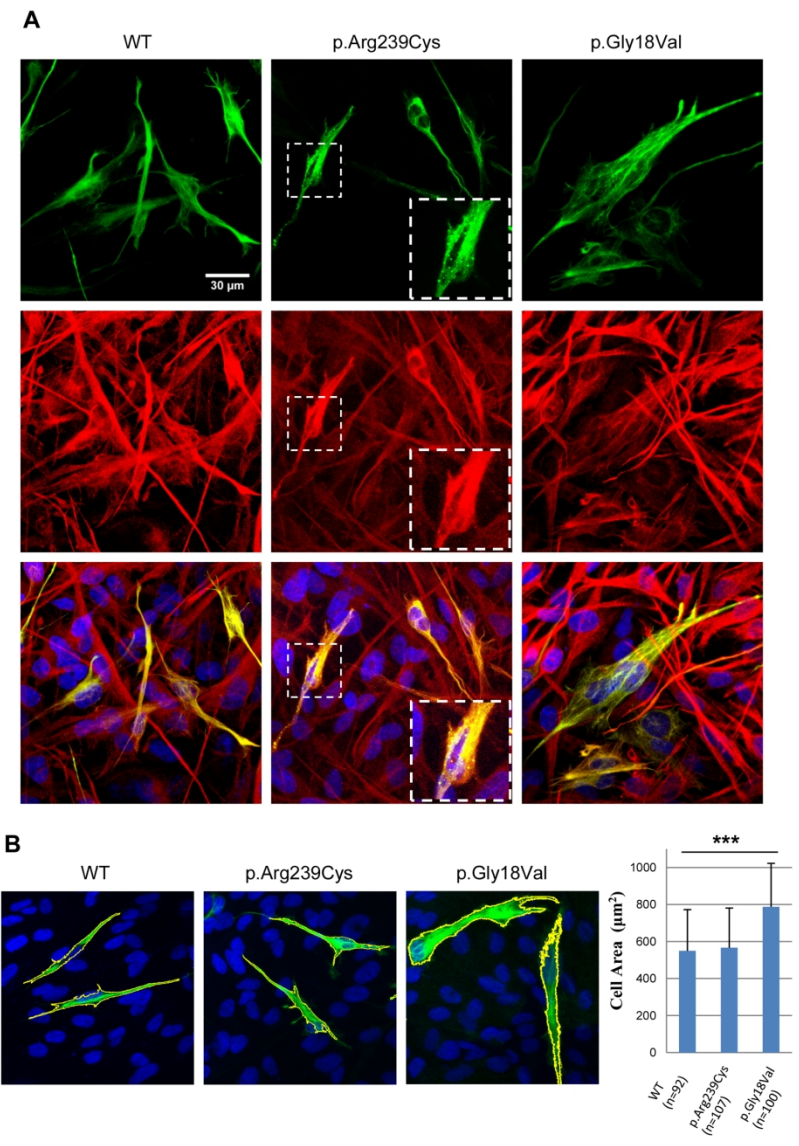

Figure 2: Absence of aggregates and cell area enlargement in GFAP-EGFP<sup>Gly18Val</sup>-transfected U251-MG cells.



**SUPPLEMENTARY METHODS**

**Detailed clinical studies**

Blood cell counts, routine blood biochemical analysis, clotting measurement, thyroid function testing, autoantibody screening, and treponemal serology were performed. Levels of anti-glutamic decarboxylase, anti-human T-lymphotropic virus-I antibodies, anti-human immunodeficiency virus antibodies, ceruloplasmin, copper, very-long-chain fatty acids, vitamin B12 and folic acid were measured. Needle electromyography (abductor digiti minimi, spinalis thoracis and tibialis anterior muscles), surface antidromic sensory (sural and median nerves) and orthodromic motor (median, tibial or peroneal nerves) nerve conduction studies were obtained in all patients with an electromyography machine (Synergy, CareFusion, San Diego, CA 92130, EEUU). Genetic testing of the most strongly affected patients (II:3 and II:5) was performed by Sanger sequencing and MLPA for the most common causes of spastic paraparesis (SPG3, SPG4, SPG10 and SPG11), Sanger sequencing for X-linked adrenomyeloneuropathy (*ABCD1*, together with analysis of very-long-chain fatty acid levels), as well as dynamic expansion analysis in genes associated to spinocerebellar ataxia (1, 2, 3, 6, 7, 8, 10, 14, and 17), DRPLA, and Friedrich's ataxia, with negative outcome.

**Radiological assessment**

In patients II:2, II:3, II:5, III:4 and III:5, a brain and spinal cord MRI scan was performed. Brain MRI protocol included T1 and T2 weighted, fluid attenuated inversion recovery (FLAIR) and diffusion- weighted imaging (DWI) sequences in the sagittal and axial planes. Spinal cord MRI protocol included T1 and T2 weighted and short tau inversion recovery (STIR) sequences in the sagittal and axial planes. All the exams were obtained indistinctly on a 1.5T or 3T scanner. MRI examinations were read by an unblinded neuroradiologist. A systematic evaluation of periventricular signal changes, the periventricular rim of decreased T2 signal and increased T1 signal, brainstem enhancement or signal change, brainstem atrophy, spinal cord atrophy, spinal

cord enhancement and signal change, cerebellar enhancement and signal change, "tadpole atrophy" of the brainstem with relative sparing of pons, ependymal nodularity and thalamic or basal ganglia signal abnormality was performed.

Short and long TE single voxel <sup>1</sup>H MR spectroscopy (PRESS sequence, short TE=30ms, long TE=136ms) was performed for patients II:2, II:3, II:5 and III:2. The voxel was positioned on a three-dimensional FLAIR image centered in the area of signal and morphologic abnormality in the medulla/ cord-medulla junction. These exams were all acquired on a 3T scanner.

### Molecular studies

Blood samples were obtained with informed consent. Genomic DNA was extracted from peripheral blood using standard methods. WES was performed on two patient DNA samples using the SureSelect XT Human All Exon V5 50 Mb kit (Agilent) for DNA capture and sequencing with the HiSeq 2000 Platform (Illumina) at CNAG (Centre Nacional d'Anàlisi Genòmica, Barcelona). We prioritized non-synonymous coding variants that had a frequency lower than 0.001 in the ExAC, 1000 genomes, and gnomAD databases and were present in both patients. Candidate variants were validated and tested for cosegregation in all available family members by Sanger sequencing. The logarithm of odds (LOD) score was calculated with the MERLIN package using the variant genotype as entry data.

Human GFAP full-length cDNA (NM\_002055.4) was amplified by PCR excluding the stop codon using an MGC Human GFAP Sequence-Verified cDNA vector as a template (MHS6278-202757583, Dharmacon™) with primers incorporating EcoRI (forward) and BamHI (reverse) restriction sites. cDNA was cloned into the pEGFP-N3 vector (Clontech) upstream of the EGFP cDNA sequence, generating a GFAP-EGFP fusion cDNA in which EGFP was fused to the C-terminus of GFAP. A recurrent Alexander disease mutation used as a positive control (p.Arg239Cys) and the p.Gly18Val mutation were introduced through site-directed mutagenesis (QuikChange™ kit, Agilent) using the wild-type GFAP-EGFP fusion vector as a template. All constructs were checked by Sanger sequencing.

The U-251 MG human astrocytoma cell line (Sigma-Aldrich) was maintained in DMEM (Gibco, Life Tech.) supplemented with 10% FBS, 100 U/ml penicillin, and 100 µg/mL streptomycin in a cell incubator at 5% CO<sub>2</sub>, 25°C. Cells were seeded into 6-well plates to 90% confluence in 24 h. Transfections were performed using 1 or 4 µg of GFAP-EGFP fusion vector (wild type (WT), p.Arg239Cys or p.Gly18Val) and 3 µl Lipofectamine 2000 per well (Life Tech.) diluted in Opti-MEM I medium (Gibco™-ThermoFisher). After transfection for 3 hours, cells were cultured for 24 or 48 h and then fixed in 4% PFA. For colocalization studies, immunocytochemistry was performed using Polyclonal Rabbit Anti-Glial Fibrillary Acidic Protein Z0334 antibody (1/500, Dako) and Goat Anti-Rabbit IgG Alexa Fluor 555 A-21428 (1/1000, Dako). DAPI was used to stain cell nuclei.

Confocal microscopy images were acquired with a Leica TCS SL laser scanning confocal spectral microscope using a 63x objective. To analyse GFAP networks and aggregates in detail, a 4x zoom was used. Cell area was determined with ImageJ via analysing GFAP-EGFP fluorescence by using the “Analyse particles” tool. A minimum number of 40 cells was analysed per genotype and condition. Statistical significance was evaluated by a one-sided ANOVA test, followed by post hoc Tukey’s test.

**Supplemental Table 1. Clinical Findings**

	<b>I:2</b>	<b>II:2</b>	<b>II:3</b>	<b>II:5</b>	<b>III:4</b>	<b>III:5</b>
Sex	F	F	F	F	M	M
Age of onset	NA	NA	46	17	10	9
Age of diagnosis	73	49	50	40	16	12
Nystagmus	+	+	+	+	+	+
Spasticity	-	-	+	+	+	+
Hyperreflexia	+	+	+	+	+	+
Babinski sign	+	+	+	+	+	+
Hoffman sign	-	+	+	+	+	+
Gait abnormality	+	+	+	+	+	+
Weakness	-	-	+	+	+	+
Bladder dysfunction	-	-	+	+	-	-
Scoliosis	-	+	+	-	+	+
Palatal tremor	-	-	-	-	-	-
Dysarthria / dysphagia	-	-	-	-	-	-
Dysautonomia	-	-	-	-	-	-

F: Female, M: Male. + : Presence of the feature. - : Absence of the feature. NA: Not Available

Supplemental Table 2. Radiological Findings

Case	II:2	II:3	II:5	III:4	III:5
White Matter Changes	No	No	No	No	No
Periventricular Rim (T2 signal decreased/ T1 signal increased)	No	No	No	No	No
Brainstem Pial FLAIR Signal Change	Medulla	Medulla and midbrain (+)	Medulla	Medulla	Medulla
Brainstem Atrophy	No	Medulla Mild Atrophy	Medulla Mild Atrophy	Medulla Mild Atrophy	Medulla
Spinal Cord Signal Change	Cervical	Cervical	Cervical and Dorsal	Cervical	Yes
Spinal Cord Atrophy	No	Cervical and Dorsal	Cervical and Dorsal	Cervical and Dorsal	Cervical and dorsal
Tadpole Atrophy (*)	No	Yes	Yes	Yes	Yes
Enhancement	Mild Medulla	Mild Medulla	No	Mild Medulla	Mild Medulla
Middle Cerebellar Peduncle Involvement	No	No	No	No	No
Cerebellar / dentate findings	Anomaly of venous draining	No	No	No	No
Ependymal Nodularity	No	No	No	No	No
Thalamic / Basal Ganglia abnormality	No	No	No	No	No

\* : Atrophy of medulla and cervical cord with sparing pons

+ : Posterior periaqueductal



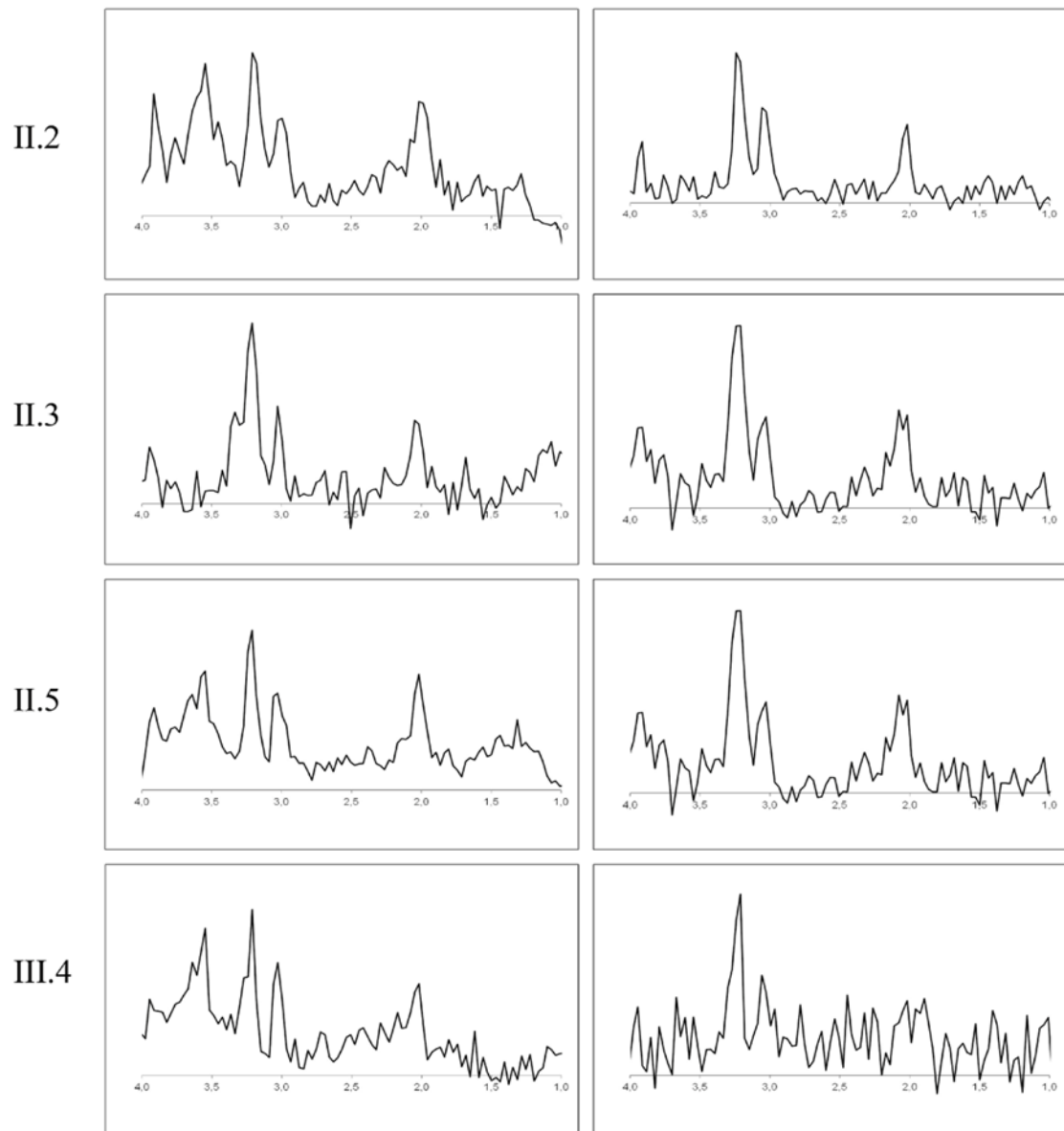

**Supplemental Image 1: Proton MRS of Patients II:2, II:3, II:5, III:4 in the medulla-cord junction.** First column: short TE (30ms). Second column: long TE (136ms).

1  
2  
3  
4  
5  
6  
7  
8  
9  
10  
11  
12  
13  
14  
15  
16  
17  
18  
19  
20  
21  
22  
23  
24  
25  
26  
27  
28  
29  
30  
31  
32  
33  
34  
35  
36  
37  
38  
39  
40  
41  
42  
43  
44  
45  
46  
47  
48  
49  
50  
51  
52  
53  
54  
55  
56  
57  
58  
59  
60



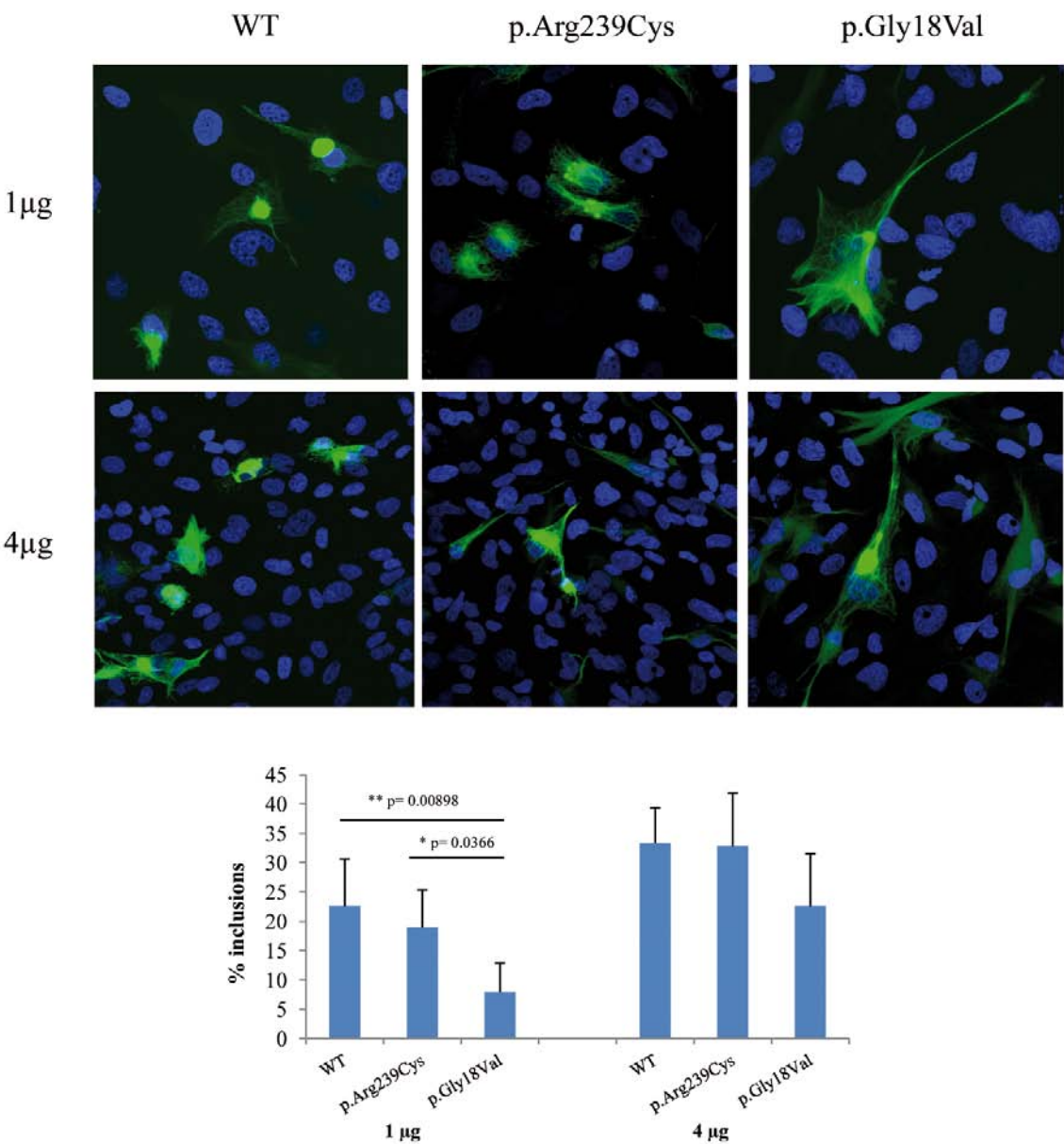

**Supplemental Figure 2: GFAP inclusions or aggregates in U251-MG transfected cells.** In blue: DAPI staining; Green: EGFP fluorescence. Transfection was carried out with 1 or 4 µg of plasmid per well (6-well plate), and pictures were taken 48h after. A) While WT and p.Gly18Val –transfected cells show GFAP-EGFP protein inclusions, p.Arg239Cys-transfected cells (positive control of aggregation) show the presence of little dot-like clumps or aggregates.. B) Quantification of GFAP inclusions in transfected U251-MG cells. Data are expressed as mean ± s.d. One-way ANOVA was performed, followed by post-hoc Tukey’s test.