

Endoscopic ultrasound-guided transvascular needle biopsy of thoracic and abdominal lesions: a multicenter experience



Authors

Albert Garcia-Sumalla¹, Jose C. Subtil², Carlos de la Serna³, Sandra Maisterra¹, Jose Ramon Aparicio⁴, Alejandro Enrique Bojorquez², Rafael Leon Montañes⁵, Enrique Vazquez-Sequeiros⁶, Joan B. Gornals^{1,7}

Institutions

- 1 Endoscopy Unit, Department of Digestive Diseases, Hospital Universitari de Bellvitge, Bellvitge Biomedical Research Institute (IDIBELL), University of Barcelona, Barcelona, Catalonia, Spain
- 2 Endoscopy Unit, Department of Digestive Diseases, Complejo Universitario de Navarra, Pamplona, Spain
- 3 Endoscopy Unit, Department of Digestive Diseases, Hospital Universitario Rio Hortega, Valladolid, Spain
- 4 Endoscopy Unit, Department of Digestive Diseases, Hospital General Universitario de Alicante, Alicante, Spain
- 5 Endoscopy Unit, Department of Digestive Disease, Hospital Universitario Virgen del Rocío, Sevilla, Spain
- 6 Endoscopy Unit, Department of Digestive Diseases, Hospital Universitario Ramon y Cajal, Madrid, Spain
- 7 Health Science Department, Universitat Oberta de Catalunya, Barcelona, Catalonia, Spain

submitted 8.7.2020

accepted after revision 21.9.2020

Bibliography

Endoscopy International Open 2020; 08: E1900–E1908

DOI 10.1055/a-1288-0030

ISSN 2364-3722

© 2020. The Author(s).

This is an open access article published by Thieme under the terms of the Creative Commons Attribution-NonDerivative-NonCommercial License, permitting copying and reproduction so long as the original work is given appropriate credit. Contents may not be used for commercial purposes, or adapted, remixed, transformed or built upon. (<https://creativecommons.org/licenses/by-nc-nd/4.0/>)

Corresponding author

Joan B. Gornals, MD, PhD, Endoscopy Unit, Department of Digestive Diseases, Hospital Universitari de Bellvitge-IDIBELL (Bellvitge Biomedical Research Institute), Feixa Llargas/n, 08907 L'Hospitalet de Llobregat, Barcelona, Catalonia, Spain
 Fax: +34 93 260 76 81
jgornals@bellvitgehospital.cat

Supplementary material is available under <https://doi.org/10.1055/a-1288-0030>

ABSTRACT

Background and study aims Traditionally in the case of a vascular interposition, endoscopic ultrasound-guided fine-needle aspiration (EUS-FNA) has been contraindicated. A transvascular route (TV) is feasible and probably a safe alternative approach in selected patients, but data are scarce. The primary aim of this study was to analyze the diagnostic yield and safety of EUS-TV-FNA in thoracic and abdominal lesions. Secondary aims included evaluation of the clinical impact and technical aspects.

Patients and methods A retrospective multicenter study was conducted with inclusion of all consecutive patients that underwent EUS-TV-FNA from July 2007 to January 2020. Feasibility, cytopathology, procedure details, and safety were evaluated. Univariate analysis was performed to identify variables associated with incidents, cytopathological diagnosis, and clinical impact.

Results Data were collected from a total of 49 cases and 50 EUS-TV-FNAs. The aorta ($n=19$) and portal system ($n=17$) were the most frequently punctured. The most frequent lesions were mediastinal lymph nodes ($n=13$) and pancreatic tumors ($n=11$). The diagnostic yield was 86%, and there were nondiagnostic samples in seven cases. Overall sensitivity, specificity, and accuracy were 88% (95%CI, 0.74–0.96), 100% (95%CI, 0.59–1), and 90% (95%CI, 0.78–0.96), respectively. Only three incidents were detected: two mural hematomas and a self-limited bleeding of gastroduodenal artery. In most patients, there was a significant impact on clinical management (88%). Arterial vessel and ASA-III had a trend with incidents (both, $P<0.08$). Rapid on-site evaluation was found to be an independent predictor for obtaining a conclusive sample (OR 6.2; 95%CI, 1.06–36.73, $P<0.04$).

Conclusions EUS-TV-FNA is feasible, seems to be safe, and can be recommended when no other targets are available, and the information obtained would impact on the clinical plan.



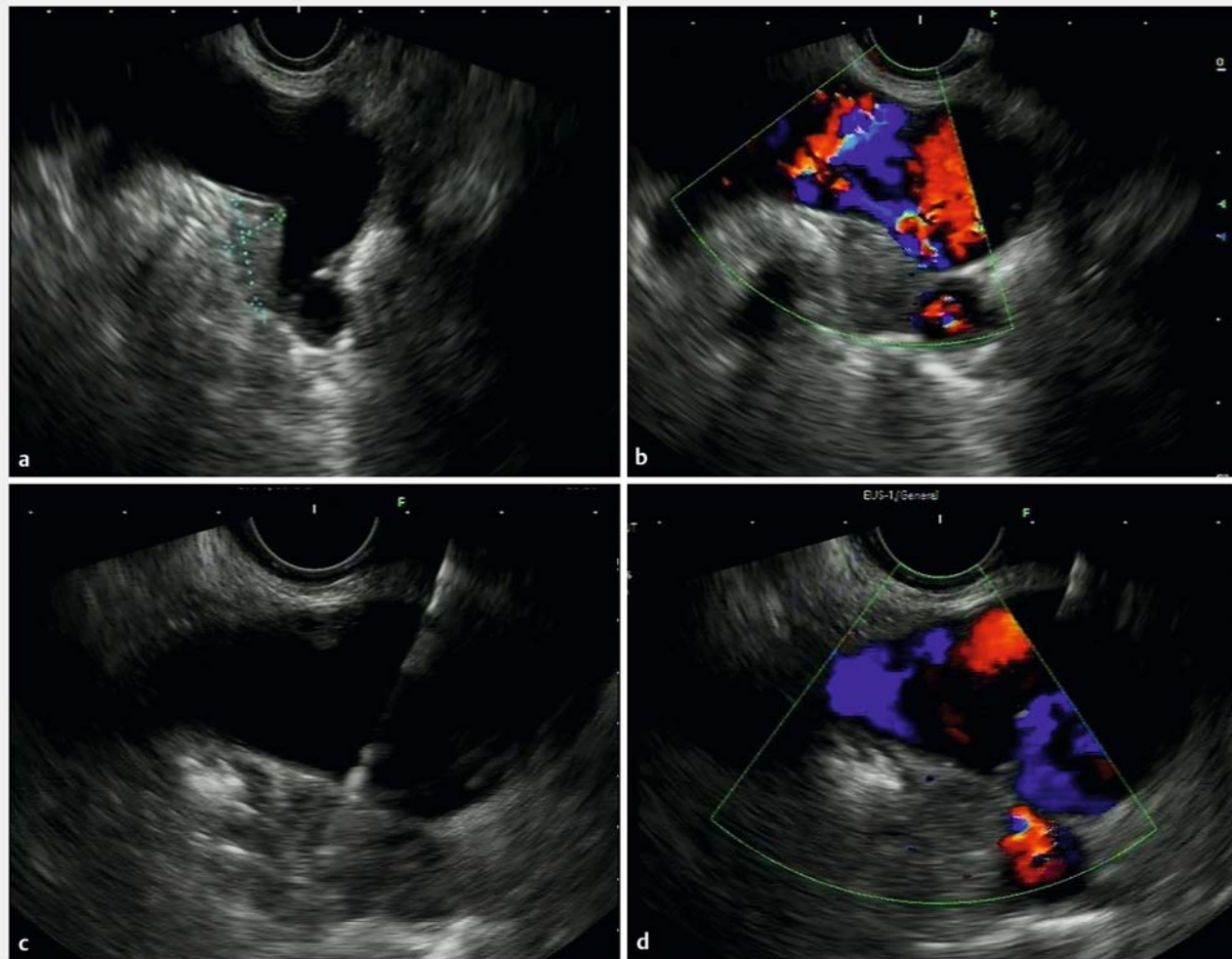

► **Fig. 1** **a, b** A suspicious mediastinal lymph node located behind the left pulmonary artery, close to the aorto-pulmonary window. **c** A 25-G needle crossing the major vessel; the tip of the needle is seen in the target. **d** Doppler flow is detected in the pulmonary artery during the puncture.

Introduction

Sometimes a major vessel is interposed between the target lesion and the echoendoscope. Lesions of this kind are classically considered to be beyond the reach of the endosonographer.

Historically, the transvascular approach has been avoided because of concerns about bleeding, but the previous experience of radiologists has shown that traversing major vascular structures adjacent to the target biopsy site (i.e., aorta, cava, porta) does not increase the risk of adverse events (AEs) and should be considered when the result of the biopsy will affect the clinical strategy of patient care [1–3].

In recent years, a slow proliferation of studies regarding endoscopic ultrasound (EUS) and endobronchial ultrasound bronchoscopy (EBUS-guided transvascular biopsies, especially of intrathoracic lesions, has emerged.

EUS-guided transvascular fine-needle aspiration (EUS-TV-FNA) has been described as a feasible and generally safe alternative approach in selected patients if other proven methods

entail greater potential morbidity and no other target is available. This statement is based on small case series and retrospective studies; to date, little is known about when EUS-TV-FNA can be recommended [4].

The primary aim of this multicenter study was to analyze the diagnostic yield and safety of EUS-TV-FNA in thoracic and abdominal lesions. Secondary aims were to assess the clinical impact and technical aspects of the procedure.

Patients and methods

A retrospective multicenter study was designed, consisting of examination of a nationwide database involving all Spanish hospitals experienced in EUS-TV-FNA. All members of the Spanish Group of Endoscopic Ultrasound were invited by mail to participate (89 endoscopists). Six centers participated. The inclusion period ran from July 2007 to January 2020. Inclusion criteria were all EUS-TV-FNA performed during the inclusion period. Ex-



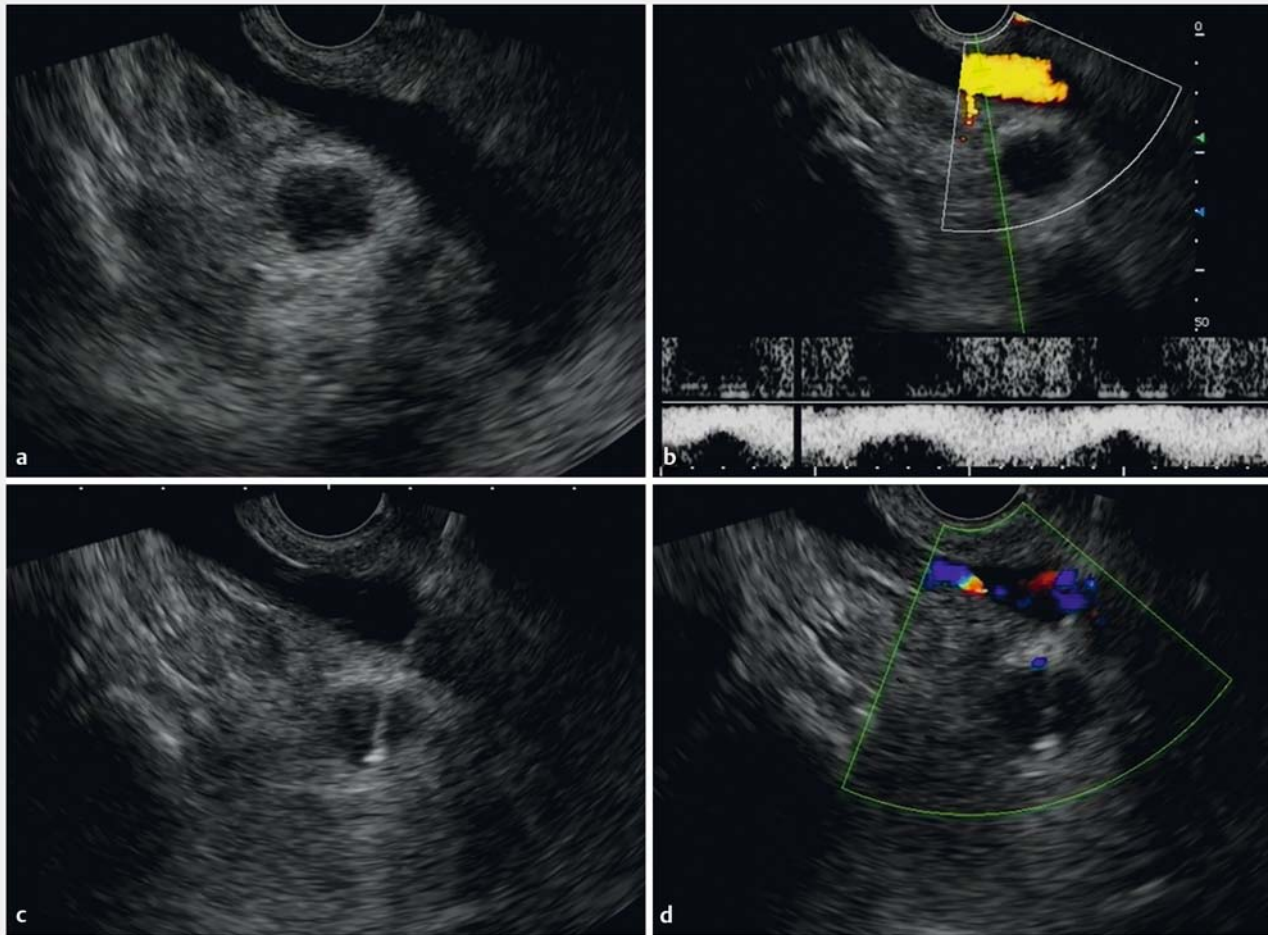

► **Fig. 2** **a** Abdominal lymph node suggestive of lymphoma with the inferior cava vein interposed. **b** Doppler effect in the cava vein. **c, d** A transcaval endoscopic-guided puncture with a 22-G needle is performed.

clusion criteria were coagulopathy, portal hypertension, and lack of follow-up information. The following variables were reviewed: demographic details, clinical data, staging imaging, procedure and technical details, cytological data, medication with potential risk of bleeding, follow-up data, incidents, and AEs. All imaging parameters were reviewed and taken from the original written reports.

Technique

All patients provided written informed consent before the procedure. All EUS-TV-FNA were performed by five experienced endosonographers (JCS, JRA, CDS, EVS, and JBG), each of whom had more than 15 years of experience in interventional EUS. Deep sedation was provided by a non-anesthesiologist or an anesthesiologist, depending on each center's protocol. For patients with antiplatelet or anticoagulant therapy, the recommendations of the international guidelines were followed [5]. Antibiotic prophylaxis was considered depending on each center's protocol.

Based on available imaging information, including the same-day EUS study, transvascular access was regarded as the only

option to diagnose or stage these cases. The transvascular approach was considered only when the pathological information to be obtained would have an impact on the clinical plan, and it was subject to approval by a multidisciplinary committee.

A linear array echoendoscope (GF-UCT140-AL5, GF-UC160P-OL5 or GF-UCT180, Olympus; EG3870UTK, Pentax; or EG-580UT, Fujifilm) was used to identify and puncture the target lesion. Prior to transvascular puncture, technical attempts were made to avoid an intravascular route (e.g., deflecting the tip or changing scope position). In the transaortic cases, a special effort was made to avoid intraluminal aortic plaques. Color Doppler imaging was used to avoid interpositional vessels and to identify major vascular structures. The target was identified, and the needle was advanced, traversing the vessel until the tip was seen inside the lesion, and then the stylet was removed. The suction technique applied, if any (stylet slow-pull vs. standard suction), was applied, and needle type and size were selected at the discretion of the endosonographer (25 or 22G; Echo-Tip Ultra-HD, Cook or Expect Slimline, Boston Scientific). Fanning technique was avoided. The number of passes was deter-

mined by the quantity of material or the presence of the cytopathology team.

Examples of different EUS-guided transvascular approaches are presented in ► Fig. 1 and ► Fig. 2, and Fig. S1).

At the end of the procedure, the needle was retracted, and the para-vascular area was observed for 2 minutes to assess potential immediate procedure-related AEs.

Samples were prepared with rapid on-site evaluation (ROSE) or without, depending on each center's protocol. All patients were monitored in the recovery room of the endoscopy unit for at least 6 hours, and at the discretion of each center were discharged or admitted for 24-hour clinical observation. No routine chest or abdominal imaging was done after the procedure.

AEs were defined and graded according to the ASGE lexicon severity grading system [6].

Statistical analysis

Categorical variables were described by the number of cases, percentages, and missing data. Continuous variables were described by the number of cases, mean and standard deviation, or the median and the interquartile range (IQR). Categorical variables were compared using the chi-squared test. Quantitative variables were compared using the student's *t* test. Univariate analysis was performed to identify variables associated with incidents, cytopathological diagnoses and clinical impact. Multivariate analysis using multiple logistic regression was performed on predictor variables with a $P < 0.05$.

Sensitivity, specificity, diagnostic accuracy, negative predictive value (NPV), and positive predictive value (PPV) were calculated. Positive biopsies were treated as true positive. Cases with non-representative material were considered as false negatives.

Diagnostic performance was considered as total amount of conclusive cytopathology results (malignancy plus benignity) excluding inconclusive results (atypical, suspected, or insufficient samples).

The level of statistical significance was set at < 0.05 . The statistical package used was SPSS version 22.0.

Results

Demographics

A total of 49 cases and 50 EUS-TV-FNA were collected, with a mean age of 64 years (SD 10.6); more than half were men (54%). Demographic and clinical characteristics are shown in ► Table 1.

Intrabdominal lesions were the most common targets ($n = 28$), and the aorta ($n = 19$) and portal system ($n = 17$) the vessels most frequently punctured. Information related to types of vessels, target lesions, and their respective anatomical regions are summarized in ► Table 2.

Interventional procedures

In all 50 procedures, real-time visualization of the needle traversing the vessel and into the target was technically feasible and aspiration was applied in all. Most instances of deep seda-

► Table 1 Clinical and demographic characteristics.

Variables	Data
n = 49 patients/50 procedures	
Age, mean (SD)	64.4 (10.6)
Sex, n (%) male/female	
▪ Men	27 (54), 23 (46.9)
CCI, mean (SD)	5.16 (2.64)
No comorbidities, n (%)	9 (18)
Cardiovascular risk factors, n (%)	32 (64)
Chronic pulmonary disease, n (%)	9 (18)
Cardiovascular diseases, n (%)	12 (24)
Chronic kidney disease, n (%)	4 (8)
Coagulopathy, n (%)	1 (2)
Active neoplasia, n (%)	7 (14)
Antithrombotic drugs, n (%)	
▪ Antiplatelet	12 (24.4)
▪ Oral anticoagulant	0 (0)
ASA classification, n (%)	
▪ I	5 (10)
▪ II	22 (44)
▪ III	23 (46)
▪ IV	0 (0)
Sedative agents, n (%)	
▪ Propofol	39 (78)
▪ Fentanyl + midazolam	11 (22)
Sedation carried out by:	
▪ Non-anesthesiologist	16 (32)
▪ Anesthesiologist	34 (68)
Inpatient treatment, n (%)	
▪ 6 hours observation in recovery room	29 (58)
▪ 24-hour admission to hospital	16 (32)
▪ Breakthrough admission	5 (10.2)
▪ Antibiotic prophylaxis, n (%)	19 (38)

ASA, American Society of Anesthesiologists; CCI, Charlson Comorbidity Index; SD, standard deviation.

tion were controlled by anaesthesiologists (68%), and the majority of patients were discharged after a period of observation of at least 6 hours (58%). All centers except two contributed more than five cases. The median number of cases per center was 8.3 (range 1–18).

Endoscopist suspicion of malignancy, based on the EUS image, was the most common finding (70%), and the most frequent final diagnoses were malignant mediastinal lymph nodes

► **Table 2** Vessels, target lesions, and respective anatomical regions.

Vessels		Target Locations					
		THORAX ¹		ABDOMINAL ²			
		Mediastinum	Lung	Pancreas	Non-pancreatic	Adrenal	Total
▪ Arterial vessel n=29	Aorta	14	3	1 ³			18
	Pulmonary artery	4					4
	Superior mesenteric artery			2			2
	Hepatic artery				1		1
	Splenic artery			2	1		3
	Gastroduodenal artery			1			1
▪ Venous vessel n=20	Porta			9	3		12
	Superior mesenteric vein			1	4		5
	Inferior vena cava				1	1	2
	Azygos	1					1
	Splenic vein			1			1
Total		19	3	17	10	1	50

¹ Thorax lesions included mediastinal masses, lymph nodes, and lung masses.

² Abdominal lesions: pancreatic tumors, non-pancreatic tumors, pancreatic cyst, lymph nodes, and right adrenal lesion.

³ Peripancreatic lymph node

(n=13), pancreatic tumours (n=11) and lung cancer (n=8). Mean (SD) of target diameter and distance to the target were 24 mm (14) and 21.3 mm (SD9.7) respectively. More data related to the EUS findings and final diagnoses are presented in

► Table 3.

Technical aspects of FNA: needle size, 22 and 25G (52% and 48% respectively); aspiration technique, suction-syringe and slow-pull (44% and 58% respectively); median number of passes was two (interquartile range: 1.0 to 8.0). Other technical aspects of EUS-TV-FNA, including pathological and safety results, are summarized in ► **Table 4** and **Table S1**. The diagnostic yield of EUS-TV-FNA was 86%, representing malignant plus benign final results. Non-diagnostic samples were found in seven cases; these included dysplasia (n=2), suspicious but not conclusive matter (n=2), and insufficient matter (n=3).

Intraluminal aorta plaques were found in three cases and changing the position of the scope was undertaken to avoid the plaques.

Diagnostic performance

A positive cytological diagnosis of malignancy was confirmed in 36 cases. Two suspected cytological diagnoses were confirmed as true positive with progression on follow-up imaging. Benign cytological results (n=7) were confirmed by surgical biopsy (n=1) and regression/stability on follow-up imaging procedures. Three insufficient samples were considered as false negative. The number of total false negatives rose to five, including two cases of pancreatic cystic tumors (dysplasia by cytological diagnosis). Only one considered false negative

was confirmed as malignancy despite an insufficient sample with EUS (abdominal mass, diagnosed as lymphoma by percutaneous-guided biopsy in another more accessible point). The rest of false negatives were confirmed due to progression or suspicious behaviour in follow-up imaging tests. The overall sensitivity, specificity, positive and negative predictive value, and accuracy were 88% (95%CI, 74–96), 100% (95%CI, 59–100), 100% (95%CI, 88–100), 58% (95%CI, 38–76) and 90% (95%CI, 78–96) respectively (**Table S2**).

Safety

No AEs occurred, either during procedures or in the post-procedural period. Only three incidents were encountered. Two minor mural hematomas (aorta and pulmonary artery) were detected on EUS images immediately after a transvascular FNA. Self-limited bleeding after the EUS-guided puncture of a gastroduodenal artery was observed in a patient with antiplatelet therapy. None of these patients were symptomatic.

Twelve patients were treated with antiplatelet therapy without any additional cases of bleeding or hematomas. Antibiotic prophylaxis was administered in 38% of patients, and no cases of fever or infection related to the procedure were reported.

Clinical impact

Only in six cases did EUS-TV-FNA not cause a change in the global management of the patients. In most cases (88%), the interventional procedure directly impacted the clinical management of the patient.

► **Table 3** Endoscopic ultrasound findings and diagnosis.

Characteristics	Total, n-50
EUS findings:	
▪ Diameter of the target, mean (SD), mm	24.4 (14.0)
▪ Missing	6 (12.2)
▪ Distance to the transducer, mean (SD), mm	21.2 (9.4)
▪ Missing	10 (20.4)
Echo pattern n (%)	
▪ Homogeneous	20 (40.8)
▪ Heterogeneous	29 (59.2)
Endoscopist suspicion, n (%)	
▪ Benignity	6 (12.2)
▪ Malignancy	34 (69.4)
▪ Undetermined	9 (18.4)
Final diagnosis, n (%):	
▪ Pancreatic adenocarcinoma	13 (26.5)
▪ Metastases (LN and masses)	11 (22.4)
▪ Lung cancer (LN and masses)	8 (16.3)
▪ Mucinous pancreatic cyst	4 (8.2)
▪ Benignity	3 (6.1)
▪ Lymphoma	2 (4.1)
▪ Others ¹	5 (10.2)
▪ Unrepresentative	3 (6.1)

EUS, endoscopic ultrasound; SD, standard deviation; LN, lymph nodes.
¹ Cholangiocarcinoma (1), lung adenocarcinoma (1), serous pancreatic cyst (1), pancreatic pseudocyst (1), neuroendocrine tumour (1), granuloma (1).

Univariate and multivariate analysis

An arterial vessel and ASA III had a significant trend with incidents related to transvascular puncture. No significant factors were found to be related in clinical impact. Univariate analysis of incidents and final diagnoses is summarized in ► **Table 4** and **Table S3**. On multivariate analysis, ROSE (OR6.2; 95%CI, 1.063–36.737, $P < 0.043$) was found to be an independent predictor of obtaining a conclusive sample for a final diagnosis.

Discussion

Since Vincent et al and Wallace et al (2006 and 2007, respectively) published papers on the first transvascular (pulmonary artery and aorta) puncture guided by EBUS and EUS, respectively, only a few case reports and small case series have been published [7,8]. Much of the current literature on EUS-TV-FNA has paid special attention to intrathoracic lesions, and most of the knowledge about this technique comes from the EBUS field [9–12]. Many of the reports related to EUS-guided FNA involve the transaortic approach and focus on the study of lung cancer [4,

► **Table 4** Univariate analysis of potential factors related to cytopathological diagnosis.

Variables	Data	P value ¹
Age, mean (SD)	64.4 (10.6)	0.05
Procedure time, median (IQR)	30 (24–75)	0.08
FNA passes, median (IQR)	2 (1–8)	0.51
Needle size, n (%)		0.04
▪ 25-G	26 (52)	
▪ 22-G	25 (51.0)	
ROSE ² , n (%)		0.02
▪ Yes	33 (66)	
▪ No	17 (34.7)	
FNA technique, n (%)		0.64
▪ Slow-pull (no syringe)	27 (54)	
▪ Suction-syringe	21 (42.9)	
▪ Others	2 (4.1)	
EUS suspicious, n (%)		0.17
▪ Benignity	6 (12.2)	
▪ Malignancy	35 (70)	
▪ Undetermined	9 (18.4)	

FNA, fine needle aspiration; IQR, interquartile range; ROSE, rapid-on site evaluation; SD, standard deviation.
¹ P obtained with student's t-test and chi-squared test. Statistical significance at $P < 0.05$
² Half of centers (n-3) had ROSE available.

8,13–15]. Other vascular interventions have included EUS-guided portal access for diagnostic or therapeutic purposes in sampling for hepatocellular carcinoma and portal embolization [16–19].

To our knowledge, this is the first study of EUS-TV-FNA combining experience with intrathoracic and intrabdominal lesions and traversing different types of vessels with a considerable range of sample sizes. In the present study, a total of 50 transvascular biopsies were taken, guided by EUS, and using 22-G and 25-G needles with an average of two passes. Intrabdominal lesions were more frequent targets than thoracic lesions, with the thoracic aorta and porta the most frequently traversed vessels.

An updated literature review is included (► **Table 5**), and three retrospective case series stand out for comparison to our results [4, 8, 9, 11–16, 20, 21].

Bartheld et al. performed 14 transaortic EUS-FNA in the diagnosis of mediastinal LN and lung tumors, using 25-G needles and a single pass. They reported a diagnostic yield of 71% and two hematomas (14%) at the site of aortic puncture, without clinical consequences [4].

Wang et al. reported 26 transportal system EUS-guided transgastric procedures in diagnosing pancreatic tumours, using a 22-G needle, with an average of four passes, and a sen-

► **Table 5** Transaortic, transcarotid, transportal, and transcaaval endoscopic ultrasound-guided fine-needle aspiration. A literature review.

Author, y	Journal	n	Target (n)	Vessel	Needle (size, model)	Passes median	Diagnostic yield	AE or incidents
Wallace MB 2007	Ann Thor Surg	1	LN	Thor. aorta	22-G Cook	1	1	1 small hematoma
Bartheld MB 2009	Gastrointest Endosc	14	Lung (9) LN (5)	Thor. aorta	22-G Hancke, Medi-Globe	1	71 %	2 small hematomas
Bang JY 2012	Am Surg	1	LN	Thor. aorta	25-G	1	1	Noe
Lococo F 2012	Endoscopy	1	LN	Carotid	25-G EchoTip, Cook	3	1	No
Lococo F 2013	Endoscopy	1	Right adrenal	Cava	22-G EchoTip, Cook	2	1	No
Galasso 2015	Endoscopy	1	LN	Abd. aorta	25-G Echotip, Cook	3	1	No
Lee NK 2015	Gastrointest Endosc	1	LN	Abd. aorta	25-G EchoTip, Cook	2	1	No
Kazakov J 2016	Ann Thor Surg	19	LN	Thor Aorta	22-G	–	73 %	No
Ravaglia C 2019	Eur Clin Respir J	11	LN	Thor aorta	21-G, 22-G Olympus	1	45 %	No
Wang M 2019	Ann Transl Med	26	Pancreas	Porta, SMV	22G, Cook	4	92 %	No
MolinaJ 2020	J Thorac Cardiovasc Surg	65	LN, Lung	Thor aorta	22-G	2	74 %	1 pseudoaneurysm
Present study 2020	–	50	Thorax & abdominal	Multiples	22-G, 25-G Cook, Boston, Olympus	2	86 %	3 hematomas, 1 minor bleeding

Abd, abdominal; LN, lymph node; Thor, thoracic; SMV superior mesenteric vein.

sitivity and accuracy of 91 % and 92 %, respectively, without any AEs. The authors argued that the lower portal pressure compared with aortic pressure could explain why no hematomas were detected [16].

Recently, Molina et al. reported 65 cases of EUS-FNA, plus 35 EBUS cases of transvascular-guided biopsies of intrathoracic lesions, with the aorta the most common vessel traversed. The authors used a 22-G needle, with an average of two passes per target, and obtained an overall sensitivity and accuracy of 71.5 % and 74.5 %, respectively. No immediate AEs were reported, and only one delayed aortic pseudoaneurysm. One possible explanation for this lower diagnostic performance is that the number of passes made in a transvascular approach is less than with standard EUS-FNA, and this might affect sample adequacy [12].

The diagnostic yield of our study was higher than in other studies. This may be because an average of two attempts (range: 1–8) at transvascular FNA was made and ROSE was possible in most cases. Concretely, all transaortic cases, and all transportal cases except one, yielded a final diagnosis. On univariate analysis we found that a 25-G needle and ROSE were sig-

nificantly related to obtaining a final diagnosis, but only ROSE was significant on the multivariate analysis. The fact that our endoscopists had extensive experience in the EUS-guided FNA technique surely contributed to these results.

In terms of safety, to date the reported AE rate in transvascular biopsies taken with EUS or EBUS guidance seems to be low and without fatal events. In the radiological literature, a rate of 0.05 % major AEs related to translumbar aortography is reported, but asymptomatic mural hematomas are not uncommon [1–3]. To our knowledge, three immediate hematomas have been described after transaortic punctures guided by EUS, without the need for interventional therapy. One case of pseudoaneurysm was detected 3 weeks after a transaortic EUS-FNA that was managed conservatively [4, 8, 12].

In our study, no AEs were detected, and three incidents were reported: two hematomas after transaortic EUS-FNA using a 25-G needle (2 passes), and one self-limited bleed after a gastroduodenal puncture using a 22-G needle (2 passes). No interventional procedures were required to manage these incidents. An arterial vessel and ASA III were almost significantly related to incidents, and no other factors were found to be related. Cur-

iously, none of the transaortic cases with more than two passes was associated with incidents or AEs. Given these data, and their congruence with previously reported hematomas with transaortic approaches, we should offer a word of caution, and suggest that FNA should only be performed in the absence of alternative means to obtain a tissue diagnosis for para-aortic lesions.

Therefore, from a technical point of view, it seems reasonable to recommend, whenever possible, the use of 25-G needles and ROSE in these types of interventional procedures, especially in arteries, without limit to a single pass.

However, some questions remain: Does the use of thinner needle (25-G) really reduce the risk of bleeding? And does increasing the number of passes carry a greater risk of tumor seeding? To address these questions and their concerns, prospective studies are needed.

Finally, in addition to broad knowledge of echo-anatomy in the EUS field, a transvascular approach requires skills and expertise in the FNA technique. In our opinion, the degree of challenge depends on the vessel size. Crossing a splenic vessel and crossing the aorta with a needle are not the same. A transaortic or trans-pulmonary artery scenario must be recognized as being of greater complexity. The distance between the lesion and the tip of scope may be greater than 5 cm and predicting needle trajectory requires experience. The procedure should be performed by endoscopists with proven experience and with a favourable balance of benefits/risks.

Limitations

This study has some limitations, mainly owing to its retrospective design. First, variation between centers with a potential population bias cannot be excluded. Second, the variability of target lesions and different anatomical location of the vessels included in this study may have imposed a selection bias on the study population. Third, the lack of a standardized protocol with no specific follow-up implies a lack of information missing on follow-up, associated with a possible failure to catch some AEs.

Conclusions

This interventional technique is feasible and seems to be safe. The balance between diagnostic benefit and safety must be weighed. It is likely that a 25-G needle and ROSE may be recommended, especially in arteries; an endoscopic transvascular approach should be considered when no other locations are possible for taking samples in selected patients.

Competing interest

Drs. Gornals, Aparicio, and Vazquez-Sequeiros are consultants for Boston Scientific.

References

- [1] Lieberman RP, Waldman SD. Celiac plexus neurolysis with the modified transaortic approach. *Radiology* 1990; 175: 274–276
- [2] Gupta S, Ahrar K, Morello F et al. Masses around the pancreatic head: CT-guided coaxial fine-needle aspiration biopsy with a posterior transcaval approach. *Radiology* 2002; 222: 63–69
- [3] Sofocleous CT, Schubert J, Brown KT et al. CT-guided transvenous or transcaval needle biopsy of pancreatic and peripancreatic lesions. *J Vasc Intern radiol* 2004; 15: 1099–1104
- [4] von Bartheld MB, Rabe KF, Annema JT. Transaortic EUS-guided FNA in the diagnosis of lung tumors and lymph nodes. *Gastrointest Endosc* 2009; 69: 345–349
- [5] Veitch AM, Vanbiervliet G, Gershlick AH et al. Endoscopy in patients on antiplatelet or anticoagulant therapy, including direct oral anticoagulants: British Society of Gastroenterology (BSG) and European Society of Gastrointestinal Endoscopy (ESGE) guidelines. *Endoscopy* 2016; 48: 385–402
- [6] Cotton PB, Eisen GM, Aabakken L et al. A lexicon for endoscopic adverse events: report of an ASGE workshop. *Gastrointest Endosc* 2010; 71: 446–454
- [7] Vincent B, Huggins JT, Doelken P et al. Successful real-time endobronchial ultrasound-guided transbronchial needle aspiration of a hilar lung mass obtained by traversing the pulmonary artery. *J Thorac Oncol* 2006; 1: 362–364
- [8] Wallace MB, Woodward TA, Raimondo M et al. Transaortic fine-needle aspiration of centrally located lung cancer under endoscopic ultrasound guidance: The Final Frontier. *Ann Thorac Surg* 2007; 84: 1019–1021
- [9] Kazakov J, Hegde P, Tahiri M et al. Endobronchial and endoscopic ultrasound-guided transvascular biopsy of mediastinal, hilar, and lung lesions. *Ann Thoracic Surg* 2017; 103: 951–955
- [10] Mehta RM, Biraris PR, Pattabhiraman V et al. Defining expanded areas in EBUS sampling: EBUS guided trans- and intra-pulmonary artery needle aspiration, with review of transvascular EBUS. *Clin Respir J* 2018; 12: 1958–1963
- [11] Ravaglia C, Colella S, Tomassetti S et al. Diagnostic yield and safety of EUS-FNA biopsy in sub-aortic and para-aortic lymph node stations with the trans-aortic approach: a case series and literature review. *Eur Clin Respir J*; 2019: Available from (Accessed 2020 March 24): 6: 1552064. <https://www.tandfonline.com/doi/full/10.1080/20018525.2018.1552064?af=R>
- [12] Molina JC, Chaudry F, Menezes V et al. Transvascular Endosonographic-Guided Needle Biopsy of Intrathoracic Lesions. *J Thorac Cardiovasc Surg* 2019: doi:10.1016/j.jtcvs.2019.10.017
- [13] Bang JY, Varadarajulu S. Diagnosis of a metastatic neuroendocrine tumor of the pancreas by transaortic endoscopic ultrasound-guided fine-needle aspiration. *Am Surg* 2012; 78: 183–184
- [14] Galasso D, Rimba M, Attili F et al. Transaortic endoscopic ultrasound-guided fine-needle aspiration of a positron emission tomography-positive abdominal para-aortic lymph node. *Endoscopy* 2015; 47: 536–537
- [15] Lee NK, Park S, Park S et al. EUS-guided trans-aortic fine-needle aspiration for intra-abdominal plasmacytoma in a patient with multiple myeloma. *Gastrointest Endosc* 2015; 81: 1479–1480
- [16] Wang M, Huang S, Pei R et al. Endoscopic ultrasonography guided transgastric trans-portal system fine needle aspiration for diagnosing pancreatic head and uncinate process malignancy. *Ann Transl Med* 2019; 7: 719
- [17] Garg R, Rustagi T. Endoscopic ultrasound-guided portal venous access: diagnostic and therapeutic implications. *J Clin Gastroenterol* 2017; 51: 677–682

- [18] Trikudanathan G, Pannala R. ASGE Technology Committee. et al. EUS-guided portal vein interventions. *Gastrointest Endosc* 2017; 85: 883–888
- [19] Chapman CG, Waxman I. EUS-guided portal vein sampling. *Endosc Ultrasound* 2018; 7: 240–245
- [20] Lococo F, De Vincentis F, Naldini A et al. Transesophageal endoscopic ultrasound-guided transcarotid fine needle aspiration of a positron emission tomography (PET)-positive mediastinal lymph node. *Endoscopy* 2012; 44: 402–403
- [21] Lococo F, Attili F, Meacci E et al. Transcaval endoscopic ultrasound-guided fine needle aspiration of a right adrenal lesion. *Endoscopy* 2013; 45: 201–202