Journal section: Oral Surgery Publication Types: Research

doi:10.4317/medoral.26158

# Early complications and quality of life in patients with immediately loaded implant-supported maxillary partial rehabilitations: A prospective cohort study

# Alba Sánchez-Torres<sup>1</sup>, Marta Moragón-Rodríguez<sup>2</sup>, Alazne Agirre-Vitores<sup>3</sup>, Iñaki Cercadillo-Ibarguren<sup>4</sup>, Rui Figueiredo<sup>5</sup>, Eduard Valmaseda-Castellón<sup>6</sup>

<sup>1</sup> DDS, MS, Master of Oral Surgery and Implantology. Associate Professor of Oral Surgery and Professor of the Master's degree program in Oral Surgery and Implantology, School of Medicine and Health Sciences, University of Barcelona. Researcher at the IDIBELL Institute. Spain

<sup>2</sup> DDS, MS. Master of Oral Surgery and Implantology. School of Medicine and Health Sciences, University of Barcelona. Spain <sup>3</sup> DDS. Student of the Master of Oral Surgery and Implantology degree program, School of Medicine and Health Sciences, University of Barcelona. Spain

<sup>4</sup> DDS, MS, PhD, Master of Oral Surgery and Implantology. Professor of the Master's degree program in Oral Surgery and Implantology, School of Medicine and Health Sciences, University of Barcelona. Researcher at the IDIBELL Institute. Spain

<sup>5</sup> DDS, MS, PhD, Master of Oral Surgery and Implantology. Associate Professor of Oral Surgery and Professor of the Master's degree program in Oral Surgery and Implantology, School of Medicine and Health Sciences, University of Barcelona. Researcher at the IDIBELL Institute. Spain

<sup>6</sup> DDS, MS, PhD, EBOS. Professor of Oral Surgery and Director of the Master's degree program in Oral Surgery and Implantology, School of Medicine and Health Sciences, University of Barcelona. Researcher at the IDIBELL Institute. Spain

# Correspondence:

Facultad de Medicina y Ciencias de la Salud. Universitat de Barcelona C/ Feixa Llarga, s/n; Pavelló Govern, 2ª planta, Despatx 2.9 08907 - L'Hospitalet de Llobregat, Barcelona, Spain ruibarbosa@ub.edu

Received: 25/05/2023 Accepted: 12/06/2023 Sánchez-Torres A, Moragón-Rodríguez M, Agirre-Vitores A, Cercadillo-Ibarguren I, Figueiredo R, Valmaseda-Castellón E. Early complications and quality of life in patients with immediately loaded implant-supported maxillary partial rehabilitations: A prospective cohort study. Med Oral Patol Oral Cir Bucal. 2024 Mar 1;29 (2):e172-9.

Article Number:26158 http://www.medicinaoral.com/
© Medicina Oral S. L. C.I.F. B 96689336 - pISSN 1698-4447 - eISSN: 1698-6946
eMail: medicina@medicinaoral.com
Indexed in:
Science Citation Index Expanded
Journal Citation Reports
Index Medicus, MEDLINE, PubMed
Scopus, Embase and Emcare
Indice Médico Español

#### Abstract

Background: Immediate loading of dental implants is considered an excellent option to reestablish function and aesthetics in a short period of time, thereby reducing the psychological impact of edentulism. The aim of this study was to describe the incidence of complications in immediately loaded implant-supported single or partial maxillary provisional rehabilitations; to assess changes in patient quality of life (QoL); to evaluate patient overall satisfaction; and to determine whether the occurrence of complications affects these outcomes.

Material and Methods: Patients requiring partial rehabilitation with implants in the maxilla were included in a prospective cohort study. In all cases, implant-based restoration with an immediate loading protocol was indicated. A provisional restoration was placed within 72 hours after implant placement. Patient QoL was measured at the first appointment and just before placing the final restoration, using two validated questionnaires. All mechanical and biological complications occurring up until placement of the final restoration were documented. A descriptive and bivariate analysis of the data was performed.

Results: Thirty-five patients with 40 prostheses supported by 60 implants were analyzed. Three implant failures were observed, yielding a 95% survival rate. Five provisional prosthesis fractures and two prosthetic screw loosenings were recorded in four patients. A significant reduction in OHIP-14 score was observed. Likewise, significant differences were found in the results of the QoLFAST-10, with a mean difference in score of 7.3 between the initial and final evaluation.

Conclusions: Patients receiving immediately loaded implant-supported single or partial maxillary provisional rehabilitations seem to have a low risk of developing early mechanical (13.3%) or biological complications (5%). These patients appear to experience significant improvement in QoL and report excellent overall satisfaction with the treatment received - though the occurrence of complications seems to affect these outcomes.

Key words: Immediate loading, dental implants, implant failure, quality of life; mechanical complications.

# Introduction

Functional and aesthetic rehabilitation by means of dental implants has been widely described in the literature since the 1970s (1). The treatment concept, as well as the surgical and prosthetic protocols have evolved over the years, as reflected by different authors (2,3).

The placement of implants in fresh post-extraction sockets is a technically demanding procedure that decreases surgical morbidity and reduces the treatment time (4-7). These immediate post-extraction implants seem to have similar success rates in comparison with implants placed in fully healed alveolar ridges - thereby constituting a predictable treatment option (8,9). Immediate loading is another option that reestablishes function and aesthetics in a short period of time, thereby reducing the psychological impact of edentulism (10). This leads to greater patient satisfaction, as well as to increased acceptance of implant treatment (3,11). Adequate primary stability of the implants is required. In this respect, a minimum insertion torque of 30 Ncm is recommended in placing the provisional prosthetic restoration, since without adequate stability, the osseointegration process might be compromised (10,12). Even though these treatments have shown high success rates (13-15), some complications may occur. Specifically, a number of studies have reported mechanical complications related to the immediately loaded provisional prostheses (16). Such problems seem to be more frequent in patients with risk factors (17). On the other hand, surgical site infections or implant failures (i.e., biological complications) may also be observed (18,19). Nevertheless, the overall outcomes of these treatments seem to be good even in full arch restorations, with reported patient-based success rates of > 80% after a mean follow-up of > 4 years (16). Most studies employ clinical and radiological variables to assess the treatment outcomes. Although these variables are useful and objective, patient perceptions should also be taken into account. In recent years, some reports have assessed the treatment outcomes based on the degree of patient satisfaction from the aesthetic and functional perspectives (20).

To the best of our knowledge, no studies have specifi-

cally assessed early complications (i.e. complications that occur before the placement of the final restoration) in patients with immediately loaded implant-supported partial maxillary rehabilitations, taking patient opinion into account. Thus, the main aim of the present study was to describe the incidence of complications appearing before placement of the final restoration in immediately loaded implant-supported single or partial maxillary rehabilitations. The secondary aims were to assess the changes in patient quality of life; evaluate patient overall satisfaction; and determine whether the occurrence of early complications affects these outcomes.

# **Material and Methods**

# - Study design

An observational prospective cohort study was carried out taking into consideration the recommendations of the STROBE statement (Strengthening the Reporting of Observational studies in Epidemiology) (21). The protocol was approved by the Bioethics Committee of the University of Barcelona (Ref. IRB00003099), and the study abided with the principles of the Declaration of Helsinki. Written informed consent was obtained from all the patients.

- Patient selection

The patients were recruited at the Dental Hospital of the University of Barcelona (Barcelona, Spain) from June 2017 until November 2020.

The inclusion criteria were: patients aged 18-80 years, requiring partial rehabilitation with implants in the maxilla, or with teeth that needed extraction. In all cases, implant restoration with an immediate loading protocol was indicated.

The exclusion criteria were: patients with uncontrolled systemic diseases (ASA score III or higher) that contraindicated surgical procedures or which could alter the healing process; uncontrolled periodontal disease or a plaque and/or bleeding on probing index score > 30%; heavy smokers (> 10 cigarettes/day); patients with severe attrition associated to bruxism; the presence of dehiscences and/or fenestrations during implant placement; patients with less than 8mm of residual ridge height or that needed vertical or horizontal bone augmentation procedures, and patients with relevant dental disease of the adjacent teeth.

- Sample size calculation

The sample size was calculated using the G\* Power version 3.1.9.2 application (Universität Kiel, Germany). The primary outcome variable was the difference in overall Oral Health Impact Profile-14 (OHIP-14) score as recorded before and after treatment. The values reported by Raes *et al.* (22) were taken into consideration. With an alpha value of 0.05 and a beta value of 0.2, a total sample size of 35 patients was established.

- Treatment protocol and surgical technique

The surgical procedures were carried out by residents of the Master's degree program in Oral Surgery and Implantology of the University of Barcelona. Three previously calibrated researchers (AST, MMR, AAV) compiled all the data and performed the follow-up appointments.

After collecting all relevant medical data and performing the clinical examination, panoramic radiographs and cone-beam computed tomography (CBCT) scans were obtained in all the participants. The treatment protocol was explained, placing special emphasis on the surgical procedure and possible complications. When needed, patients underwent periodontal treatment before implant placement.

The patients received 2 g of amoxicillin (or 600 mg of clindamycin in the case of allergy to amoxicillin) one hour before surgery, and local anesthesia was administered in the form of 4% articaine with epinephrine 1:100.000. In the case of immediate implant placement, atraumatic extractions were performed, and the socket walls were probed to confirm the absence of any anatomical defects or dehiscences. A mucoperiosteal flap was raised when needed, and implant drilling was performed following the instructions of the manufacturer. The implants (Ticare Inhex Quattro®, Mozo-Grau, S.A., Valladolid, Spain) were placed slightly subcrestal

using a surgical splint to guarantee proper three-dimensional (3D) positioning. Non-absorbable sutures were employed to close the wound (Supramid 4/0, Aragó®, Barcelona, Spain). A minimum insertion torque of 35 Ncm was required to perform immediate dental impressions with an open-tray technique. A provisional restoration with ovoid pontics and without cantilevers was fitted by a clinician (AST) within 72 hours after implant placement. Fig. 1 shows the main steps of the treatment protocol. Occlusal adjustments were made to avoid strong contacts between the provisional and the opposing dentition. Sutures were generally removed 7 days after the surgical procedure, and the occlusal contacts were checked again. Periapical radiographs were obtained with the impression transfer coping and after placing the provisional crown. A delayed loading protocol was applied to implants with an insertion torque of < 35 Ncm.

The patients were informed about the most common postoperative complications, and were instructed to follow a soft diet during the provisional restoration stage. The final restoration was placed 3-6 months after implant placement. Multiple restorations were splinted

over transepithelial abutments. All structures were made using a CAD-CAM system (Ticare BioCam, Mozo-Grau, S.A., Valladolid, Spain). Patients were followed-up on until placement of the definitive prosthesis. At this appointment, the prostheses were removed to perform professional cleaning, and periapical radiographs were taken.

- Data collection

The following variables were recorded: age, gender, smoking habit, bruxism, history of periodontal disease, immediate or delayed implant placement, and followup time. Mechanical complications (screw or abutment loosening, prosthesis fracture) associated with the provisional prosthesis and early implant failures (i.e., failures occurring before the final restoration was placed) were also recorded.

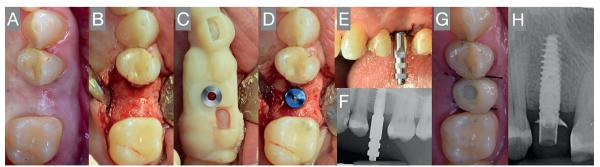

Fig. 1: Main steps of the treatment protocol. A: Preoperative image; B: Flap elevation; C: Placement of the surgical guide; D: Drilling sequence and angulation pin; E: Impression transfer coping placement; F: Radiographic assessment before the impression; G: Provisional crown placement; H: Postoperative radiographic assessment.

To evaluate changes in patient quality of life (QoL) before and after treatment, validated Spanish versions of the Oral Health Impact Profile-14 (OHIP-14) (23) and Quality of life related to function, aesthetics, socialization, and thoughts about health-behavioral habits (QoLFAST-10) (24) questionnaires were completed by all participants at the first appointment and again just before definitive prosthesis placement. Moreover, the participants were asked to answer ("agree" / "neutral" / "disagree") the following four questions about their overall satisfaction with the provided treatment: (a) Your prosthesis allows you to perform your daily oral hygiene correctly; (b) Your expectations were met; (c) You would repeat the treatment; (d) You would recommend the treatment to others.-

# - Statistical analysis

The data were processed using the Stata/IC 15.1 statistical package (StataCorp LLC, Lakeway Drive, USA). A descriptive and bivariate analysis was performed. A subgroup analysis was made to compare the changes in QoL between the patients that received immediate or delayed loading and the patients with or without complications, based on the Student t-test. Statistical significance was considered for p < 0.05.

# Results

A total of 37 patients were enrolled in the study. Two patients were excluded on the basis of the inclusion and exclusion criteria. A total of 35 patients with 40 prostheses supported by 60 implants were thus finally analyzed. Thirty-one implants were placed in premolars, 11 in incisors, 9 in canines and 9 in first molars. All implants had a diameter of 3.75 or 4.25mm and the most common length was 13mm (n=30), followed by 11.5mm (n=16), 10mm (n=8), 15mm (n=4) and 8mm (n=2). Table 1 shows the main clinical features of the included patients. During the provisional period, three implant failures were recorded, yielding a 95% survival rate. Fourteen implants in 5 patients could not be immediately loaded due to a reduced primary stability. Four patients suffered mechanical complications during the follow-up period, as can be seen in Table 2 (5 provisional prosthesis fractures and 2 prosthetic screw loosenings). Fractures were solved by adding composite material at the same appointment.

Overall, the patients significantly improved their quality of life as determined by the OHIP-14 (mean score reduction of 9.1) and QoLFAST-10 (mean score increase of 7.3) (Fig. 2, Table 3).

Variables		Total sample	Immediate loading	Delayed loading
Age (mean±SD)		55.3 ± 12.9 years	54.8 ± 13.5 years	$58.8 \pm 8.1$ years
Gender	Male	13 (37.2%)	10 (33.3%)	3 (60%)
	Female	22 (62.9%)	20 (66.7%)	2 (40%)
Immediate loading	No	14 (23.3%)	-	-
	Yes	46 (76.7%)	-	-
Immediate implant	No	43 (71.7%)	29 (63%)	14 (100%)
	Yes	17 (28.3%)	17 (37%)	0
Smoking	No	32 (91.4%)	28 (93.3%)	4 (80%)
	Yes	3 (8.6%)	2 (6.7%)	1 (20%)
History of peri- odontitis	No	25 (71.4%)	22 (73.3%)	3 (60%)
	Yes	10 (28.6%)	8 (26.7%)	2 (40%)
Bruxism	No	27 (77.1%)	24 (80%)	3 (60%)
	Yes	8 (22.9)	6 (20%)	2 (40%)
Follow-up time (mean±SD)		$8.6 \pm 3.8$ months	$8.9 \pm 3.8$ months	$8.3 \pm 2.8$ months

Table 1: Main clinical features of the study sample. Data are also presented to allow comparison between the different loading protocols (immediate or delayed loading).

SD: standard deviation.

Table 2: Mechanical complications associated to the immediately loaded provisional prosthesis (Note that in 3 patients that received several implants, at least one of the implants was not immediately loaded).

Mechanical complications	Implant (n=46)	Prostheses (n=34)	Patient (n=30)
Prosthesis fracture	5 (10.9%)	3 (8.8%)	3 (10%)
Screw loosening	2 (4.3%)	1 (2.9%)	1 (3.3%)
Abutment loosening	0 (0%)	0 (0%)	0 (0%)
Total	7 (15.2%)	4 (11.8%)	4 (13.3%)

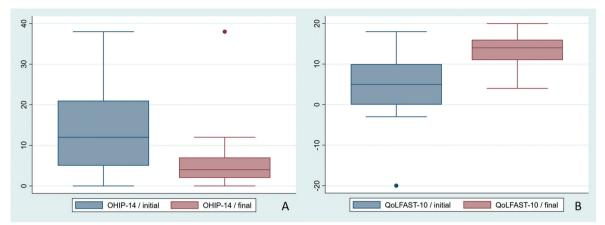

Fig. 2: Box-plot showing the changes in the quality of life (OHIP-14 and QoLFAST scores) before and after treatment.

Questionnaires	Complications	Before treatment	After treatment	Difference before - after treatment	Subgroup analysis ( <i>p</i> )
	Without mechanical	14.9 (10.8)	6 (8.6)	9.0 (11)	
	complications	<i>p</i> = 0.0032*		8.9 (11)	<i>p</i> =0.326
	With mechanical	18.3 (6.8)	3.5 (8.4)	14.8 (7.3)	p = 0.320
	complications	p = 0.027*		14.0 (7.5)	
	Without implant	16.4 (10.6)	6.5 (8.4)	9.9 (11.1)	
	failure	p = 0.002*		9.9 (11.1)	p = 0.899
OHIP-14	With implant failure	10.7 (9.0)	1.7 (2.1)	9.0 (10.6)	p = 0.899
(mean±SD)		<i>p</i> =0.279		9.0 (10.0)	
	Immediate loading	15.6 (10.4)	5.8 (8)	9.8 (10.8)	
		p=0.001*		9.0 (10.0)	p=0.361
	Delayed loading	10 (2.8)	7.5 (4.9)	2.5 (2.1)	p = 0.301
		<i>p</i> =0.344		2.3 (2.1)	
	Total	15.1 (10.0)	6 (7.7)	9.1 (10.5)	
	10121	<i>p</i> =0.000		9.1 (10.3)	-
	Without mechanical complications	5.8 (5.5)	12.9 (3.6)	-7.2 (6.1)	
		<i>p</i> =0.000*		-7.2 (0.1)	p=0.342
	Mechanical	4.5 (7.3)	15.3 (2.5)	-10.8 (8.7)	p=0.342
	complications	p = 0.089		-10.8 (8.7)	
QoLFAST-10	Without implant	5.1 (5.2)	13.0 (3.5)	-7.9 (6.8)	
	failure	<i>p</i> =0.000*		-7.9 (0.0)	<i>p</i> =0.841
	Implant failure	7.0 (9.8)	14.0 (1.7)	-7.0 (8.0)	p=0.841
(mean±SD)		<i>p</i> =0.269		-7.0 (8.0)	
	Immediate loading	5.4 (5.8)	13.2 (3.4)	-7.8 (6.7)	
		p=0.000*		-7.8 (0.7)	<i>p</i> =0.297
	Delayed loading	11 (8.5) 13.5 (12.0)		-2.5 (3.5)	
		p = 0.500			
	Total	5.9 (6) 13.2 (4.2)		-7.3 (6.6)	-
		<i>p</i> =0.000*			

Table 3: Quality of Life (QoL) and patient satisfaction.

OHIP-14: Oral Health Impact Profile-14; QoLFAST-10: Quality of life related to function, aesthetics, socialization, and thoughts about health-behavioral habits; SD: standard deviation; \* significant differences.

Although no significant differences were found between the OHIP-14 and OoLFAST-10 scores of patients with and without mechanical or biological complications, significant improvement of the questionnaires scores was only observed in patients that had no implant failures (Table 3). Furthermore, the patients included in the immediate loading subgroup experienced significant improvement in OoL (as measured by the OHIP-14 and OoLFAST-10), while no significant differences were observed between the preoperative and postoperative questionnaire scores in the delayed loading subgroup (Table 3). All data regarding patient QoL can be observed in Table 3. The patient expectations were fulfilled in 95.6% of the cases, and all the participants felt that their prostheses allowed them to correctly clean the implants. All the included patients claimed that they would repeat and even recommend the treatment to others.

# Discussion

The results of the present study show that patients treated with immediately loaded implant-supported provisional prosthesis have a low incidence of mechanical and biological complications. Furthermore, the patients showed significant improvement of their QoL, except when mechanical or biological complications occurred. De Rouck et al. (25) reported a 97% survival rate during the provisional period of single-tooth implant-supported restorations placed in the esthetic zone. Likewise, in a multicenter clinical study with a similar design that included 60 implants, a 98.3% cumulative survival rate was recorded (26). These values are slightly higher than that obtained in the present study (95%). The differences might be related to clinician experience, since all of our patients were treated by professionals with limited experience (< 3 years) in implant dentistry. Also, the present sample included posterior single-tooth restorations, which might be more susceptible to develop complications. Some minor mechanical complications have been associated to immediately loaded implant-supported provisional prostheses (13,15). In the present study, 5 provisional prosthesis fractures and two prosthetic screw loosenings were recorded in four patients. Although the incidence of these events might be considered relevant (13.3%; Table 2), the clinical impact of such problems was small, since the great majority of them could be resolved in a single appointment and did not lead to major complications. Nonetheless, it is essential to warn patients that mechanical complications, if left untreated, might compromise the entire treatment. In fact, screw loosening or prosthesis fractures originate uncontrolled movements that can impair the osseointegration process. On the other hand, the present sample included patients with bruxism and with provisional prostheses placed in the upper arch, which have been considered to be risk factors for mechanical complications (16).

The use of patient-reported outcome measures (PROMs) to evaluate treatment modalities seems to be very useful, since clinical parameters might not reflect the patient expectations. This issue is especially relevant when comparisons are made between treatment options with similar clinical outcomes. Indeed, if the results reported by Benic et al. (10) are taken into account, there are no significant differences between immediate and conventional implant loading protocols in terms of implant survival rates and marginal bone levels. However, a recent systematic review has pointed out that patient satisfaction seems to be greater when immediate implant placement and immediate loading protocols are employed (27). Likewise, the results of the QoLFAST and OHIP-14 questionnaires obtained in the present study showed that when an immediate loading provisional prosthesis was placed, significant improvements in patient QoL were achieved. Thus, whenever possible, this option should be considered.

As mentioned above, a small proportion of patients experienced implant failures (3 patients) and mechanical complications (4 cases). These incidents seem to have an important impact upon patient QoL. Indeed, only patients that had an uneventful recovery until placement of the final restoration showed significant improvements in QoL (Table 3).

The placement of immediate post-extraction implants in periodontal infected sites is considered a controversial issue and many clinicians are reluctant to perform such treatments. Nevertheless, several authors have concluded that good results can be obtained in such situations, reducing the need to perform several surgical procedures (28,29). In the present sample, almost 30% of the patients had history of periodontitis and this variable was not associated with a higher risk of complications. The outcomes of the present study should be interpreted with caution. Firstly, the sample size (35 patients) might be considered limited, especially considering the number of variables with confounding effects. However, the number of prostheses (40) and implants (60) analyzed was considered sufficient. Secondly, the present results can only be extrapolated to patients needing single of partial restorations in the upper arch - since the sample did not include full-arch prostheses or implants placed in the mandible. Another limitation of this research is related to the short follow-up period (up until placement of the final restoration), since it was focused on analyzing the complications and patient QoL associated to the provisional prosthesis. Therefore, future studies should be carried out to determine whether these clinical results and patient perceptions remain stable over time. Finally, all treatments were performed by residents of a university master degree program with limited clinical experience (< 3 years); these results therefore probably would have improved if expert clinicians were involved.

# Conclusions

Taking into consideration the limitation of this study, immediately loaded implant-supported single or partial maxillary provisional rehabilitations seem to be a predictable treatment option, with a low percentage of patients being affected by early mechanical (13.3%) or biological complications (5%). Furthermore, patients with immediately loaded restorations appear to significantly improve their quality of life and report high overall satisfaction with the treatment received. However, clinicians should be aware that the occurrence of complications during the provisional phase might affect these outcomes.

### References

1. Brånemark PI, Breine U, Adell R, Hansson BO, Lindström J, Ohlsson A. Intra-osseous anchorage of dental prostheses: I. Experimental studies. Scand J Plast Reconstr Surg Hand Surg. 1969;3:81-100.

2. Chung S, McCullagh A, Irinakis T. Immediate loading in the maxillary arch: evidence-based guidelines to improve success rates: a review. J Oral Implantol. 2011;37:610-21.

3. Tealdo T, Bevilacqua M, Menini M, Pera F, Ravera G, Drago C, Pera P. Immediate versus delayed loading of dental implants in edentulous maxillae: a 36-month prospective study. Int J Prosthodont. 2011;24:294-302.

4. Hämmerle CH, Chen ST, Wilson TG Jr. Consensus statements and recommended clinical procedures regarding the placement of implants in extraction sockets. Int J Oral Maxillofac Implants. 2004;19:26-8.

5. Bassir SH, El Kholy K, Chen CY, Lee KH, Intini G. Outcome of early dental implant placement versus other dental implant placement protocols: A systematic review and meta-analysis. J Periodontol. 2019:90:493-506.

Atalay B, Öncü B, Emes Y, Bultan Ö, Aybar B, Yalçn S. Immediate implant placement without bone grafting: A retrospective study of 110 cases with 5 years of follow-up. Implant Dent. 2013;22:360-5.
Koh RU, Rudek I, Wang HL. Immediate implant placement: positives and negatives. Implant Dent. 2010;19:98-108.

 Mello CC, Lemos CAA, Verri FR, Dos Santos DM, Goiato MC, Pellizzer EP. Immediate implant placement into fresh extraction sockets versus delayed implants into healed sockets: A systematic review and meta-analysis. Int J Oral Maxillofac Surg. 2017;46:1162-77.
Esposito M, Grusovin MG, Maghaireh H, Worthington HV. Interventions for replacing missing teeth: different times for loading dental implants. Cochrane Database Syst Rev. 2013;2013:CD003878.
Benic G, Mir-Mari J, Hämmerle C. Loading protocols for singleimplant crowns: A systematic review and meta-analysis. Int J Oral Maxillofac Implants. 2014;29:222-38.

Del Fabbro M, Ceresoli V, Taschieri S, Ceci C, Testori T. Immediate loading of postextraction implants in the esthetic area: systematic review of the literature. Clin Implant Dent Relat Res. 2015;17:52-70.
Mombelli A, van Oosten MAC, Schürch E, Lang NP. The microbiota associated with successful or failing osseointegrated titanium implants. Oral Microbiol Immunol. 1987;2:145-51.

13. Schrott A, Riggi-Heiniger M, Maruo K, Gallucci G. Implant loading protocols for partially edentulous patients with extended edentulous sites—A systematic review and meta-analysis. Int J Oral Maxillofac Implants. 2014;29:239-55.

14. Eini E, Yousefimanesh H, Ashtiani AH, Saki-Malehi A, Olapour A, Rahim F. Comparing success of immediate versus delay loading of implants in fresh sockets: a systematic review and meta-analysis. Oral Maxillofac Surg. 2022;26:185-94.

15. Malchiodi L, Balzani L, Cucchi A, Ghensi P, Nocini PF. Primary and secondary stability of implants in postextraction and healed sites: A randomized controlled clinical trial. Int J Oral Maxillofac Implants. 2016;31:1435-43. 16. Cercadillo-Ibarguren I, Sánchez-Torres A, Figueiredo R, Valmaseda-Castellón E. Early complications of immediate loading in edentulous full-arch restorations: A retrospective analysis of 88 cases. Int J Oral Maxillofac Implants. 2017;32:1116-22.

 Testori T, Galli F, Capelli M, Zuffetti F, Esposito M. Immediate nonocclusal versus early loading of dental implants in partially edentulous patients: 1-year results from a multicenter, randomized controlled clinical trial. Int J Oral Maxillofac Implants. 2007;22:815-22.
Mitsias M, Siormpas K, Pistilli V, Trullenque-Eriksson A, Esposito M. Immediate, early (6 weeks) and delayed loading (3 months) of single, partial and full fixed implant supported prostheses: 1-year post-loading data from a multicentre randomized controlled trial. Eur J Oral Implantol. 2018;11:63-75.

19. Berglundh T, Armitage G, Araujo MG, Avila-Ortiz G, Blanco J, Camargo PM, *et al.* Peri-implant diseases and conditions: Consensus report of workgroup 4 of the 2017 World Workshop on the Classification of Periodontal and Peri-Implant Diseases and Conditions. J Clin Periodontol. 2018;45:S286-S291.

20. De Bruyn H, Raes S, Ostman PO, Cosyn J. Immediate loading in partially and completely edentulous jaws: a review of the literature with clinical guidelines. Periodontol 2000. 2014;66:153-87.

21. von Elm E, Altman DG, Egger M, Pocock SJ, Gøtzsche PC, Vandenbroucke JP. The strengthening the reporting of observational studies in epidemiology (STROBE) statement: Guidelines for reporting observational studies. Int J Surg. 2014;12:1495-9.

22. Raes F, Cooper LF, Tarrida LG, Vandromme H, De Bruyn H. A case-control study assessing oral-health-related quality of life after immediately loaded single implants in healed alveolar ridges or extraction sockets. Clin Oral Implants Res. 2012;23:602-8.

23. León S, Bravo-Cavicchioli D, Correa-Beltrán G, Giacaman RA. Validation of the Spanish version of the Oral Health Impact Profile (OHIP-14Sp) in elderly Chileans. BMC Oral Health. 2014;14:95.

24. Castillo-Oyagüe R, Perea C, Suárez-García MJ, Río JD, Lynch CD, Preciado A. Validation of the "Quality of Life related to function, aesthetics, socialization, and thoughts about health-behavioural habits (QoLFAST-10)" scale for wearers of implant-supported fixed partial dentures. J Dent. 2016;55:82-91.

25. De Rouck T, Collys K, Cosyn J. Immediate single-tooth implants in the anterior maxilla: a 1-year case cohort study on hard and soft tissue response. J Clin Periodontol. 2008;35:649-57.

26. Kolinski ML, Cherry JE, McAllister BS, Parrish KD, Pumphrey DW, Schroering RL. Evaluation of a variable-thread tapered implant in extraction sites with immediate temporization: a 3-year multi-center clinical study. J Periodontol. 2014;85:386-94.

27. Huynh-Ba G, Oates TW, Williams MAH. Immediate loading vs. early/conventional loading of immediately placed implants in partially edentulous patients from the patients' perspective: A systematic review. Clin Oral Implants Res. 2018;29:255-69.

28. Crespi R, Capparè P, Gherlone E. Immediate loading of dental implants placed in periodontally infected and non-infected sites: a 4-year follow-up clinical study. J Periodontol. 2010;81:1140-6.

29. Chrcanovic BR, Martins MD, Wennerberg A. Immediate placement of implants into infected sites: a systematic review. Clin Implant Dent Relat Res. 2015;17:e1-16.

#### Acknowledgements

The authors thank Dr. Tiago Borges and Dr. Bruno Leitão de Almeida for their help in the patient recruitment. The authors would also like to thank Mr. Joe Perkins for English language editing of the manuscript.

### Funding

The present study was partially funded by a research contract between the University of Barcelona and Mozo-Grau, S.A. (Ref.: 017199).

#### **Conflict of interest**

Dr. Alba Sánchez-Torres reports personal fees from Mundipharma Research (Cambridge, United Kingdom) and from Unither Pharmaceuticals (Paris, France), both outside of the submitted work.

Dr. Marta Moragón-Rodriguez and Dr. Alazne Agirre-Vitores report no conflicts of interest.

Dr. Iñaki Cercadillo-Ibarguren reports personal fees and non-financial support from Cowellmedi Co., Ltd. (Busan, Republic of Korea) and personal fees from BioHorizons Ibérica (Madrid, Spain).

Prof. Dr. Rui Figueiredo reports grants, personal fees and non-financial support from Dentaid, S.L. (Cerdanyola del Vallés, Spain), Mozo-Grau, S.A. (Valladolid, Spain), Avinent (Santpedor, Spain) and Inibsa Dental (Lliçà de Vall, Spain), and personal fees from Bio-Horizons Ibérica (Madrid, Spain), Dentsply implants Iberia (Barcelona, Spain), Araguaney Dental (Barcelona, Spain), Laboratorios Silanes (Mexico city, Mexico), and Geistlich Pharma (Wolhusen, Switzerland) outside the submitted work. Dr. Rui Figueiredo has also participated as a principal investigator in a randomized clinical trial sponsored by Mundipharma (Cambridge, UK) and in other clinical trials as a co-investigator for Menarini Richerche (Florence, Italy).

Prof. Dr. Eduard Valmaseda-Castellón reports grants, personal fees and non-financial support from Mozo-Grau, S.A. (Valladolid, Spain), Dentaid, S.L. (Cerdanyola del Vallés, Spain), Inibsa Dental (Lliça de Vall, Spain) and Avinent (Santpedor, Spain), and personal fees from BioHorizons Ibérica (Madrid, Spain), and Dentsply implants Iberia (Barcelona, Spain) outside the submitted work. Dr. Eduard Valmaseda-Castellón has also participated as a principal investigator in a randomized clinical trial sponsored by Geistlich Pharma (Wolhusen, Switzerland) and in another clinical trials as a co-investigator for Mundipharma (Cambridge, UK).

#### Ethics

The study protocol was approved by the Bioethics Committee of the University of Barcelona (Ref. IRB00003099), and the study abided with the principles of the Declaration of Helsinki. Written informed consent was obtained from all the patients.

#### Authors contributions

Alba Sánchez-Torres: Study concept and design, data acquisition, analysis and interpretation, manuscript preparation, approval of the final version of the manuscript.

Marta Moragón-Rodriguez: Data acquisition, manuscript preparation, approval of the final version of the manuscript.

Alazne Agirre-Vitores: Data acquisition, manuscript preparation, approval of the final version of the manuscript.

Iñaki Cercadillo-Ibarguren: Study concept, critical review of the manuscript, approval of the final version of the manuscript.

Rui Figueiredo: Study concept and design, data interpretation and preparation of the manuscript, approval of the final version of the manuscript.

Eduard Valmaseda-Castellón: Study concept and design, data interpretation and critical review of the manuscript, approval of the final version of the manuscript.