

# Reactive perforating collagenosis successfully treated with dupilumab

Dear Editor,

A woman in her 40s with a history of atopic dermatitis in her childhood and no other medical history consulted with a disseminated, pruritic, papulonodular eruption of 7 months of duration. On examination, the patient had multiple papules and nodules with a crateriform appearance, an erythematous border and a large central necrotic crust, affecting the trunk, arms and legs (Figure 1a–c). There was no palmar-plantar nor mucosal involvement.

The histopathological study showed epidermal invagination with signs of ulceration and transepidermal elimination of collagen, accompanied by a marked intraepidermal inflammation with polymorphonuclear leukocytes without eosinophils. In the dermis, there was a mixed inflammatory infiltrate composed of polymorphonuclear and histiocytic cells.

Complete blood count, chemistry profile, and hepatic, renal and thyroid function were normal except for eosinophilia ( $700 \times 10^6/L$ ), elevated non-specific IgE (519 kU/L) and positive antinuclear antibodies (320 URF) without any antigenic specificity.

A diagnosis of reactive perforating collagenosis was made. Treatment with topical corticosteroids and narrowband (NB) UVB, and later psoralen plus ultraviolet A (PUVA), was started with a partial response after 8 months. Subsequently, the patient received different treatments: oral corticosteroids, antihistamines, topical corticosteroids under occlusion and cyclosporine with partial improvement and repeated flares. Three years after diagnosis, subcutaneous dupilumab was prescribed with a loading dose of 600 mg and then 300 mg fortnightly, together with NB-UVB for 6 weeks. After 2 months, there was improvement in pruritus without new lesions. After 12 months, the patient presented a nearly complete response, with only residual hyperpigmentation and marked improvement in her quality of life (Figure 1d–f) which persists after 24 months with dupilumab therapy.

Acquired perforating dermatoses (APD) are a rare group of skin disorders of unknown aetiology characterised by transepidermal elimination of dermal material of which reactive perforating collagenosis is the most common. Although its pathogenesis remains unclear, pruritus and repeated trauma from scratching are regarded as central pathogenic factors.<sup>1</sup>

Treatment for APD can be challenging. The most common treatments are topical and intralesional steroids, oral antihistamines and topical retinoids. Other treatment options include NB-UVB, PUVA, oral retinoids, allopurinol, tetracyclines, dapsone, hydroxychloroquine, methotrexate and apremilast with variable results.<sup>1</sup> Recently, Kawakami et al. published the first clinical practice guide for the treatment of perforating dermatosis<sup>2</sup> where they follow a multimodal approach, focusing on the underlying diseases and pruritus.<sup>1,2</sup> This can include metabolic control of diabetes, dialysis of CKD or treatment of existing neoplasms.<sup>1,2</sup>

Chronic pruritus found in APD mostly depends on a non-histaminergic pathway<sup>3</sup> with interleukin (IL)-4, IL-13 and IL-31 acting as regulators of chronic itch. Dupilumab, a recombinant human monoclonal antibody directed against the IL-4 receptor- $\alpha$  subunit of IL-4 and IL-13 receptors, has demonstrated antipruritic properties in atopic dermatitis and PN.<sup>3</sup> Additionally, previous studies have shown that dupilumab effectiveness in PN is independent of a past medical history of atopy.<sup>4</sup> Ying et al recently reported two patients with a perforating collagenosis and elderly atopic dermatitis who presented a complete response after 3 months with dupilumab.<sup>5</sup>

Treatment of APD is directed towards aetiological factors and pruritus control, with usually poor response to most therapies. Given the role of IL-4 and IL-13 in chronic pruritus, dupilumab could represent a potential treatment for patients with APD. Future research should be directed towards targeted therapies such as anti-IL 4, 13 and 31 or JAK inhibitors in APD.

This study has not been previously presented.

This is an open access article under the terms of the [Creative Commons Attribution](#) License, which permits use, distribution and reproduction in any medium, provided the original work is properly cited.

© 2022 The Authors. Australasian Journal of Dermatology published by John Wiley & Sons Australia, Ltd on behalf of Australasian College of Dermatologists.



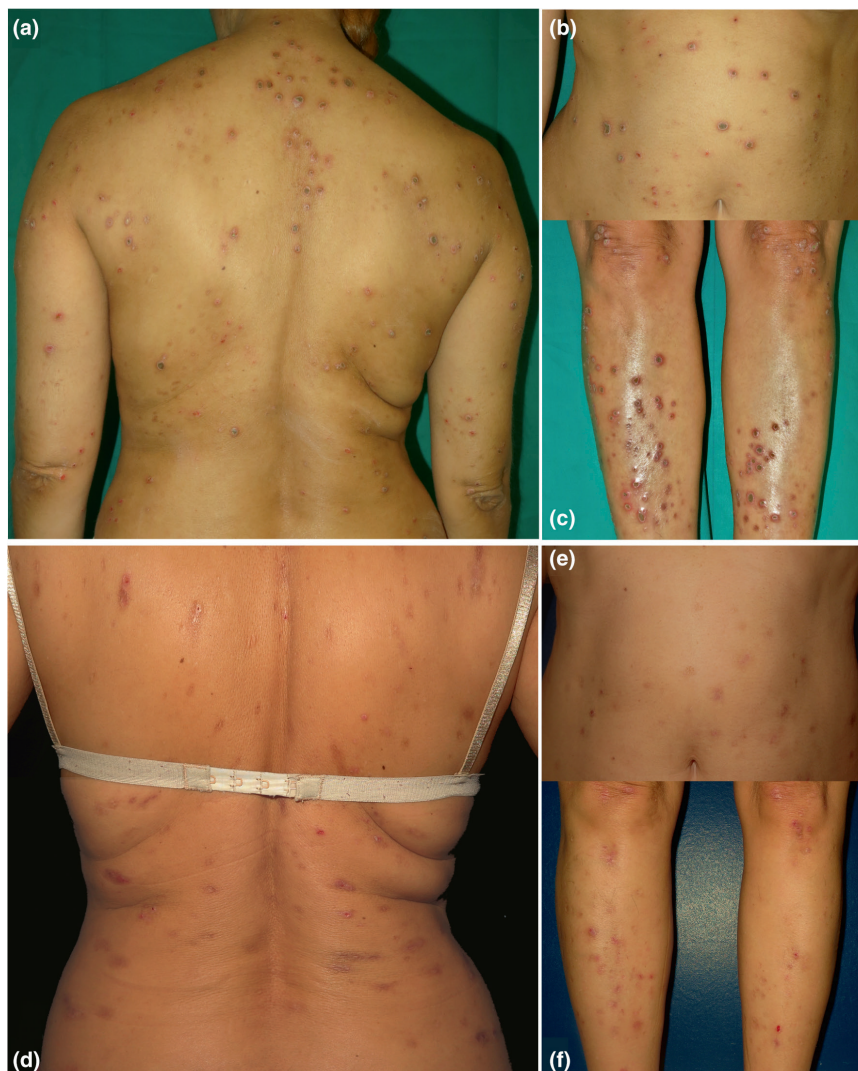

**FIGURE 1** Acquired perforating dermatosis. Baseline and after dupilumab treatment. a-c. Multiple umbilicated papules and nodules with a central keratotic crust and erythematous margins, affecting the trunk, arms and legs. d-f. Residual hyperpigmented lesions, atrophic scars and isolated superficial erosions, without active nodular lesions

### FUNDING INFORMATION

The authors involved have reported no relevant financial relationships with commercial interest(s).

### CONFLICT OF INTEREST

Dr. Riquelme has received honoraria as a consultant for Lilly and has received speaker fees from Sanofi, both outside the submitted work. Dr. Mascaró has received speaker fees from Academia Española de Dermatología, Bocentium Consulting, Clover Soluciones Globales de Marketing, Ferrer Internacional, Fundació Clínic per la Recerca Biomèdica, LEO Pharma Spain, Loki & Dimas, Luzan 5 Health Consulting, and M.S.D. de España S.A, S&H Medical Science Service, and Sanofi-Aventis all outside the submitted work.

### INFORMED CONSENT

The patients in this manuscript have given written informed consent to the publication of their case details.

Javier Gil-Lianes MD 

Constanza Riquelme-Mc Loughlin MD

Jose Manuel Mascaró Jr. MD

*Dermatology Department, Hospital Clinic de Barcelona, Universitat de Barcelona, Barcelona, Spain*

### Correspondence

José M. Mascaró Jr., Department of Dermatology, Calle Villarroel, 170, 08036 Barcelona, Spain.

Email: [jmmascaro\\_galy@ub.edu](mailto:jmmascaro_galy@ub.edu)

## ORCID

Javier Gil-Lianes  <https://orcid.org/0000-0001-7235-528X>

## REFERENCES

1. Wagner G, Sachse MM. Acquired reactive perforating dermatosis. *J Dtsch Dermatol Ges J Ger Soc Dermatol JDDG*. 2013;11(723–9):723–30. <https://doi.org/10.1111/ddg.12131>
2. Kawakami T, Akiyama M, Ishida-Yamamoto A, Nakano H, Mitoma C, Yoneda K, et al. Clinical practice guide for the treatment of perforating dermatosis. *J Dermatol*. 2020;47:1374–82. <https://doi.org/10.1111/1346-8138.15647>
3. Husein-ElAhmed H, Steinhoff M. Dupilumab in prurigo nodularis: a systematic review of current evidence and analysis of predictive factors to response. *J Dermatol Treat*. 2020;1–7. [Online ahead of print]. <https://doi.org/10.1080/09546634.2020.1853024>
4. Holm JG, Agner T, Sand C, Thomsen SF. Dupilumab for prurigo nodularis: case series and review of the literature. *Dermatol Ther*. 2020;33:e13222. <https://doi.org/10.1111/dth.13222>
5. Ying Y, Shuang C, Zhen-Ying Z. Dupilumab may be an alternative option in the treatment of acquired reactive perforating collagenosis combined with AD. *Immun Inflamm Dis*. 2021;10:e574. <https://doi.org/10.1002/iid3.574>

Received: 6 February 2022 | Revised: 1 April 2022 | Accepted: 10 May 2022

DOI: 10.1111/ajd.13875

## Treatment of granuloma annulare with tofacitinib

Dear Editor,

Granuloma annulare (GA) is a granulomatous, idiopathic, inflammatory skin disorder characterized by

the formation of papules and plaques with annular and acral distribution.<sup>1</sup> GA is often limited and self-resolving, but in some cases, it can be generalized and refractory to



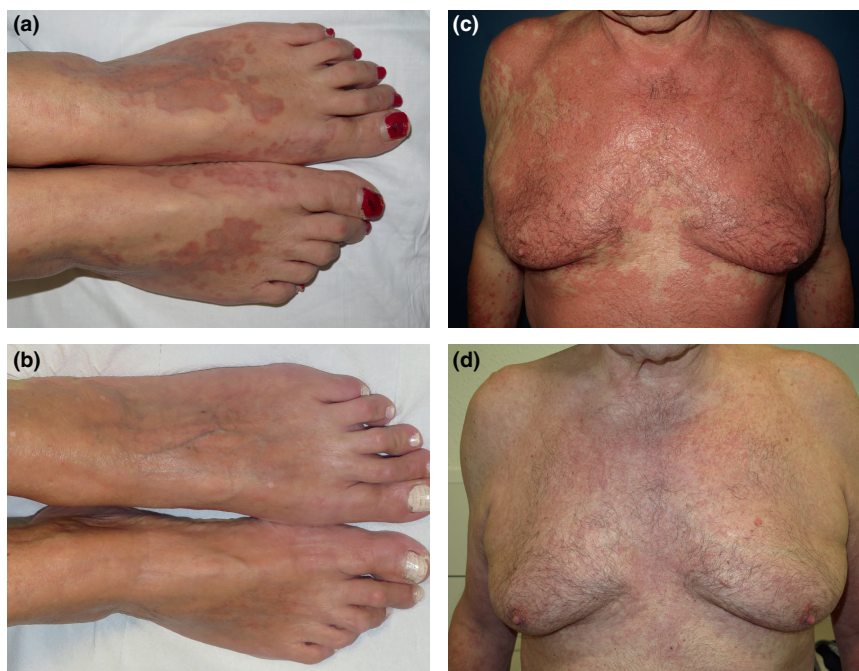

**FIGURE 1** Generalized granuloma annulare. Baseline and after tofacitinib treatment. (a) and (b) (patient 12). Granuloma annulare lesions on the dorsal aspect of both feet before and 8 months after initiating treatment. (c) and (d) (patient 13). Granuloma annulare lesions on anterior chest before and 6 months after initiating treatment

This is an open access article under the terms of the [Creative Commons Attribution](https://creativecommons.org/licenses/by/4.0/) License, which permits use, distribution and reproduction in any medium, provided the original work is properly cited.

© 2022 The Authors. *Australasian Journal of Dermatology* published by John Wiley & Sons Australia, Ltd on behalf of Australasian College of Dermatologists.