

Muscle Biopsy Findings in Valosin-Containing Protein Multisystem Proteinopathy

Marianela Schiava,¹ Yolande Parkhurst,² Matthew Henderson,² Tuomo Polvikoski,¹ Manouela V. Valtcheva,³ Ichizo Nishino,⁴ Michio Inoue,⁴ Yukako Nishimori,⁴ Yoshihiko Saito,⁴ Tanya Stojkovic,⁵ Rocio N. Villar-Quiles,⁵ Norma Beatriz Romero,⁵ Teresinha Evangelista,⁵ Edoardo Malfatti,⁶ Sarah Souvannanorath,⁶ Elena Pegoraro,⁷ Pietro Riguzzi,⁷ Mauro Monforte,⁸ Sara Bortolani,⁸ Eleonora Torchia,⁸ Mario Sabatelli,⁸ Giorgio Tasca,¹ Volker Straub,¹ Chiara Marini-Bettolo,¹ Michela Guglieri,¹ Hakan Cetin,⁹ Ellen Gelpi,⁹ Sigrid Klotz,⁹ Jan L. De Bleecker,¹⁰ Alicia Alonso-Jimenez,¹¹ Jonathan Baets,¹¹ Willem De Ridder,¹¹ Peter De Jonghe,¹¹ Kristl G. Claeys,^{12,13} Dietmar Rudolf Thal,¹⁴ Jorge A. Bevilacqua,¹⁵ Sushan Luo,^{16,17} Wenhua Zhu,^{16,17} Jie Lin,^{16,17} George Papadimas,¹⁸ Constantinos Papadopoulos,¹⁸ Eleni Zamba-Papanicolaou,¹⁸ Sophia Xirou,¹⁸ Endre Pal,¹⁹ Carmelo Rodolico,²⁰ Anna Kostera-Pruszczyk,²¹ Biruta Kierdaszuk,²¹ Anna Kaminska,²¹ Nuria Muelas,²² Juan Jesus Vilchez,²² Cristina Domínguez-González,^{23,24} Aurelio Hernandez-Lain,²⁵ Jorge Alonso-Perez,²⁶ Velina Nedkova-Hristova,²⁷ Carlos Aledo,²⁵ Anders Oldfors,²⁸ Umesh A. Badrising,²⁹ Hani Kushlaf,³⁰ Thomas E. Lloyd,³¹ Chiseko Ikenaga,³¹ Lindsay N. Alfano,³² Colin C. Quinn,³³ David Walk,³⁴ Matthias Vorgerd,³⁵ Conrad Wehl,³ Montse Olivé,³⁶ and Jordi Diaz-Manera¹, for the VCP International Study Group

Correspondence

Prof. Diaz-Manera
jordi.diaz-manera@newcastle.ac.uk

Neurol Genet 2025;11:e200265. doi:10.1212/NXG.000000000200265

Abstract

Background and Objectives

Valosin Containing Protein-associated multisystem proteinopathy (VCP-MSP) is a progressive, autosomal dominant disorder caused by pathogenic variants in the VCP gene, resulting in a heterogeneous clinical presentation. Muscle biopsy findings are characteristic but not pathognomonic. This study aimed to comprehensively analyse VCP-related myopathology and explore correlations with clinical phenotypes, genetic variants, and disease progression.

Methods

Muscle biopsy images and data were collected retrospectively from adults (≥ 18 years) with pathogenic or likely pathogenic VCP variants enrolled in the VCP Multicentre International Study. Biopsy data were standardized using the “Common Data Elements for Muscle Biopsy Reporting.” Variations in biopsy findings were analysed by biopsy site, time from disease onset, the four most common VCP variants, and clinical phenotypes.

RELATED ARTICLE

Editorial

Valosin Containing Protein Multisystem Proteinopathy and Myopathology
Page e200290

MORE ONLINE

Supplementary Material

¹The John Walton Muscular Dystrophy Research Centre, Newcastle University and Newcastle Hospitals NHS Foundation Trusts, Newcastle, United Kingdom; ²NHS England HSS for Rare Neuromuscular Diseases, Muscle Immunology Unit, Newcastle upon Tyne, United Kingdom; ³Department of Neurology, Washington University School of Medicine, St. Louis, MO; ⁴Department of Neuromuscular Research, National Center of Neurology and Psychiatry (NCNP), Tokyo, Japan; ⁵APHP, Centre de référence des maladies neuromusculaires, Institut de Myologie, Sorbonne Université, APHP, Hôpital Pitié-Salpêtrière, Paris, France; ⁶APHP, Neuromuscular Reference Center Nord-Est-Ile-de-France, Henri Mondor Hospital, Université Paris Est, U955, INSERM, Créteil, IMRB, Paris, France; ⁷Department of Neurosciences, University of Padova, Padova, Italy; ⁸Dipartimento di Neuroscienze, Organi di Senso e Torace, UOC di Neurologia, Fondazione Policlinico Universitario Agostino Gemelli IRCCS, Rome, Italy; ⁹Department of Neurology, Medical University of Vienna, Austria; ¹⁰Department of Neurology and Neuromuscular Reference Center, Ghent University Hospital, Ghent, Belgium; ¹¹Department of Neurology, Neuromuscular Reference Centre, Antwerp University Hospital, Universiteit Antwerpen, Instituut Born Bunge, Antwerpen, Belgium; ¹²Department of Neurology, University Hospitals Leuven, Leuven, Belgium; ¹³KU Leuven Laboratory for Muscle Diseases and Neuropathies, Leuven, Belgium; ¹⁴Experimental Neurology, Laboratory for Neuropathology, Leuven Brain Institute, Leuven, Belgium; ¹⁵Department of Neurology and Neurosurgery, Hospital Clínico Universidad de Chile; ¹⁶Department of Neurology, Huashan Hospital Fudan University, Shanghai, China; ¹⁷National Center for Neurological Disorders, Shanghai, China; ¹⁸First Department of Neurology, Medical School, Eginition Hospital and National and Kapodistrian University of Athens, Athens, Greece; ¹⁹Department of Neurology, University of Pécs, Pécs, Hungary; ²⁰Department of Clinical and Experimental Medicine, University of Messina, Messina, Italy; ²¹Department of Neurology, Medical University of Warsaw, European Reference Network ERN-NMD, Warsaw, Poland; ²²Department of Neurology, University Hospital La Fe, Valencia, Spain; ²³Centro de Investigación Biomédica en Red en Enfermedades Raras (CIBERER), Madrid, Spain; ²⁴Neurology Service, Hospital Universitario 12 de Octubre, Madrid, Spain; ²⁵Neurology Department, Hospital Universitario de Vinalopó, Elche, Spain; ²⁶Neuromuscular Disease Unit, Neurology Department, Hospital Universitario Nuestra Señora de Candelaria, Instituto de Investigación Sanitaria de Canarias (IISCI), Canarias, Spain; ²⁷Neurology Department, Bellvitge University Hospital, Bellvitge, Spain; ²⁸Department of Laboratory Medicine, Institute of Biomedicine, University of Gothenburg, Gothenburg, Sweden; ²⁹Department of Neurology, Leiden University Medical Centre, Leiden, the Netherlands; ³⁰Department of Neurology & Rehabilitation Medicine, University of Cincinnati, Cincinnati, OH; ³¹Department of Neurology, Johns Hopkins University School of Medicine, Baltimore, MD; ³²Center for Gene Therapy, The Abigail Wexner Research Institute at Nationwide Children's Hospital, Columbus, OH; ³³Neuromuscular Division, Neurology Department, University of Pennsylvania, Philadelphia, PA; ³⁴Department of Neurology, University of Minnesota, MN; ³⁵Department of Neurology, University Hospital Bergmannsheil, Heimer Institute for Muscle Research, Bochum, Germany; and ³⁶Neuromuscular Diseases Unit, Neurology Service, Hospital de la Santa Creu i Sant Pau, Barcelona, Spain.

Coinvestigators are listed online at [Neurology.org/NG](https://www.neurology.org/NG).

The Article Processing Charge was funded by the authors.

This is an open access article distributed under the terms of the Creative Commons Attribution-Non Commercial-No Derivatives License 4.0 (CCBY-NC-ND), where it is permissible to download and share the work provided it is properly cited. The work cannot be changed in any way or used commercially without permission from the journal.

Copyright © 2025 The Author(s). Published by Wolters Kluwer Health, Inc. on behalf of the American Academy of Neurology.

e200265(1)

Glossary

FTD = fronto-temporal dementia; **IBM** = inclusion body myositis; **MHC** = major histocompatibility complexes; **MSP** = multisystemic proteinopathy; **PDB** = paget disease of the bone.

Result

A total of 112 muscle biopsies were included. Most individuals were male (66.0%). The mean age at biopsy was 53.3 years (SD 10.0), with a mean disease duration of 6.5 years (SD 4.5). The most frequent VCP variant was c.464G>A (p.Arg155His) (18.8%). The top clinical phenotypes were isolated myopathy (37.5%), myopathy with Paget disease of bone (17.9%), and myopathy with motor neuron involvement (13.4%). The vastus lateralis was the most common biopsy site (34.8%), and 91% were open biopsies. Histopathologic findings included atrophic fibres (87.5%), rimmed vacuoles (72.3%), endomysial fibrosis (58.0%), and protein aggregates (51.8%), primarily p62 (60.3%) and VCP (36.2%). Degeneration niches with fibrofatty replacement and atrophic fibres were seen in 33.3% of biopsies without frequency differences by clinical phenotypes. There were no differences in biopsy findings among the 4 most common VCP gene variants, except for the absence of degeneration niches in muscle biopsies of 12 patients with c.277C>T (p.Arg93Cys). MRI data from 30 patients showed fat pockets corresponding to these niches and STIR hyperintensity correlated with inflammatory infiltrates in 42.9%. Concordance between clinical phenotype, biopsy, and neurophysiology was observed in only 49.4% of cases, indicating significant heterogeneity.

Discussion

VCP-MSP muscle biopsies consistently show myopathic or mixed patterns with rimmed vacuoles and p62/VCP-positive inclusions, regardless of clinical phenotype, age, or progression. Some lack vacuoles, challenging diagnosis. Discrepancies between clinical, neurophysiology, and biopsy findings should prompt consideration of VCP-MSP to improve detection and management.

Introduction

Valosin-containing protein multisystem proteinopathy, hereafter VCP-MSP, is an autosomal dominant genetic condition produced by pathogenic variants in the valosin-containing protein gene (VCP gene).¹ VCP is a member of the AAA-ATPase (ATPases associated with diverse cellular activities protein) family which is involved in the remodeling of molecules using the energy generated by hydrolyzing ATP.² VCP is ubiquitously expressed through body tissues representing up to 1% of the cellular proteins.³ VCP's structure consists of an N-terminal domain that interacts with adapters and cofactors, 2 central D1 and D2 ATPase domains, 2 linker domains (L1 and L2), and a carboxy-terminal domain that also links to some cofactors.^{2,4} A VCP monomer assembles into a hexamer with a central cylinder formed by the D1/D2 domains. While the D1 domain is responsible for hexamerization, the D2 domain performs the majority of ATPase activity.^{5,6} VCP has a key role in maintaining cell homeostasis participating in protein degradation, autophagy, cell cycle control, and regulation of apoptosis.^{2,7}

The first patients with VCP-MSP reported developed a combination of symptoms including involvement of the skeletal muscle, in the form of an inclusion body myopathy,⁸ Paget disease of the bone (PDB), and frontotemporal dementia (FTD).⁹ Since that original report, diverse clinical presentations have been reported. Currently, VCP-MSP is considered a multisystemic disorder affecting the muscle; bone; and central

and peripheral nervous systems including peripheral neuropathy, motor neuron disease, spastic paraparesis, parkinsonism, and dementia.¹⁰⁻²¹ It is recognized that there is interindividual and intrafamilial variability in the clinical presentation.²² Although VCP-MSP was considered to affect only adults, a new phenotype affecting children presenting with cognitive decline has been published, broadening the potential phenotypes even more.²³ As a result, patients with VCP-MSP can be attended by a variety of clinicians and a high level of diagnosis suspicion is required to prevent underdiagnosis and misdiagnosis. In this context, a recently published consensus guideline aiming to homogenize the diagnosis and care of patients with VCP-MSP highlights that ancillary test, such as muscle biopsy and muscle MRI, could aid in differentiating VCP-MSP from other neuromuscular conditions.^{24,25} Muscle biopsy reports from patients with VCP-MSP available in the literature describe characteristic, although not pathognomonic, histologic findings. However, because these findings are derived from single cases or relatively small cohorts,^{26,27} a large, comprehensive study systematically reappraising VCP myopathology has yet to be conducted.

In addition, potential correlations between histologic findings, disease progression, genetic variants, and clinical phenotypes have not been fully described yet. Here, we present the histologic findings from a large cohort of muscle biopsies from patients with genetically confirmed VCP-MSP, as part of the VCP International Multicenter Study, and explore their associations with clinical variables and genotype.²²

Table 1 Demographic Data

Demographic data	
Total	112
Male/female (103/112)	74 (66.1%)/29 (26.0%)
Age at first symptom	46.6 ± 10.1 (24.0–71.0)
Mean, SD, min, max [y] (97/112)	
Age at genetic diagnosis	56.6 ± 11.0 (33.7–76.0)
Mean, SD, min, max [y] (23/112)	
Age at muscle biopsy	53.3 ± 10.0 (32.0–82.0)
Mean, SD, min, max [y] (97/112)	
Time from first symptom to muscle biopsy	6.5 ± 4.5 (0.0–21.0)
Mean, SD, min, max [y] (99/112)	
Age at last assessment	56.5 ± 10.0 (36.0–82.0)
Mean, SD, min, max [y] (99/112)	
Death % (n)	13.4% (15)
Age at death	66.5 ± 8.8 (50.0–81.0)
Mean, SD, min, max [y] (15/15)	
Time from first symptom to death	17.5 ± 6.0 (9.0–27.0)
Mean, SD, min, max [y] (15/15)	
Variant in the <i>VCP</i> gene % (n)	
c.464G>A/p.Arg155His	18.8% (21)
c.463C>T/p.Arg155Cys	17.0% (19)
c.277C>T/p.Arg93Cys	10.7% (12)
c.476G>A/p.Arg159His	6.3% (7)
Others (frequency <5 patients)	42% (47)
Clinical phenotypes % (n)	
Myopathy isolated	37.5% (42)
Myopathy + PDB	17.9% (20)
Myopathy + LMN	9.8% (11)
Myopathy + FTD	7.1% (8)
Myopathy + neuropathy	4.5% (5)
UMN + LMN	3.6% (4)
Classic triad	2.7% (3)
Myopathy + UMN	2.7% (3)
Myopathy + extrapyramidal disorder	1.8% (2)
LMN isolated	1.8% (2)
UMN isolated	1.8% (2)
Neuropathy isolated	0.9% (1)
UMN + LMN + myopathy	0.9% (1)
Not available	7.1% (8)

Classic triad = inclusion body myopathy with Paget disease of the bone and frontotemporal dementia; LMN = lower motor neuron signs; PDB = Paget disease of the bone; UMN = upper motor neuron signs.

Methods

We analyzed muscle biopsies from participants included in the VCP Multicenter International Study, a retrospective, international study that collected clinical, genetic, and ancillary test data from adults (aged 18 years and older) with a pathogenic or likely pathogenic variant in the *VCP* gene.²² The study involved 52 centers across 24 countries. Genetic variant interpretation was standardized by a geneticist from the John Walton Muscular Dystrophy Research Centre using criteria from the American College of Medical and Genomic Genetics as a guide.²⁸

For patients who underwent a muscle biopsy as part of their diagnostic process, clinicians and pathologists were asked to complete a standardized form describing the histologic findings. This form was designed in accordance with the Common Data Elements for Muscle Biopsy Reporting recommendations to ensure consistency in histologic descriptions across different centers.²⁹ Staining analyses on the biopsies were conducted at the discretion of each center. Collaborators were also asked to provide representative muscle biopsy images with standard histologic staining. A myogenic pattern was defined by the presence of one or more of the following features: increased variability in muscle fiber size, fibers with internal nuclei, signs of muscle fiber regeneration, necrotic fibers, and increased fibrotic and/or fat tissue replacement. A neuropathic pattern was defined by the presence of atrophic fibers of both fiber types often with angulated and flattened atrophic fibers, fiber-type grouping, and/or target formations in muscle fibers.³⁰

Standard Protocol Approvals, Registrations, and Patient Consents

The VCP International Multicenter Study obtained Caldicott approval from The Newcastle upon Tyne Hospitals Register Audit (project number 10833, Caldicott Approval: 7918) and institutional review board approvals from the LMU Klinikum at Ludwig-Maximilians University, Munich (project 21-0071); Washington University School of Medicine Institutional Review Board, United States (no 201103416); and the Johns Hopkins Hospital Institutional Review Board, Baltimore, United States (no 00288171). These ethics committees cataloged this study as an audit because it collected retrospective deidentified patient data and no patient informed consent was required.

Statistical Analysis

Data were expressed as number and percentage for categorical variables and as mean ± SD and minimum and/or maximum for quantitative ones. Variations in the frequency of muscle biopsy findings by muscle biopsy site, time from disease onset to muscle biopsy (categorized as <5 years, 5–9 years, and >10 years), and the 4 most common genetic variants in the *VCP* gene were explored by χ^2 test with Bonferroni correction adjustments for multiple comparisons. Differences in the mean time to muscle biopsy from disease onset were explored

Table 2 Muscle Biopsy Data

Total	112		
Biopsy technique, % (n)			
Open biopsy	91.0% (102)		
Conchotome	5.3% (6)		
Autopsy	3.5% (4)		
Muscle biopsy site, % (n)			
Vastus lateralis	34.8% (39)		
Deltoid	27.7% (31)		
Biceps brachii	13.4% (15)		
Unknown	10.7% (12)		
Tibialis anterior	7.1% (8)		
Gastrocnemius	3.6% (4)		
Trapezius	0.9% (1)		
Hamstring	0.9% (1)		
Infraspinatus	0.9% (1)		
General biopsy pattern by muscle biopsy site, % (n)			
	Vastus lateralis (n = 39)	Deltoid (n = 31)	Biceps brachii (n = 15)
Myogenic pattern	51.3% (20)	67.7% (21)	60.0% (9)
Myogenic + neurogenic pattern	20.5% (8)	19.4% (60)	40.0% (6)
Neurogenic pattern	20.5% (8)	6.5% (2)	0% (0)
Dystrophic pattern	2.6% (1)	6.5% (2)	0% (0)
Inclusion body myositis like	5.1% (2)	0% (0)	0% (0)

among the 4 most frequent variants in the *VCP* gene and among different clinical phenotypes using analysis of variance. A level of significance of 0.05 was used for hypothesis testing. Statistical analysis was performed using the program IBM SPSS statistics, version 28.

Data Availability

Data are available from the corresponding author upon reasonable request.

Results

Study Cohort

The VCP International Multicentric Study database includes 271 patients with a genetic diagnosis of VCP-MSP.²² Of these, 32.1% (87/271) did not have a muscle biopsy, 26.5% (72/271) had a muscle biopsy but no data or images were available for analysis, and 41.3% (112/271) had both biopsy data and images available for analysis and were included in this study. Of these, 12 patients had a muscle biopsy because of undiagnosed asymptomatic hyperCKemia and 1 patient had 2 muscle biopsies performed at different ages. Demographic

characteristics of the 271 patients are provided in eTable 1. There were no differences in age at first symptom, age at genetic diagnosis, diagnosis delay, family history, or ambulatory status between patients with and without muscle biopsy (eTables 2–5). However, the proportion of muscle biopsies was higher in patients with a myopathic phenotype [70.7% (133/188)] and in those with a combined myopathic and motor neuron phenotype [100.0% (13/13)] than in patients with an isolated motor neuron phenotype [46.7% (21/45)].

This study focuses on the 112 patients for whom biopsy data and images were available. Table 1 summarizes their demographic, genetic, and clinical characteristics. Sixty-six percent were male, with a mean age at muscle biopsy of 53.3 ± 10.0 years. The most frequent variant in the *VCP* gene was c.464G>A (p.Arg155His), observed in 18.8% (21/112) of patients. A complete list of all *VCP* gene variants is provided in eTable 6. The 3 most common clinical phenotypes among patients in this study were isolated myopathy (37.5%, 42/112), myopathy associated with PDB (17.9%, 20/112), and myopathy associated with a motor neuron phenotype (13.4%, 15/112). A motor neuron phenotype was defined based on clinical signs and symptoms observed at the last patient

Figure 1 Frequency of Findings on Muscle Biopsies of Patients With VCP-MSP Disease

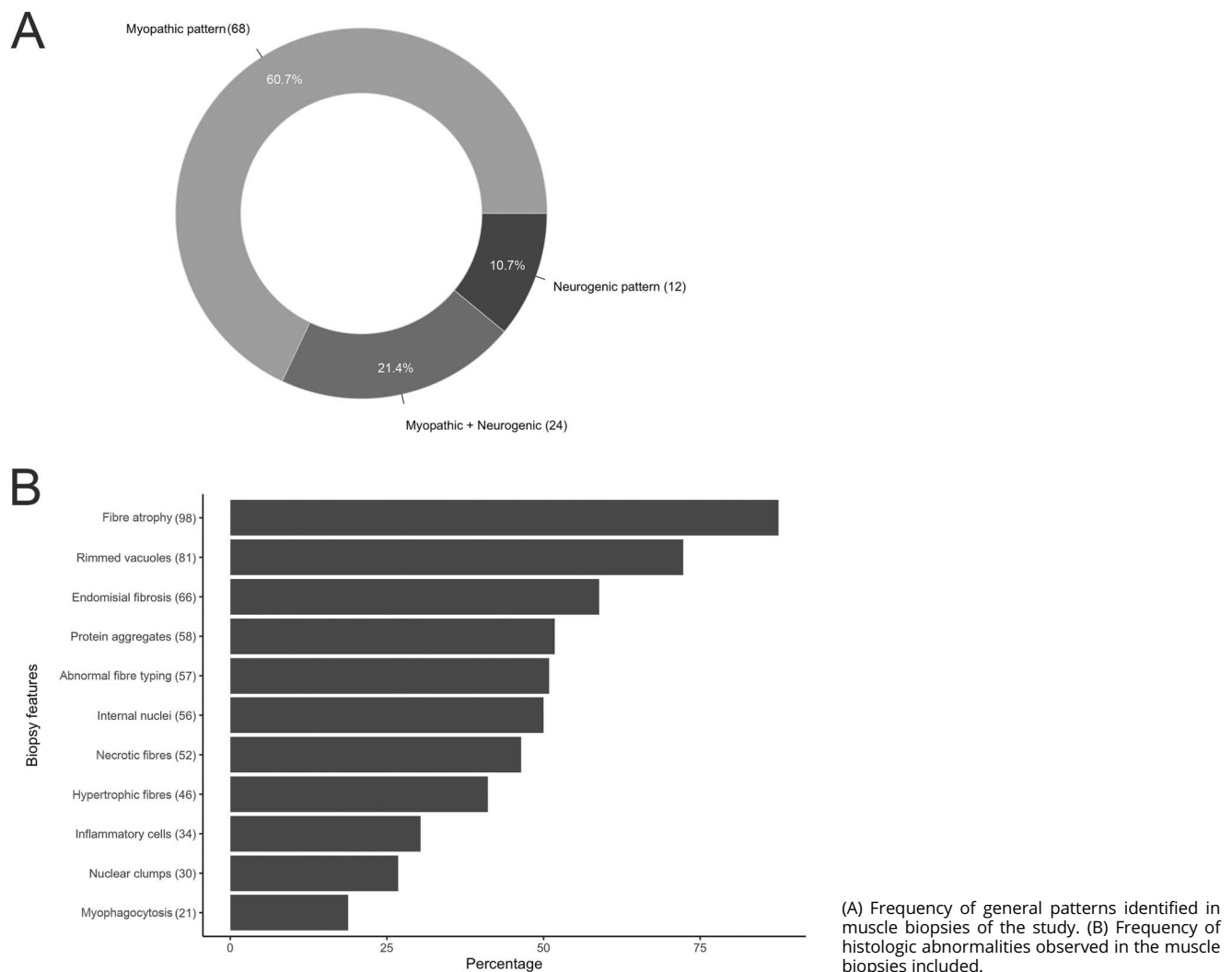

follow-up. Upper motor neuron signs included increased deep tendon reflexes (even in weak muscles or with spread), pathologic reflexes (Hoffman, Babinski, crossed adductor, and snout), and spasticity. Lower motor neuron signs included muscle weakness, muscle wasting, fasciculations, and/or EMG abnormalities, such as chronic neurogenic changes (large, prolonged, and polyphasic motor unit potentials), ongoing denervation (fibrillation or positive sharp waves), and fasciculation potentials.³¹

Muscle Biopsy Findings

Ninety-one percent of the biopsies were open biopsies (102/112), with the vastus lateralis being the most common biopsy site (34.8%, 39/112; Table 2). There were no differences in time from symptom onset to muscle biopsy among the 3 most frequently biopsied muscles (eTable 7).

The most frequent histopathologic pattern was a myogenic pattern, accounting for 60.7% (68/112) of the samples, regardless of the biopsy site (Figure 1 and Table 2). This was

followed by a mixed pattern, which combined myogenic and neurogenic features, observed in 21.4% (24/112) of patients.

The most frequent muscle biopsy findings included the presence of atrophic, either angulated or rounded, fibers in 87.5% (98/112). Atrophy of fiber types I and II was found in 73.5% (72/98) of patients, exclusively fiber type II atrophy in 17.3% (17/98) and exclusively fiber type I atrophy in 9.2% (9/98). Rimmed vacuoles were reported in 72.3% (81/112), endomysial fibrosis in 58.0% (65/112), and protein aggregates in 51.8% (58/112) (Figures 1 and 2).

Owing to the retrospective nature of the study, the antibodies used to identify the components of the protein aggregates observed in the sarcoplasm varied between laboratories. However, most centers reported the presence of inclusions that were immunostained for p62 (60.3%, 35/58) and VCP (36.2%, 21/58; Figure 2). Protein aggregates also included sarcomeric and intermediate-filament proteins such as myotilin (7.0%, 4/58), desmin (10.3%, 6/58), or $\alpha\beta$ -crystallin

Figure 2 Examples of Histologic Findings Observed in Muscle Biopsies of Patients With VCP-MSP Disease



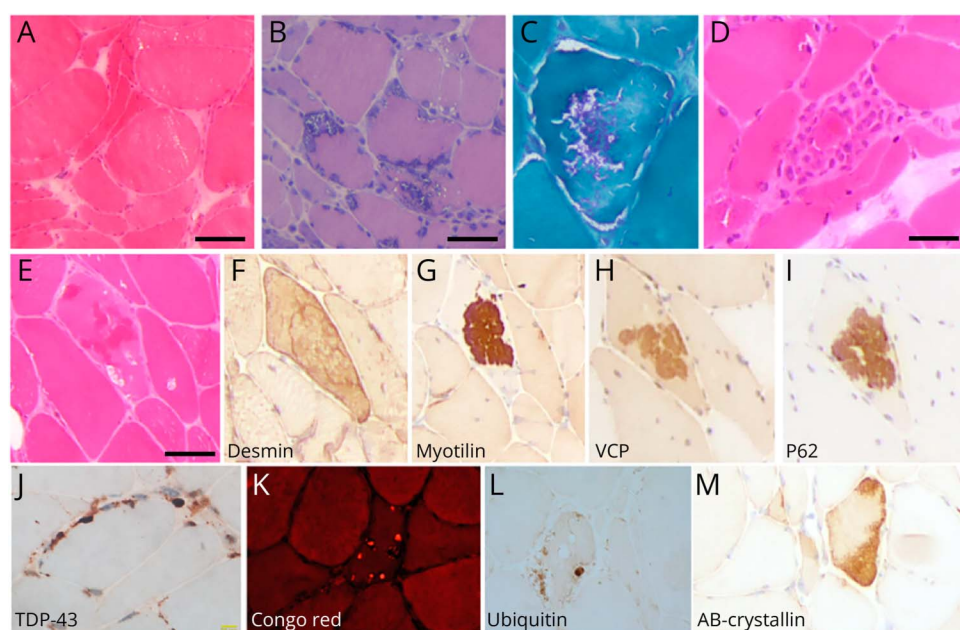

(A) Hematoxylin and eosin staining showing angulated atrophic fibers, rounded fibers, and prominent variability in fiber size. (B and C) Rimmed vacuoles identified on hematoxylin and eosin staining (B) and trichrome Gomori staining (C). (D) Hematoxylin and eosin staining showing a necrotic fiber undergoing phagocytosis. The necrotic fiber is in the center; it has lost its normal polygonal shape and appears eosinophilic (pink) because of protein denaturation. Individual nuclei are not identifiable because they may have disappeared or fragmented. Numerous macrophages, appearing as cells with foamy cytoplasm and dark nuclei, surround and invade the necrotic fiber. (E) Hematoxylin and eosin staining showing a muscle fiber with protein aggregates seen as eosinophilic inclusions in the sarcoplasm. These protein aggregates stained positive for the following proteins on immunohistochemistry: desmin (F), myotilin (G), VCP (H), and p62 (I). (J) TDP-43 aggregates in the sarcoplasm of a muscle fiber identified on immunohistochemistry. (K) Amyloid structures identified with Congo red staining. (L) Ubiquitin-positive inclusions and (M) AB-crystallin-positive protein aggregates identified on immunohistochemistry. Calibration bar: 20 × 50 µm for images A and B and 40 × 20 µm for the rest.

(8.6%, 5/58). TDP-43 staining and ubiquitin staining were identified in 2 and 1 biopsy, respectively,³² although these antibodies were not routinely used in all laboratories. Finally, congophilic inclusions, as revealed with Congo red staining, were identified in only 1 patient studied.

Inflammatory cells were detected in 30.3% (34/112) of the muscle samples. Most of the inflammatory cells observed were macrophages surrounding or phagocytizing necrotic fibers. Expression of major histocompatibility complex I, when detected, was restricted to few fibers. The biopsy findings did not differ by muscle biopsy site (χ^2 test with Bonferroni corrections for multiple comparisons, $p > 0.05$ in all patients [eFigure 1]).

Of interest, 31.3% of the biopsies (35/112), on low-magnification optic microscopy (wider field of view), showed demarcated focal areas or foci characterized by the presence of fibers with alterations in the muscle fiber structure (internal nuclei, p62 inclusions) and markedly atrophied fibers embedded in fibrotic and fatty tissue. The degree of atrophy of the fibers in these regions was variable, but we usually found several rounded fibers that were extremely atrophic (Figure 3). These fibers may contain vacuoles and protein aggregates as well. Inflammation was not frequently observed in these foci. These foci were located within areas of apparently normal muscle tissue or areas showing less prominent abnormalities. We described these foci as degeneration niches. These degeneration niches were identified in all muscles biopsied, including the

quadriceps in 23.1% (9/39), deltoid in 58.1% (18/31), brachial biceps in 13.1% (2/15), tibialis anterior (3/8), and gastrocnemius (1/3). We did not see significant differences in the frequency of degenerative niches among clinical phenotypes, suggesting that this finding is common across all clinical presentations (χ^2 test $p > 0.05$, data not shown).

Progression of Histologic Changes

There was variability in the severity of the histologic changes observed in the muscle biopsies that allowed us to infer what could potentially be the natural history of the muscle degeneration process in VCP-MSP (Figure 4). In the mildest cases, muscle biopsies displayed only scattered fibers closely located showing abnormalities, such as fiber atrophy, internal nuclei, or vacuolization often associated with p62/VCP-positive aggregates. A second group of biopsies was characterized by a larger number of abnormal fibers displayed in foci, which contained sometimes inflammatory cells, fibrosis, and adipose tissue. The size of these foci increased progressively affecting sometime an entire fascicle. At that stage, it was not unusual to find areas of the biopsy severely affected mixed with areas completely normal or showing minor changes. Severe atrophy of muscle fibers was a prominent feature in these areas. In the most advanced stages, we could observe large areas of the tissue that were disrupted, sometimes completely replaced by fibrotic and adipogenic tissue, but even at this stage, we could always find small regions of the biopsy showing normal muscle fibers or muscle fibers with minor abnormalities.

Figure 3 Examples of Degenerative Niches Identified in Muscle Biopsies of Patients With VCP-MSP Myopathy



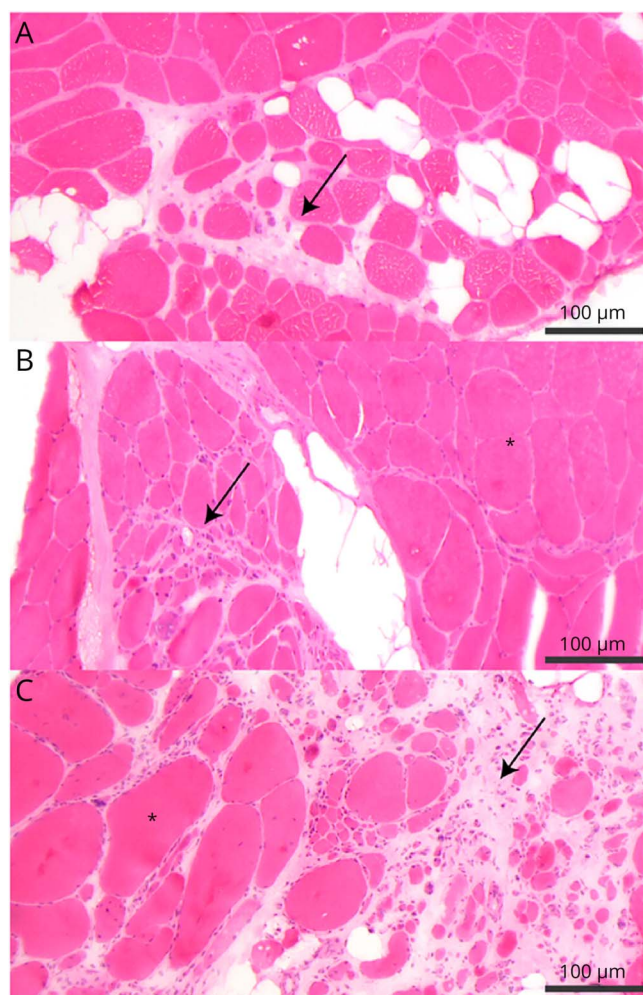

(A, B, and C) Three examples of degenerative niches (arrows) characterized by areas of the muscle containing atrophic fibers embedded in fibrotic and fat tissue closely located to areas of the muscle with clearly lower involvement (asterisks). Calibration bar: 10 × 100 µm.

Associations Between Biopsy Findings and Genotype, Phenotype, and Neurophysiology Studies

There were no differences in the mean time from symptom onset to muscle biopsy among the 4 most common VCP gene variants or clinical phenotypes (ANOVA, $p > 0.05$, eTable 7C). There were no differences in the frequency of biopsy findings among the 4 most common VCP gene variants, except for the absence of degeneration niches in the muscle biopsies of the 12 patients with the c.277C>T (p.Arg93Cys) variant (χ^2 test with Bonferroni corrections for multiple comparisons, $p = 0.01$; eFigure 1B).

In patients presenting with a clinical phenotype indicative of myopathy, the predominant pattern in the muscle biopsy was myogenic, accounting for 65.3% (49/75) of patients. Notably, 20.0% (15/75) exhibited a mixed pattern, including

neurogenic changes, despite not having any clinical sign of motor neuron involvement as depicted in Figure 5. Of interest, half of the patients displaying both a myopathic and motor neuron phenotype on clinical examination showed a myogenic pattern in their muscle biopsies with no clear neurogenic involvement. However, patients with the isolated motor neuron phenotype primarily exhibited a predominant neurogenic pattern in their biopsy. The only patient who was diagnosed with an axonal sensory motor polyneuropathy exhibited a muscle biopsy consistent with a neurogenic pattern. These results highlight the potential discrepancies in phenotype and histologic patterns in patients with VCP-MSP.

A neurophysiology study was available for 87 of the 112 patients who underwent a muscle biopsy. The study revealed concordance between the clinical phenotype and patterns identified in both the biopsy and needle EMG, classifying them as either myogenic or neurogenic, in 49.4% (43/87) of the patients. In the rest of the patients, discrepancies in ancillary tests were identified in relation to the clinical phenotype, as reported in Figure 5 and eTable 8, emphasizing the diversity in both clinical phenotypes and complementary study results in VCP-MSP.

Correlation Between Biopsy Findings and Muscle MRI Findings

A muscle MRI was available for 30 of the 112 patients included in the study. The muscle MRI was performed within a 1-year window relative to the muscle biopsy. In most patients (43.3%, 13/30), muscle biopsies were obtained from muscles with minimal fat replacement on MRI (Mercuri score 1 or 2) while in 20.0% (6/30), biopsies came from muscles with significant fat replacement (Mercuri score 3 or 4). In 36.6% (11/30), biopsies were obtained from upper limb muscles, while MRI focused on the lower limbs limiting the possibilities of association analysis. We have already described the presence of fat pockets on muscle MRI consisting of rounded areas of fat replacement located inside otherwise normal muscle,³³ which could resemble the degenerative foci observed in the muscle biopsies. Fat pockets were observed in 46.7% (14/30) patients with a MRI, of which 2 of them had degenerative foci identified in their biopsies. In addition, 21 of 30 muscle MRIs (70.0%) showed an increased signal on STIR sequencing compatible with the presence of muscle edema, which has been described in a variety of situations, including acute denervation or muscle inflammation. Of these 21 patients, 9 (42.8%) exhibited inflammatory infiltrates and 7 (33.3%) showed the presence of macrophages.

Discussion

This study summarizes key histologic findings from muscle biopsies of patients with VCP-MSP. Most samples showed muscle fiber atrophy, rimmed vacuoles with protein aggregates, degenerative foci, and increased fibrosis and fat tissue. Findings were consistent across biopsy sites and phenotypes.

Figure 4 Natural History of Pathologic Progression in Muscle Biopsies of Patients With VCP-MSP Myopathy



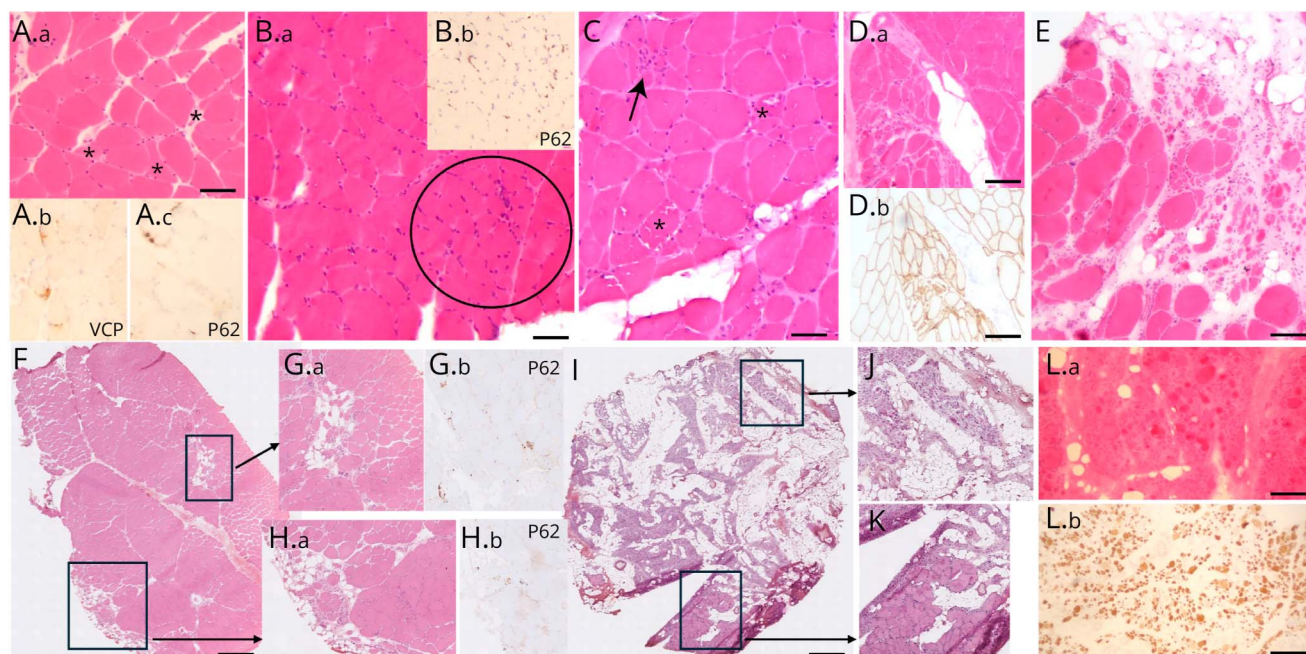

(A) Example of a very mild case where only few atrophic scattered fibers (asterisk) were identified. VCP (A') and p62 (A') inclusions were identified in isolated fibers. (B) Mild case showing a group of small atrophic fibers (circle) with p62 inclusions (B'). (C) More advanced case displaying several groups of atrophic fibers closely located (arrow) and vacuolated fibers (asterisk). (D) Degenerative foci containing atrophic fibers staining positive for caveolin (D') embedded in expanded fibrotic tissue surrounded by an area of normal muscle. (E) More advanced case with a large degenerative foci. (F) Hematoxylin and eosin staining at low resolution where 2 degenerative niches were identified (G and H) with several fibres containing p62-positive inclusions (G' and H') while the rest of muscle biopsy was almost unaffected. (I) Severe case where the muscle biopsy was almost completely replaced by fat and fibrotic tissue (J), except an area (square) showing milder anomalies (K). (L) End-stage case where muscle architecture was lost, and extremely atrophic fibers were observed staining positive for embryonic myosin heavy chain (L') embedded in expanded fibrotic tissue.

These observations should be discussed in light of VCP's known functions.

Skeletal muscle fibers are postmitotic syncytial cells with a low renewal rate, relying on satellite cell activation for regeneration.³⁴ Essential cellular processes such as autophagy, protein quality control, and stress response maintain homeostasis by removing damaged proteins and organelles.^{4,35,36} Dysfunction in these processes is particularly harmful to low-turnover cells such as muscle fibers, neurons, and osteoclasts, potentially leading to cell death. Multi-systemic proteinopathies (MSPs) arise from genetic variants affecting these pathways, contributing to conditions such as dementia, ALS, muscle disease, and PDB.³⁷ A hallmark of MSPs is the accumulation of protein aggregates, vacuoles, or stress granules, which drive disease progression.^{26,37}

VCP interacts with ubiquitinated substrates and components of the Ubiquitin Proteasome System, including E3/E4 ligases and deubiquitylating enzymes.³⁸ Under normal conditions, VCP's ATPase domains help unravel ubiquitinated proteins for degradation by the proteasome.^{39,40} It plays a crucial role in clearing ubiquitinated proteins from the membranes of the endoplasmic reticulum, mitochondria, and lysosomes.⁴¹ In addition, VCP aids in resolving stress granules containing RNA and proteins and contributes to chromatin repair.^{41,42}

Dysfunctional VCP hexamers fail to recruit and degrade ubiquitinated targets, leading to their accumulation in muscle fibers, inside rimmed vacuoles, or freely in the cytosol—often bound to VCP, as observed in muscle biopsies from this study.¹ VCP also regulates autophagy, including autophagosome formation, maturation, and lysosomal clearance.^{43–45} Variants in VCP can impair autophagy, causing the accumulation of p62, LC3 substrates, and dysfunctional lysosomes in muscle fibers, as demonstrated in this study.

Cellular stressors such as starvation, oxidative stress, viral infection, DNA damage, and heat shock trigger the formation of stress granules—cytoplasmic complexes containing RNA, RNA-binding proteins, ribosomal components, and transcription factors.⁴⁶ Stress granules inhibit protein translation and must dissolve after stress.⁴⁷ VCP facilitates their clearance,⁴⁸ but its dysfunction leads to persistent stress granules, potentially forming beta-amyloid-prion-like structures detectable by Congo red staining,⁴⁶ disrupting RNA biogenesis⁴⁹ and contributing to neurodegenerative and myopathic diseases. Stress granules have also been described in muscle biopsies of patients with other myopathies such as *TIA1* gene-related myopathies and in neurons of patients with neurodegenerative diseases such as FUS or TDP-43-linked ALS/FTD.⁵⁰ TDP-43 is also a common component of persistent stress granules. Here, TDP-43 has not been systematically stained, but we identified several

Figure 5 Correlations Between Muscle Findings, Phenotype, and EMG Changes



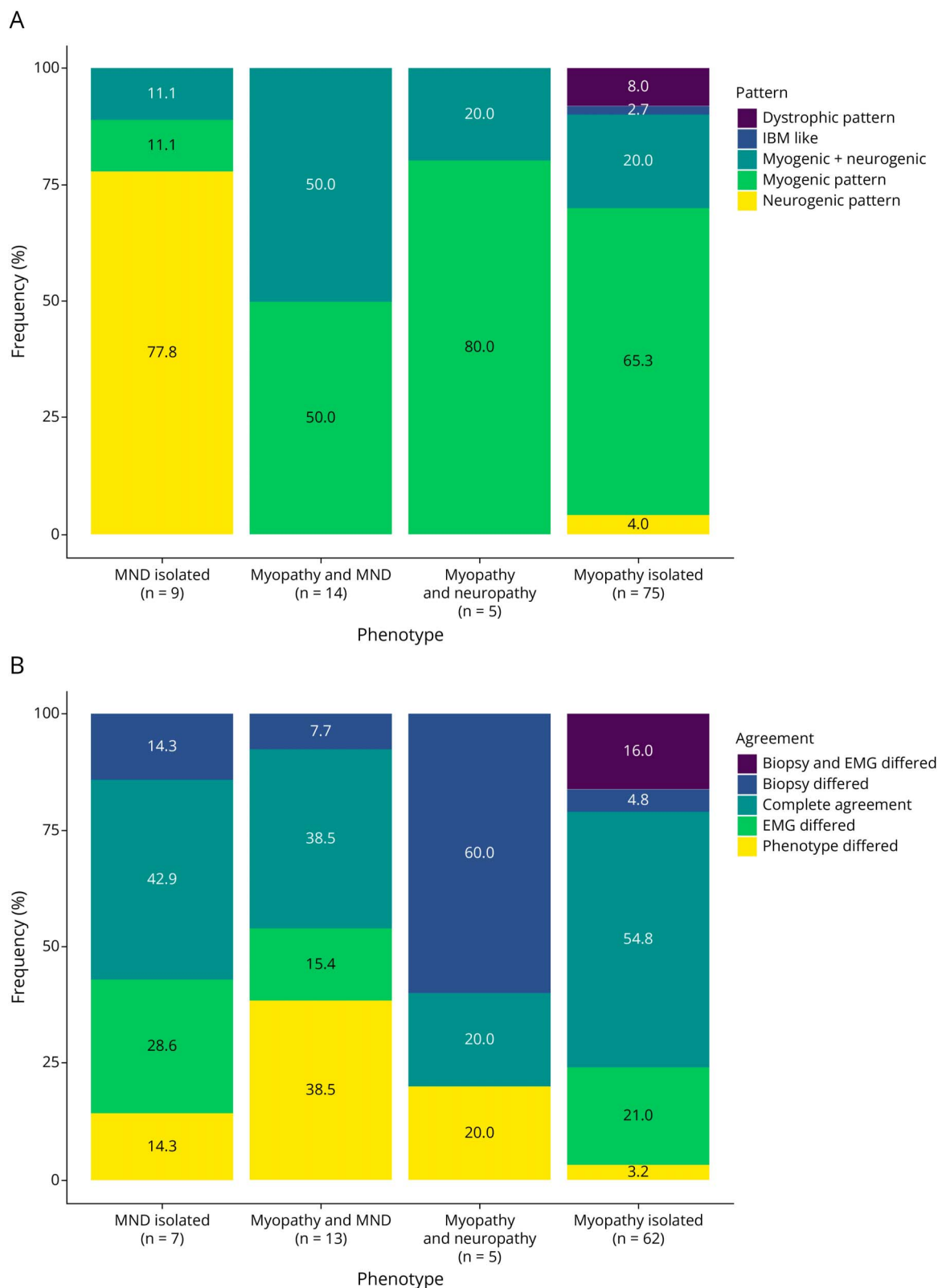

(A) Frequency of general muscle biopsy patterns in patients with VCP-MSP with 4 different phenotypes. (B) Level of agreement between the phenotypic description, EMG, and muscle biopsy results. MND = motor neuron disease; n = number of patients.

patients who had TDP-43 inclusions in the sarcoplasm underscoring these granules' role in disease pathophysiology.

An intriguing finding in our study is the presence of highly atrophic muscle fibers in some patients. The mechanism by which VCP dysfunction leads to muscle fiber atrophy remains unexplored. Atrophy may occur because of impaired autophagy, similar to lysosomal diseases such as Pompe disease, where unresolved autophagy triggers starvation and activates atrogenes such as *MURF1* and *ATROGIN1*.^{51,52} Alternatively, proteasome dysfunction or unresolved stress granules inhibiting protein translation could contribute. Another possible cause is motor neuron loss because atrophic, angulated fibers often appear in VCP-MSP biopsies, hinting at neuronal involvement.⁵³

Another notable finding is the active process of muscle degeneration occurring in foci that progressively expand. This process begins with isolated fibers exhibiting rimmed vacuoles and p62 inclusions, which then leads to the formation of atrophic fiber foci that are gradually lost and replaced by fibrotic and fatty tissue. Although the exact mechanism driving this degeneration and its expansion remains unclear, we hypothesize that intercellular communication among muscle fibers may play a role, potentially through direct contact or secreted factors, similar to mechanisms seen in prion diseases.^{54,55} Whether this is dependent on or triggered by the accumulation of stress granules and protein aggregates remains to be elucidated.

The findings in this report are not specific to VCP-MSP and can also occur in other diseases. Rimmed vacuoles are found in various myopathies, both acquired and inherited. Inclusion body myositis (IBM) is characterized by rimmed vacuoles, angulated fibers, ragged-red fibers, necrotic fibers, and inflammatory infiltrates of CD8 lymphocytes and macrophages.^{8,56} While some of these features overlap with VCP-MSP, generalized expression of major histocompatibility complexes (MHCs) 1 and 2 in muscle fibers, common in IBM, is absent in VCP-MSP, where MHC1 expression is limited to a few fibers.⁵⁷ Rimmed vacuoles and protein aggregates are common in MSP caused by mutations in *SQSTM1*, *HNRNPA2B1*, and *HNRNPA1*, as well as in myofibrillar myopathies and those linked to variants in the *TTN* gene.⁵⁸⁻⁶¹ In addition, neurogenic diseases can present groups of angulated or rounded atrophic fibers, sometimes affecting entire fascicles, as seen in spinal muscle atrophy and ALS.⁵³

One of the most intriguing aspects of the disease is the pathologic mechanism of VCP variants. Because VCP is a dominant disease, muscle fibers contain 1 healthy allele encoding a normal VCP monomer and 1 diseased allele encoding a dysfunctional VCP monomer. The expected consequence of having only 1 mutated allele is that the resulting hexamer will consist of a combination of functional and dysfunctional monomers. This could lead to conformational changes that compromise the binding of adapters and cofactors, impairing VCP's cellular localization and function.⁴ Dysfunctional VCP monomers can lead to a dominant negative effect, or they may lead to a toxic

gain of function of the protein.⁶² The functional consequences of the pathogenic variants in ATPase activity of VCP can be studied in vitro using a protein assay and have already been described elsewhere.⁶³ Most of the variants reported here lead to an increase in the ATPase activity in vitro, and only a minority do not affect ATPase activity or reduce it.^{22,64} However, our results show that the pathologic features observed in the skeletal muscles are the same regardless of the VCP variant, suggesting that ATPase activity does not influence the pathologic changes observed.

Being a retrospective study, there was variability in the types of staining performed on muscle biopsies across different countries and centers, which may have led to underreporting of certain findings such as the presence of TDP-43 or ubiquitin aggregates or congophilic inclusions. Another key limitation of this study was the inability to determine whether the presence of degenerative niches is exclusive to VCP-MSP because muscle biopsy samples from other genetic (e.g., GNE myopathy and other multisystem proteinopathies) and inflammatory (e.g., inclusion body myositis) conditions were not available for comparison. While literature searches and expert consultations suggest that these features have not been reported in other disorders, further validation is needed. Further international collaboration, which extends the study to additional MSPs, may provide the opportunity for direct histopathologic comparisons in the future. In addition, we have not directly studied muscle biopsies from our cohort to confirm prion-like degeneration. However, previous research has shown that VCP plays a crucial role in suppressing protein aggregation and seeding in neurons, with VCP inhibition or VCP variants increasing α -synuclein and TDP-43 aggregation in cells, neurons, and mouse models.⁵⁵ In addition, TDP-43 seeding has been shown to be specific to IBM in muscle biopsy lysates from patients with IBM, IMNM, and ALS.⁶⁵ It remains to be determined whether this seeding phenomenon occurs throughout all muscle fibers in patients with VCP-MSP or originates in focal areas, like the degenerative niches described in this study.

In summary, our study outlines the key features observed in patients with VCP-MSP disease. These findings enhance our understanding of the disease's pathophysiology and open new avenues for research into the muscle degeneration mechanisms caused by dysfunctional VCP. Furthermore, these insights can aid in diagnosing new patients, particularly those without a family history.

Acknowledgment

The authors extend their gratitude to all the families; clinicians from the VCP International Multicenter Study Group; and the nurses, geneticists, pathologists, and physiotherapists who actively collaborated in the data collection process. The authors are especially grateful to Dr. Gianmarco Severa, MD (APHP Hôpital Henri Mondor, France), for his contributions to the collection of muscle biopsy data. The NIHR Newcastle BRC is a partnership between Newcastle Hospitals NHS Foundation Trust, Newcastle University and Cumbria, Northumberland,

Tyne and Wear NHS Foundation Trust funded by the National Institute for Health and Care Research (NIHR). This work has been supported by the NIHR Newcastle Biomedical Research Centre, and the authors are grateful for that. The views expressed are those of the author(s) and not necessarily those of the NIHR or Department of Health and Social Care.

Author Contributions

M. Schiava: drafting/revision of the manuscript for content, including medical writing for content; major role in the acquisition of data; study concept or design; analysis or interpretation of data; Y. Parkhurst: drafting/revision of the manuscript for content, including medical writing for content; analysis or interpretation of data; M. Henderson: major role in the acquisition of data; analysis or interpretation of data; M.V. Valtcheva: drafting/revision of the manuscript for content, including medical writing for content; major role in the acquisition of data; I. Nishino: drafting/revision of the manuscript for content, including medical writing for content; major role in the acquisition of data; analysis or interpretation of data; M. Inoue: drafting/revision of the manuscript for content, including medical writing for content; major role in the acquisition of data; Y. Nishimori: drafting/revision of the manuscript for content, including medical writing for content; major role in the acquisition of data; Y. Saito: drafting/revision of the manuscript for content, including medical writing for content; major role in the acquisition of data; T. Stojkovic: drafting/revision of the manuscript for content, including medical writing for content; major role in the acquisition of data; study concept or design; analysis or interpretation of data; R.N. Villar-Quiles: drafting/revision of the manuscript for content, including medical writing for content; major role in the acquisition of data; N.B. Romero: drafting/revision of the manuscript for content, including medical writing for content; major role in the acquisition of data; T. Evangelista: drafting/revision of the manuscript for content, including medical writing for content; analysis or interpretation of data; E. Malfatti: drafting/revision of the manuscript for content, including medical writing for content; major role in the acquisition of data; S. Souvannanorath: drafting/revision of the manuscript for content, including medical writing for content; major role in the acquisition of data; analysis or interpretation of data; E. Pegoraro: drafting/revision of the manuscript for content, including medical writing for content; analysis or interpretation of data; P. Riguzzi: drafting/revision of the manuscript for content, including medical writing for content; analysis or interpretation of data; M. Monforte: drafting/revision of the manuscript for content, including medical writing for content; major role in the acquisition of data; S. Bortolani: drafting/revision of the manuscript for content, including medical writing for content; E. Torchia: drafting/revision of the manuscript for content, including medical writing for content; major role in the acquisition of data; M. Sabatelli: drafting/revision of the manuscript for content, including medical writing for content; major role in the acquisition of data; G. Tasca: drafting/revision of the manuscript for content, including medical

writing for content; V. Straub: drafting/revision of the manuscript for content, including medical writing for content; major role in the acquisition of data; C. Marini-Bettolo: drafting/revision of the manuscript for content, including medical writing for content; M. Guglieri: drafting/revision of the manuscript for content, including medical writing for content; H. Cetin: drafting/revision of the manuscript for content, including medical writing for content; major role in the acquisition of data; analysis or interpretation of data; E. Gelpi: major role in the acquisition of data; analysis or interpretation of data; S. Klotz: drafting/revision of the manuscript for content, including medical writing for content; study concept or design; analysis or interpretation of data; J.L. De Bleecker: drafting/revision of the manuscript for content, including medical writing for content; major role in the acquisition of data; A. Alonso-Jimenez: major role in the acquisition of data; analysis or interpretation of data; J. Baets: drafting/revision of the manuscript for content, including medical writing for content; major role in the acquisition of data; W. De Ridder: drafting/revision of the manuscript for content, including medical writing for content; major role in the acquisition of data; P. De Jonghe: drafting/revision of the manuscript for content, including medical writing for content; major role in the acquisition of data; K.G. Claeys: drafting/revision of the manuscript for content, including medical writing for content; major role in the acquisition of data; D.R. Thal: drafting/revision of the manuscript for content, including medical writing for content; major role in the acquisition of data; J.A. Bevilacqua: drafting/revision of the manuscript for content, including medical writing for content; major role in the acquisition of data; analysis or interpretation of data; S. Luo: drafting/revision of the manuscript for content, including medical writing for content; major role in the acquisition of data; W. Zhu: drafting/revision of the manuscript for content, including medical writing for content; major role in the acquisition of data; J. Lin: drafting/revision of the manuscript for content, including medical writing for content; major role in the acquisition of data; G. Papadimas: drafting/revision of the manuscript for content, including medical writing for content; major role in the acquisition of data; C. Papadopoulos: drafting/revision of the manuscript for content, including medical writing for content; major role in the acquisition of data; E. Zamba-Papanicolaou: drafting/revision of the manuscript for content, including medical writing for content; major role in the acquisition of data; S. Xirou: drafting/revision of the manuscript for content, including medical writing for content; major role in the acquisition of data; E. Pal: drafting/revision of the manuscript for content, including medical writing for content; analysis or interpretation of data; C. Rodolico: drafting/revision of the manuscript for content, including medical writing for content; major role in the acquisition of data; A. Kostera-Pruszyk: drafting/revision of the manuscript for content, including medical writing for content; major role in the acquisition of data; B. Kierdaszuk: drafting/revision of the manuscript for content, including medical writing for content; major role in the acquisition of data; A. Kaminska: drafting/revision of the

manuscript for content, including medical writing for content; major role in the acquisition of data; N. Muelas: drafting/revision of the manuscript for content, including medical writing for content; major role in the acquisition of data; J.J. Vilchez: drafting/revision of the manuscript for content, including medical writing for content; major role in the acquisition of data; C. Domínguez-González: drafting/revision of the manuscript for content, including medical writing for content; major role in the acquisition of data; analysis or interpretation of data; A. Hernandez-Lain: drafting/revision of the manuscript for content, including medical writing for content; major role in the acquisition of data; J. Alonso-Perez: drafting/revision of the manuscript for content, including medical writing for content; major role in the acquisition of data; analysis or interpretation of data; V. Nedkova-Hristova: drafting/revision of the manuscript for content, including medical writing for content; major role in the acquisition of data; C. Aledo: drafting/revision of the manuscript for content, including medical writing for content; major role in the acquisition of data; A. Oldfors: drafting/revision of the manuscript for content, including medical writing for content; major role in the acquisition of data; U.A. Badrising: drafting/revision of the manuscript for content, including medical writing for content; major role in the acquisition of data; H. Kushlaf: drafting/revision of the manuscript for content, including medical writing for content; major role in the acquisition of data; T.E. Lloyd: drafting/revision of the manuscript for content, including medical writing for content; major role in the acquisition of data; C. Ikenaga: drafting/revision of the manuscript for content, including medical writing for content; major role in the acquisition of data; L.N. Alfano: drafting/revision of the manuscript for content, including medical writing for content; major role in the acquisition of data; analysis or interpretation of data; C.C. Quinn: drafting/revision of the manuscript for content, including medical writing for content; major role in the acquisition of data; D. Walk: drafting/revision of the manuscript for content, including medical writing for content; major role in the acquisition of data; C. Weihl: drafting/revision of the manuscript for content, including medical writing for content; major role in the acquisition of data; study concept or design; analysis or interpretation of data; M. Olivé: drafting/revision of the manuscript for content, including medical writing for content; major role in the acquisition of data; study concept or design; analysis or interpretation of data; J. Diaz-Manera: drafting/revision of the manuscript for content, including medical writing for content; major role in the acquisition of data; study concept or design; analysis or interpretation of data.

Study Funding

The authors report no targeted funding.

Disclosure

The authors report no relevant disclosures. Go to Neurology.org/NG for full disclosures.

Publication History

Received by *Neurology® Genetics* November 26, 2024. Accepted in final form May 20, 2025. Submitted and externally peer-reviewed. The handling editor was Associate Editor Antonella Spinazzola, MD.

Appendix Coinvestigators

Coinvestigators are listed at Neurology.org/NG.

References

- Meyer H, Weihl CC. The VCP/p97 system at a glance: connecting cellular function to disease pathogenesis. *J Cell Sci.* 2014;127(Pt 18):3877-3883. doi:10.1242/jcs.093831
- Meyer H, Bug M, Bremer S. Emerging functions of the VCP/p97 AAA-ATPase in the ubiquitin system. *Nat Cell Biol.* 2012;14(2):117-123. doi:10.1038/ncb2407
- Dalal S, Hanson PI. Membrane traffic: what drives the AAA motor? *Cell.* 2001;104(1):5-8. doi:10.1016/S0092-8674(01)00186-6
- Pontifex CS, Zaman M, Fanganiello RD, Shutt TE, Pfeffer G. Valosin-containing protein (VCP): a review of its diverse molecular functions and clinical phenotypes. *Int J Mol Sci.* 2024;25(11):5633. doi:10.3390/ijms25115633
- Pye VE, Dreveny I, Briggs LC, et al. Going through the motions: the ATPase cycle of p97. *J Struct Biol.* 2006;156(1):12-28. doi:10.1016/j.jmb.2006.03.003
- DeLaBarre B, Brunger AT. Nucleotide dependent motion and mechanism of action of p97/VCP. *J Mol Biol.* 2005;347(2):437-452. doi:10.1016/j.jmb.2005.01.060
- Yeo BK, Yu SW. Valosin-containing protein (VCP): structure, functions, and implications in neurodegenerative diseases. *Anim Cells Syst.* 2016;20(6):303-309. doi:10.1080/19768354.2016.1259181
- Lilleker JB, Naddaf E, Saris CGJ, et al. 272nd ENMC international workshop: 10 years of progress - revision of the ENMC 2013 diagnostic criteria for inclusion body myositis and clinical trial readiness. 16-18 June 2023, Hoofddorp, The Netherlands. *Neuromuscul Disord.* 2024;37:36-51. doi:10.1016/j.nmd.2024.03.001
- Watts GDJ, Wymmer J, Kovach MJ, et al. Inclusion body myopathy associated with Paget disease of bone and frontotemporal dementia is caused by mutant valosin-containing protein. *Nat Genet.* 2004;36(4):377-381. doi:10.1038/ng1332
- Sacconi S, Camaño P, de Greef JC, et al. Patients with a phenotype consistent with facioscapulohumeral muscular dystrophy display genetic and epigenetic heterogeneity. *J Med Genet.* 2012;49(1):41-46. doi:10.1136/jmedgenet-2011-100101
- Palmio J, Sandell S, Suominen T, et al. Distinct distal myopathy phenotype caused by VCP gene mutation in a Finnish family. *Neuromuscul Disord.* 2011;21(8):551-555. doi:10.1016/j.nmd.2011.05.008
- González-Pérez P, Cirulli ET, Drory VE, et al. Novel mutation in VCP gene causes atypical amyotrophic lateral sclerosis. *Neurology.* 2012;79(22):2201-2208. doi:10.1212/WNL.0b013e318275963b
- Spina S, Van Laar AD, Murrell JR, et al. Phenotypic variability in three families with valosin-containing protein mutation. *Eur J Neurol.* 2013;20(2):251-258. doi:10.1111/j.1468-1331.2012.03831.x
- De Bot ST, Schelhaas HJ, Kamsteeg EJ, Van De Warrenburg BPC. Hereditary spastic paraplegia caused by a mutation in the VCP gene. *Brain.* 2012;135(Pt 12):e223-e224. doi:10.1093/brain/aww201
- Gonzalez MA, Feely SM, Spezziani F, et al. A novel mutation in VCP causes Charcot-Marie-Tooth Type 2 disease. *Brain.* 2014;137(Pt 11):2897-2902. doi:10.1093/brain/awu224
- Gite J, Milko E, Brady L, Baker SK. Phenotypic convergence in Charcot-Marie-Tooth 2Y with novel VCP mutation. *Neuromuscul Disord.* 2020;30(3):232-235. doi:10.1016/j.nmd.2020.02.002
- Mariani LL, Tesson C, Charles P, et al. Expanding the spectrum of genes involved in Huntington disease using a combined clinical and genetic approach. *JAMA Neurol.* 2016;73(9):1105-1114. doi:10.1001/jamaneurol.2016.2215
- Schröder R, Watts GDJ, Mehta SG, et al. Mutant valosin-containing protein causes a novel type of frontotemporal dementia. *Ann Neurol.* 2005;57(3):457-461. doi:10.1002/ana.20407
- Weihl CC, Pestronk A, Kimonis VE. Valosin-containing protein disease: inclusion body myopathy with Paget's disease of the bone and fronto-temporal dementia. *Neuromuscul Disord.* 2009;19(5):308-315. doi:10.1016/j.nmd.2009.01.009
- Wang SC, Smith CD, Lombardo DM, Kimonis V. Characteristics of VCP mutation-associated cardiomyopathy. *Neuromuscul Disord.* 2021;31(8):701-705. doi:10.1016/j.nmd.2021.06.005
- Kazamel M, Sorenson EJ, McEvoy KM, et al. Clinical spectrum of valosin containing protein (VCP)-opathy. *Muscle Nerve.* 2016;54(1):94-99. doi:10.1002/mus.24980
- Schiava M, Ikenaga C, Villar-Quiles RN, et al. Genotype—phenotype correlations in valosin containing protein disease: a retrospective multicentre study. *J Neurol Neurosurg Psychiatry.* 2022;1-13. doi:10.1136/jnnp-2022-328921
- Mah-Som AY, Daw J, Huynh D, et al. A novel autosomal dominant childhood-onset disorder associated with pathogenic variants in VCP. *Am J Hum Genet.* 2023;110(11):1959-1975. doi:10.1016/j.ajhg.2023.10.007
- Roy B, Peck A, Evangelista T, et al. Provisional practice recommendation for the management of myopathy in VCP-associated multisystem proteinopathy. *Ann Clin Transl Neurol.* 2023;10(5):686-695. doi:10.1002/acn3.51760

25. Korb MK, Kimonis VE, Mozaffar T. Multisystem proteinopathy: where myopathy and motor neuron disease converge. *Muscle Nerve*. 2021;63(4):442-454. doi:10.1002/mus.27097
26. Chompoopong P, Oskarsson B, Madigan NN, et al. Multisystem proteinopathies (MSPs) and MSP-like disorders: clinical-pathological-molecular spectrum. *Ann Clin Transl Neurol*. 2023;10(4):632-643. doi:10.1002/actn.3.51751
27. Hübbers CU, Clemen CS, Kesper K, et al. Pathological consequences of VCP mutations on human striated muscle. *Brain*. 2007;130(Pt 2):381-393. doi:10.1093/brain/awl238
28. Richards S, Aziz N, Bale S, et al. Standards and guidelines for the interpretation of sequence variants: a joint consensus recommendation of the American College of Medical Genetics and Genomics and the Association for Molecular Pathology. *Genet Med*. 2015;17(5):405-424. doi:10.1038/gim.2015.30
29. Dastgir J, Rutkowski A, Alvarez R, et al. Common data elements for muscle biopsy reporting. *Arch Pathol Lab Med*. 2016;140(1):51-65. doi:10.5858/arpa.2014-0453-OA
30. Gaspar BL, Vasishta RK, Radotra BD. *Myopathology: A Practical Clinico-pathological Approach to Skeletal Muscle Biopsies*. Springer; 2019.
31. Shefner JM, Al-Chalabi A, Baker MR, et al. A proposal for new diagnostic criteria for ALS. *Clin Neurophysiol*. 2020;131(8):1975-1978. doi:10.1016/j.clinph.2020.04.005
32. TDP-43 (C-terminal) antibody (rabbit polyclonal). Catalog No. 12892-1-AP. Proteintech Group, Rosemont, IL. Accessed July 7, 2025. <https://www.ptglab.com>
33. Esteller D, Schiava M, Verdú-Díaz J, et al. Analysis of muscle magnetic resonance imaging of a large cohort of patient with VCP-mediated disease reveals characteristic features useful for diagnosis. *J Neurol*. 2023;270(12):5849-5865. doi:10.1007/s00415-023-11862-4
34. Tedesco FS, Dellavalle A, Diaz-Manera J, Messina G, Cossu G. Repairing skeletal muscle: regenerative potential of skeletal muscle stem cells. *J Clin Invest*. 2010;120(1):11-19. doi:10.1172/JCI40373
35. Chapman E, Fry AN, Kang M. The complexities of p97 function in health and disease. *Mol Biosyst*. 2011;7(3):700-710. doi:10.1039/c0mb00176g
36. Ahlstedt BA, Ganji R, Raman M. The functional importance of VCP to maintaining cellular protein homeostasis. *Biochem Soc Trans*. 2022;50(5):1457-1469. doi:10.1042/BST20220648
37. Korb MK, Kimonis VE, Mozaffar T. Multisystem proteinopathy: where myopathy and motor neuron disease converge. *Muscle Nerve*. 2021;63(4):442-454. doi:10.1002/mus.27097
38. Dreveny I, Pye VE, Beuron F, et al. p97 and close encounters of every kind: a brief review. *Biochem Soc Trans*. 2004;32(Pt 5):715-720. doi:10.1042/BST0320715
39. Tsuchiya H, Endo A, Saeki Y. Multi-step ubiquitin decoding mechanism for proteasomal degradation. *Pharmaceuticals*. 2020;13(6):128. doi:10.3390/ph13060128
40. Cooney I, Han H, Stewart MG, et al. Authentic substrate. *Science*. 2019;48(August):502-505.
41. Stach L, Freemont PS. The AAA+ ATPase p97, a cellular multitool. *Biochem J*. 2017;474(17):2953-2976. doi:10.1042/BJC20160783
42. Meyer H, van den Boom J. Targeting of client proteins to the VCP/p97/Cdc48 unfolding machine. *Front Mol Biosci*. 2023;10:1142989. doi:10.3389/fmolb.2023.1142989
43. Ju JS, Fuentealba RA, Miller SE, et al. Valosin-containing protein (VCP) is required for autophagy and is disrupted in VCP disease. *J Cell Biol*. 2009;187(6):875-888. doi:10.1083/jcb.200908115
44. Papadopoulos C, Kirchner P, Bug M, et al. VCP/p97 cooperates with YOD 1, UBXD 1 and PLAA to drive clearance of ruptured lysosomes by autophagy. *EMBO J*. 2017;36(2):135-150. doi:10.15252/embj.201695148
45. Ferrari V, Cristofani R, Tedesco B, et al. Valosin containing protein (VCP): a multistep regulator of autophagy. *Int J Mol Sci*. 2022;23(4):1939. doi:10.3390/ijms23041939
46. Protter DSW, Parker R. Principles and properties of stress granules. *Trends Cell Biol*. 2016;26(9):668-679. doi:10.1016/j.tcb.2016.05.004
47. Wolozin B, Ivanov P. Stress granules and neurodegeneration. *Nat Rev Neurosci*. 2019;20(11):649-666. doi:10.1038/s41583-019-0222-5
48. Seguin SJ, Morelli FF, Vinet J, et al. Inhibition of autophagy, lysosome and VCP function impairs stress granule assembly. *Cell Death Differ*. 2014;21(12):1838-1851. doi:10.1038/cdd.2014.103
49. Ling SC, Polymeridou M, Cleveland DW. Converging mechanisms in ALS and FTD: disrupted RNA and protein homeostasis. *Neuron*. 2013;79(3):416-438. doi:10.1016/j.neuron.2013.07.033
50. Klar J, Sobol M, Melberg A, et al. Weller distal myopathy caused by an ancient founder mutation in TIA1 associated with perturbed splicing. *Hum Mutat*. 2013;34(4):572-577. doi:10.1002/humu.22282
51. Monceau A, Gokul Nath R, Suárez-Calvet X, et al. Decoding the muscle transcriptome of patients with late onset Pompe disease reveals markers of disease progression. *Brain*. 2024;147(12):4213-4226. doi:10.1093/brain/awae249
52. Nascimben AC, Fanin M, Masiero E, Angelini C, Sandri M. Impaired autophagy contributes to muscle atrophy in glycogen storage disease type II patients. *Autophagy*. 2012;8(11):1697-1700. doi:10.4161/auto.21691
53. Sorarù G, D'Ascenzo C, Nicolao P, et al. Muscle histopathology in upper motor neuron-dominant amyotrophic lateral sclerosis. *Amyotroph Lateral Scler*. 2008;9(5):287-293. doi:10.1080/17482960802206801
54. Busquets MA, Espargaró A, Estelrich J, Sabate R. Could α -synuclein amyloid-like aggregates trigger a prionic neuronal invasion? *Biomed Res Int*. 2015;2015:172018. doi:10.1155/2015/172018
55. Zhu J, Pittman S, Dhavale D, et al. VCP suppresses proteopathic seeding in neurons. *Mol Neurodegener*. 2022;17(1):30. doi:10.1186/s13024-022-00532-0
56. Benveniste O, Stenzel W, Hilton-Jones D, Sandri M, Boyer O, van Engelen BGM. Amyloid deposits and inflammatory infiltrates in sporadic inclusion body myositis: the inflammatory egg comes before the degenerative chicken. *Acta Neuropathol*. 2015;129(5):611-624. doi:10.1007/s00401-015-1384-5
57. Nishimura A, Nelke C, Huber M, et al. Differentiating idiopathic inflammatory myopathies by automated morphometric analysis of MHC-1, MHC-2 and ICAM-1 in muscle tissue. *Neuropathol Appl Neurobiol*. 2024;50(4):e12998. doi:10.1111/nan.12998
58. Izumi R, Warita H, Niihori T, et al. Isolated inclusion body myopathy caused by a multisystem proteinopathy-linked hnRNPA1 mutation. *Neurol Genet*. 2015;1(3):e23. doi:10.1212/NXG.0000000000000023
59. Kim HJ, Mohassel P, Donkervoort S, et al. Heterozygous frameshift variants in HNRNPA2B1 cause early-onset oculopharyngeal muscular dystrophy. *Nat Commun*. 2022;13(1):2306. doi:10.1038/s41467-022-30015-1
60. Bucelli RC, Arhaouy K, Pestronk A, et al. SQSTM1 splice site mutation in distal myopathy with rimmed vacuoles. *Neurology*. 2015;85(8):665-674. doi:10.1212/WNL.0000000000001864
61. Ávila-Polo R, Malfatti E, Lornage X, et al. Loss of sarcomeric scaffolding as a common baseline histopathologic lesion in titin-related myopathies. *J Neuropathol Exp Neurol*. 2018;77(12):1101-1114. doi:10.1093/jnen/nly095
62. Schiava M, Ikenaga C, Topf A, et al. Clinical classification of variants in the valosin-containing protein gene associated with multisystem proteinopathy. *Neurol Genet*. 2023;9(5):e200093. doi:10.1212/NXG.0000000000000093
63. Chou TF, Bulfer SL, Weihl CC, et al. Specific inhibition of p97/VCP ATPase and kinetic analysis demonstrate interaction between D1 and D2 ATPase domains. *J Mol Biol*. 2014;426(15):2886-2899. doi:10.1016/j.jmb.2014.05.022
64. Robinson SE, Findlay AR, Li S, et al. Elevated VCP ATPase activity correlates with disease onset in multisystem proteinopathy-1. *Neurol Genet*. 2024;10(5):e200191. doi:10.1212/NXG.0000000000000191
65. Lynch EM, Pittman S, Daw J, et al. Seeding competent TDP-43 persists in human patient and mouse muscle. *Sci Transl Med*. 2024;16(775):eadp5730. doi:10.1126/scitranslmed.adp5730